

AD-A033 285

ARMY AEROMEDICAL RESEARCH LAB FORT RUCKER ALA
HUMAN INFECTION WITH DIROFILARIASIS. SELECTED JOURNAL ARTICLES.(U)
NOV 75 S H BULLOCK

F/G 6/5

UNCLASSIFIED

USAARL-SPECIAL BIB-SER-4

NL

| of |

AD
A033285



END

DATE
FILMED
2-77



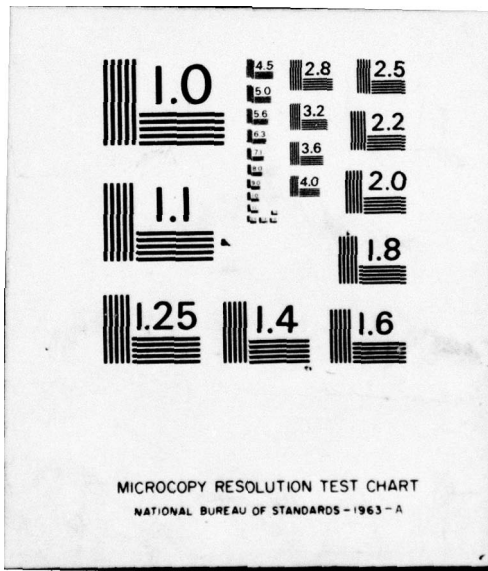

MICROCOPY RESOLUTION TEST CHART
NATIONAL BUREAU OF STANDARDS - 1963 - A

ADA033285

Pin

LIBRARY



US ARMY ✓ AEROMEDICAL RESEARCH LABORATORY

DDC
RECEIVED
DEC 8 1975
RECEIVED

SPECIAL BIBLIOGRAPHY ∞
NO. 4 ✓ NOVEMBER 1975

DISTRIBUTION STATEMENT A
Approved for public release;
Distribution Unlimited

6 HUMAN INFECTION WITH DIROFILARIASIS,
SELECTED JOURNAL ARTICLES,

10 Compiled by Sybil H. Bullock

11 Nov 75

12 4p.

14 USAARL-Special Bib-Ser-4

U. S. Army Aeromedical Research Laboratory Library
Fort Rucker, Alabama

ADDITIONAL	
NTIS	<input checked="" type="checkbox"/>
DDC	<input type="checkbox"/>
GAANDH	<input type="checkbox"/>
JUS	<input type="checkbox"/>
BY	<i>Form 50</i>
DISTRIBUTION/AVAILABILITY CODE	
Dist.	AVAIL. CODE/STANDARD
A	I

404 578

ml

HUMAN INFECTION WITH DIROFILARIASIS
SELECTED JOURNAL ARTICLES
(English Language)

- Dirofilaria (Noctiella) infestation in a human in Ontario.
Anderson, R. C., et. al. Canad Med Ass J 98:788, 20 Apr 68.
- Coin lesions of the lung due to Dirofilaria immitis. Report of a case.
Tannehill, A. W., et. al. Dis Chest 53:369-71, Mar 68.
- Human dirofilariasis. Moseley, V. J S Carolina Med Ass 64:264-5, Jul 68.
- Solitary pulmonary lesion due to dirofilaria. Spear, H. C. et al.
New Eng J Med 278:832-3, 11 Apr 68.
- Orbital infection with Dirofilaria. Brumback, G. F, et. al.
Southern Med J 61:188, 192, Feb 68.
- Dirofilaria tenuis containing microfilariae in man. Pacheco, G, et. al.
Amer J Trop Med 17:180-2, Mar 68.
- Zoonotic filarial infection in a four-year-old child in Eastern
Canada, Khan, Z.A. et. al. Amer J Trop Med 17:730-2, Sep 68.
- Pulmonary dirofilariasis manifested as a coin lesion. Report of a case
and review of the literature. Navarrete-Reyna, A, et. al. Arch Path
(Chicago) 85:266-71, Mar 68.
- Dirofilaria causing infarct in human lung. Yoshimura, H. et al. Amer.
J Trop Med 19:63-7, Jan 70.
- Dirofilariasis--an emerging zoonosis? Scholothauer, J. C. et. al.
Arch Environ Health (Chicago) 19:897-900, Dec 69.
- Report of a case in Texas. Subcutaneous nodules caused by Dirofilaria
tenuis. Werth, J. A., et. al. Tex Med 67:86-8, Apr 1971.
- Pulmonary dirofilariasis. Navarrete, A.R. Chest 61:51-5, Jan 72.
- Pulmonary dirofilariasis--a case in Western Australia. Brine, J. A.
et. al. Med J Aust 2:1238-41, 11 Dec 1971.
- Human pulmonary dirofilariasis. Watson, A.D. et al. Med J Aust 1:141,
15 Jan 72.

- Human pulmonary dirofilariasis. Neafle, R. C. et al. Arch Pathol 92:342-9, Nov 1971.
- Human infections with *Dirofilaria*, a filarial parasite of animals in Ceylon, with a brief review of recent cases. Dissanaïke, A.S. Ceylon Med J 17:91-9, Jun 71.
- Human pulmonary dirofilariasis in Queensland. Moorhouse, D.E. et al. Med J Aust 2:1230-3, 11 Dec 71.
- Dirofilaria* infection. Occurrence in northeastern New York. Davies, P. et. al. NY State J Med 73:1999-2001, 1 Aug 73.
- Four more cases of human infection with *Dirofilaria* (*Nochtiella*). Dissanaïke, A. S. et. al. Ceylon Med J 17:105-12, Jun 72.
- Dirofilaria immitis* (dog heartworm) as a cause of a pulmonary lesion in man. Feld, H. Radiology 108:311-2 Aug 73.
- Dirofilaria immitis*. A cause of pulmonary coin lesions in human beings. Hendricks, G. L. et al. Ann Thorac Surg 16:526-30 Nov 73.
- Pulmonary dirofilariasis. Hoch, W. S. et. al. J Thorac Cardiovasc Surg. 67:159-63, Jan 74.
- Meningeal irritation, hemoptysis and eosinophilia--a case of human dirofilariasis. Feldman, R. G. et. al. JAMA 228:1018-9, 20 May 74.
- Dirofilariasis: diagnostic consideration for pulmonary "coin lesions" Robinson, M. J. et. al. South Med J 67:461-2, Apr 74.
- Dirofilaria* infection in man in Ceylon. Dissanaïke, A. S. Southeast Asian J Trop Med Public Health 4:274-5, Jun 73.
- Letter: Subcutaneous dirofilariasis in man--not so rare. D. E. Carner. Trans R Soc Trop Med Hyg 67:887-8, 1973.
- Dirofilariasis as a cause of eosinophilic meningitis in man diagnosed by immunofluorescence and Arthus hypersensitivity. Dobson, C. et. al. Trans R Soc Trop Med Hyg 68(3):223-8, 1974.
- The prevalence of antibodies to *Dirofilaria immitis* in Aboriginal and Caucasian Australians. Welch, J. S. et al. Trans R Soc Trop Med Hyg 68 (6):466-72, 1974.
- Dirofilaria immitis* (dog heartworm) as a cause of pulmonary infarction in man. Martire, J. R. et al. Md State Med J 24(4):62-3, Apr 75.