

DTIC FILE COPY



Institute Report No. 256

AD-A192 252

Open Wound Drainage Versus Wound Excision on the Modern Battlefield

**M. L. Fackler, M.D.
J.P.L. Breteau, D.V.M.
L.J. Courbil, M.D.
R. Taxit, D.V.M.
J. Glas, D.V.M.
and
J.P. Fievet, M.D.**

**Division of Military Trauma Research
Letterman Army Institute of Research
Presidio of San Francisco, CA 94129-6800**

and

**Surgical Research Laboratory of the French Army Medical Corps
Institute of Tropical Medicine
Marseille, France**

**DTIC
ELECTE
MAR 22 1988
S H D**

February 1988

**LETTERMAN ARMY INSTITUTE OF RESEARCH
PRESIDIO OF SAN FRANCISCO, CALIFORNIA 94129**

DISTRIBUTION STATEMENT A

**Approved for public release;
Distribution Unlimited**

88 3 21 145

**Open Wound Drainage Versus Wound Excision on the Modern Battlefield--Fackler
et al.**

Reproduction of this document in whole or in part is prohibited except with the permission of the Commander, Letterman Army Institute of Research, Presidio of San Francisco, California 94129-6800. However, the Defense Technical Information Center is authorized to reproduce the document for United States Government purposes.

Destroy this report when it is no longer needed. Do not return to the originator.

Citation of trade names in this report does not constitute an official endorsement or approval of the use of such items.

In conducting the research described in this report, the investigation adhered to the "Guide for the Care and Use of Laboratory Animals," as promulgated by the Committee on Revision of the Guide for Laboratory Animal Facilities and Care, Institute of Laboratory Animal Resources, National Research Council.

This material has been reviewed by Letterman Army Institute of Research and there is no objection to its presentation and/or publication. The opinions or assertions contained herein are the private views of the author(s) and are not to be construed as official or as reflecting the views of the Department of the Army or the Department of Defense. (AR 360-5)

  8 Feb 88

Edwin S. Beatrice
COL, MC
Commanding

(date)

This document has been approved for public release and sale; its distribution is unlimited.

REPORT DOCUMENTATION PAGE

1a. REPORT SECURITY CLASSIFICATION UNCLASSIFIED		1b. RESTRICTIVE MARKINGS	
2a. SECURITY CLASSIFICATION AUTHORITY		3. DISTRIBUTION/AVAILABILITY OF REPORT This document has been approved for public release and sale. Unlimited.	
2b. DECLASSIFICATION/DOWNGRADING SCHEDULE		5. MONITORING ORGANIZATION REPORT NUMBER(S)	
4. PERFORMING ORGANIZATION REPORT NUMBER(S)		7a. NAME OF MONITORING ORGANIZATION US Army Medical Research and Development Command	
6a. NAME OF PERFORMING ORGANIZATION Letterman Army Institute of Research		6b. OFFICE SYMBOL (if applicable)	
6c. ADDRESS (City, State, and ZIP Code) Division of Military Trauma Research, LAIR Presidio of San Francisco, CA 94129-6800		7b. ADDRESS (City, State, and ZIP Code) Fort Detrick, Frederick, MD 21701	
8a. NAME OF FUNDING/SPONSORING ORGANIZATION		8b. OFFICE SYMBOL (if applicable) SGRD-UL-MT	
8c. ADDRESS (City, State, and ZIP Code)		9. PROCUREMENT INSTRUMENT IDENTIFICATION NUMBER	
10. SOURCE OF FUNDING NUMBERS		11. TITLE (Include Security Classification) (U) Open Wound Drainage Versus Wound Excision on the Modern Battlefield	
PROGRAM ELEMENT NO. 62772A		PROJECT NO. 3S1627 72A874	
TASK NO. AA		WORK UNIT ACCESSION NO. 109	
12. PERSONAL AUTHOR(S) M.L. Fackler, MD, JPL Breteau, DVM, LJ Courbil, MD, R. Taxit, DVM, J. Glas, DVM, and J.P. Fievet, MD		13a. TYPE OF REPORT N/A	
13b. TIME COVERED FROM _____ TO _____		14. DATE OF REPORT (Year, Month, Day) February 1988	
15. PAGE COUNT 23		16. SUPPLEMENTARY NOTATION	
17. COSATI CODES		18. SUBJECT TERMS (Continue on reverse if necessary and identify by block number) Gunshot wound, wound treatment, high-velocity	
FIELD		GROUP	
SUB-GROUP			
19. ABSTRACT (Continue on reverse if necessary and identify by block number) ABSTRACT Military dogma preaches that excision of all injured tissue around the path of a penetrating projectile is essential in wound treatment. To find out whether excising injured muscle surrounding a bullet path benefits healing over and above the benefit provided by a simple release of tension by incision, two groups of 90 kg swine were shot in the hind leg by a replica of the AK-74 Assault Rifle projectile. One group was treated by excision of injured tissue around the projectile path; in the other group no tissue was excised. Both groups were given parenteral penicillin for five days, and simple gauze dressings were used to cover the wounds. No difference in healing time occurred; the wounds in both groups had closed and no epithelial defect remained by 20 to 22 days. (continued on reverse)			
20. DISTRIBUTION/AVAILABILITY OF ABSTRACT ☒ UNCLASSIFIED/UNLIMITED ☐ SAME AS RPT ☐ DTIC USERS		21. ABSTRACT SECURITY CLASSIFICATION UNCLASSIFIED	
22a. NAME OF RESPONSIBLE INDIVIDUAL M.L. Fackler		22b. TELEPHONE (Include Area Code) (415) 561-5818	
		22c. OFFICE SYMBOL SGRD-UL-MT	

Block 19. Abstract (cont.)

These results indicate that the simple extremity wound caused by the modern generation assault rifle, provided with adequate open drainage and systemic penicillin, heals as rapidly when the body defense mechanisms handle the disrupted tissue as when an attempt is made to excise it surgically.

ABSTRACT Military dogma preaches that excision of all injured tissue around the path of a penetrating projectile is essential in wound treatment. To find out whether excising injured muscle surrounding a bullet path benefits healing over and above the benefit provided by a simple release of tension by incision, two groups of 90 kg swine were shot in the hind leg by a replica of the AK-74 Assault Rifle projectile. One group was treated by excision of injured tissue around the projectile path; in the other group no tissue was excised. Both groups were given parenteral penicillin for five days, and simple gauze dressings were used to cover the wounds. No difference in healing time occurred; the wounds in both groups had closed and no epithelial defect remained by 20 to 22 days. These results indicate that the simple extremity wound caused by the modern generation assault rifle, provided with adequate open drainage and systemic penicillin, heals as rapidly when the body defense mechanisms handle the disrupted tissue as when an attempt is made to excise it surgically. Keywords: Bullet Wounds.



Accession For	
NTIS GRA&I	☒
DTIC TAB	☐
Unannounced	☐
Justification	
By	
Distribution/	
Availability Codes	
Dist	Avail and/or Special
A-1	

The body's reaction to local injury results in swelling. If this engorgement due to increased circulation and trans-capillary protein and water loss is confined, it can cause strangulation of circulation with destruction of far more tissue than that disrupted by the initial injury. French surgeons as early as Paré (1) understood this concept and its practical consequences. They incised to relieve tissue tension around wounds. In 1737 LeDran (2) used "débrider" to describe incision to relieve tension on the underlying parts and establish drainage, as did Percy (3) in 1792 and Larrey (4) in 1812. In this context, the French verb "débrider" (from which the noun debridement is derived) means "to remove constriction by incision" (5). Severely disrupted tissue might also have been removed during the procedure, but the emphasis was distinctly on the release of tension and drainage by incision. Although debridement continues to be used in this meaning by present-day French surgeons, it means wound excision to most English-speaking surgeons. This confusion of terms appears to have originated from the 1917 Inter-Allied Surgical Conference in Paris (6)*.

* The confusion generated in the wound ballistics literature by the mistranslation/misinterpretation of the Inter-Allied Surgical Conference's French text persists to this day. Rather than debridement we will use the terms "wound incision" and "wound excision" to avoid misunderstanding.

Although modern military dogma, especially since the Vietnam conflict, has stressed wound excision as the sole saviour of life and limb on the field of battle, (7-9) we have been unable to find any valid clinical or experimental data showing that excising the injured tissue around a wound added any benefit over that obtained from incision to release pressure and establish adequate drainage.

Excision of the entire projectile path including all surrounding tissue that appears injured can require a much larger operation than the incision needed to release tension and establish drainage. Larger operations take longer and have increased risks (anesthetic complications, blood replacement risks,

etc.). The potential for deformity and disability increases with the amount of tissue removed. Good sense demands that this extra use of surgical resources and increased risk to the patient be unequivocally justified. This is especially pertinent in the battlefield scenario, where the number of wounded may overwhelm available surgical facilities.

This study was designed to determine if excision of tissue around the projectile path has any beneficial effect on wound healing in the uncomplicated extremity wound caused by the modern assault rifle. The study was modeled to conform as closely as possible to the real life battlefield situation. Pigs with thighs approximately the size of the average human thigh were shot with a bullet causing the same disruption as the Russian AK-74 assault rifle, and all the animals were given parenteral penicillin (beginning 30 minutes after the shot and maintained for five days).

The wounds in which the damaged tissue around the projectile path was excised healed no faster than those in the control group.

METHODS

Two groups, each composed of five large white domestic 90±5 kg pigs, were studied. Each pig was anesthetized with an initial dose of intramuscular ketamine (10 mg/kg) followed by intravenous ketamine given via ear vein as needed. Each pig was shot once through the proximal part of one hind leg while under general anesthesia. All shots were made with the pig in the supine position with a hind limb held in the extended position. All shots were made transversely: the bullet path at 90 degrees to the long axis of the swine body and the shot placed so that the entrance wound was on the inside of the leg and the exit on the outer surface.

To insure that each shot was placed in exactly the same anatomic location in the leg, measurements taken from bony landmarks were used to determine the shot location. A #26 injection needle was placed in the skin to mark the point of aim, and an x-ray film was taken with a portable machine. The needle position was adjusted as needed, and additional x-ray films were taken to verify the location. This was repeated as

many times as necessary to assure anatomic reproducibility of the shots from pig to pig. After the shot another x-ray film was taken along the bullet track to compare muscle disruption identifiable on the x-ray film. The bullet path through tissue was placed 7 cm from the nearest cortex of the femur. A 25x25x50 cm block of ordnance gelatin (10% by weight) was placed behind the leg in order to catch the bullet after it had passed through the leg and verify that there was no fragmentation or deformation of the projectile. All shots were made using a heavy test bolt action mounted on a solid adjustable base. A 50-cm long barrel with a 5.56-mm bore diameter, chambered for the standard French and American (M-16) military cartridge and having a rifling twist of one turn per 23 cm, was used for all shots. This barrel was chosen after previous experimentation showed that it provided sufficient bullet rotation to stabilize the bullet in air and to guarantee that it strike the leg while traveling point forward (with little or no perceptible yaw angle). All shots were made with the rifle muzzle 3 m from the surface of the leg. Bullet velocities were measured with an Oehler Model 33 Chronograph (Oehler Research, Inc., Austin, Texas); impulses to start and stop the timer were generated by the bullet breaking a circuit of fine metal foil printed on thin paper. Screens were spaced 1 m apart and placed midway between the rifle muzzle and the target.

The bullets used were made on a lathe from solid brass rod. They had the same length and same basic ogival form as the bullet from the Russian AK-74 assault rifle. Experimentation was done with shots into ballistic gelatin at the wound ballistics laboratory of the Letterman Army Institute of Research to determine the exact projectile shape that would yaw at the same penetration depth as the bullet from the Russian AK-74 assault rifle. The bullet developed in these studies reproduces the wound profile shown in Fig. 1, except that it does not make the right angle turn in the latter half of its penetration. This makes the bullet easier to catch in the gelatin back-up blocks and does not affect the experiment since the pig leg used is only 12 to 15 cm thick. This brass bullet does not deform or fragment on striking soft tissue and replicates the wound produced by the AK-74 (Fig. 1) bullet.

Thirty minutes after wounding, each animal in both groups was given 2.5 million units of penicillin G intramuscularly. This dose was given two times daily for five days. The animals in the experimental group were operated upon forty-five minutes after wounding, while still under anesthesia. Each operation was done by the same team--one French military surgeon and one American military surgeon (both were experienced combat surgeons). Each wound was explored; in the regions near the exit where marked muscle disruption had occurred, tissue that appeared severely damaged or nonviable was excised, photographed, and weighed. The punctate entrance wounds were excised with an elliptical skin incision (1 cm wide and 3 cm long), the wounds were irrigated with normal saline to remove blood clots and any foreign material, hemostasis was attained using electrocautery, and the wounds were dressed with bulky sterile dry gauze laid lightly in the gaping wound cavity and held in place with elastic adhesive bandage.

In each of the five animals of the control group, visual inspection showed large and stellate exit wounds. The decompression and provision for drainage were judged to be adequate and thus no incisions needed to be done. No surgery was done on the control group animals. Dressings were applied to the wounds as described above for the experimental group.

In both groups it was necessary to wrap the 15-cm wide adhesive bandage circumferentially around the proximal portion of the leg and also circumferentially around the abdomen to keep the animals from removing the dressing. All dressings were changed every 48 hours until the skin wound had closed and was completely covered with epithelium. The same anesthesia technique was used for the dressing changes as had been used for the shot. Photographs were taken of the entrance and exit wounds immediately after wounding, after the operation (for experimental group), and at each dressing change. Rectal temperatures were taken twice daily on each pig throughout the period of the experiment.

After healing was complete the animals were again anesthetized and put to death by shots made into vital organs; the area of the thigh including the gunshot wound was then sectioned for histologic study.

An additional animal was shot under the same conditions but was not included in either group. It was shot to follow the evolution of the marked skin blanching around the exit wound that was noted to some degree in all of the animals of both groups. The early evolution of this intense cutaneous vasoconstriction could not be followed in the control or experimental animals since the protocol called for covering these wounds with a dressing, but it was noted that in all cases the blanching had disappeared by the time of the first dressing change. This animal was kept anesthetized in the position it was shot, and the wound was photographed at 30-minute intervals until the blanching disappeared (three hours). This animal was then killed while still under anesthesia by additional shots into the abdomen and thorax.

RESULTS

All the exit wounds in the experimental and control groups were stellate, and measured between 11.5 and 13.5 cm from the tips of opposing skin splits (Figs. 2 and 3). After the anesthetic effects disappeared all of the swine moved about. After 24 hours they began to bear weight on the injured leg and after 48 hours had little limp in their gait. During the dressing changes, obviously necrotic muscle was apparent in all of the control animals as shown in Figure 4. Some necrotic muscle was also seen in two of the five experimental group animals. Figure 4 shows a control exit wound after four days, and Figure 5 shows an experimental group exit wound after four days. Necrotic tissue in both groups separated and was expelled between the 10th and 12th day. Healthy granulation tissue appeared in all the wounds and had lined the wounds under the separating necrotic muscle. Rapid wound contraction took place beginning about the 10th day and by the 20th to the 22nd day all the wounds were healed. There was no difference in time of healing between the two groups. All animals in both groups remained afebrile throughout the healing process. In both groups all bullets captured in the gelatin block were found in a base-forward position as predicted by the wound profile shown as Figure 1. All bullets were completely undeformed except for rifling marks. In no case were any pieces of muscle found in or on the surface of the gelatin block (muscle pieces

in or on the gelatin are seen with nearly all shots using fragmenting bullets).

The control wounds all appeared "dirty" before the nonviable tissue had been ejected. Two of the wounds in the experimental group in which all "nonviable appearing" tissue had been excised showed some remaining nonviable tissue at the first dressing change.

Comparison photographs taken of the exit wound in the "extra" pig that was shot to show the evolution of vasoconstriction around the exit wounds are shown in Figures 6 and 7. Marked blanching extending from the wound around almost half the circumference of the leg was seen immediately after the shot (Fig. 6). This blanching disappeared gradually over a three-hour period as the hyperemic border moved toward the wound (Fig. 7).

In none of the wounds was there loss of more than a few cubic centimeters of blood from the wound, and no measures were needed to control blood loss except when additional excision of tissue was done (in the experimental group).

DISCUSSION

The experimental work presented here shows that the large stellate exit wounds caused by the modern assault rifle (Figs. 2 and 3) may appear devastating but they heal in 20 to 22 days even with no surgical treatment whatsoever as shown by the control group in this study. This is consistent with what would be expected from our knowledge of wound pathophysiology. The splits in skin, muscle, and fascia were caused by stretching of these tissues from temporary cavitation (Fig. 1). This mechanical decompression, along with penicillin coverage to eliminate the threat of invasive bacteremia by hemolytic streptococcus, presumably produced conditions that insured unimpeded access to the damaged area by the body's defense mechanisms. Rather than causing the widespread tissue destruction suggested by many (7-9), the temporary tissue displacement in these uncomplicated extremity wounds produced well-drained stellate exit wounds that actually appeared to augment the healing process. The temporary tissue displacement also caused localized intense but transient

vasoconstriction in the skin. The attenuation of blood loss from the disrupted muscle indicates that probably a transient vasoconstriction also occurred there.

The rapidity with which nonviable soft tissue was separated and expelled was particularly impressive, although the time is consistent with historic reports based on direct observation of soft tissue extremity wounds (4). If, as in common practice, excision of an extremity wound is done the day the wound occurred and the wound is closed by suture five days later, sutures must generally remain in place for 14 days. This totals 19 days. There appears to be little if any time saved by the method of excision and delayed primary closure over the 20 to 22 days the body's healing mechanisms took to do the job in our study. Disadvantages of excision include increased use of surgical resources (which may be in short supply), anesthetic complications, complications associated with bed rest (the excised wound is fragile after closure and needs immobilization for up to two weeks during which time the patient remains in bed), increased personnel needed to care of bedridden patients (to say nothing of the manpower needed in case of emergency evacuation). Patients treated by simply opening the wound as needed (with wound irrigation and trimming away of easily accessible grossly disrupted tissue if time and circumstances permit) can generally change their own dressings. If the wound is uncomplicated and not too large, these patients can be ambulatory and require little clinical care. They can even do useful light physical tasks.

Origins of "wound excision" date from the late 1890's. By this time general anesthesia allowed prolonged surgical procedures and Semmelweis and Lister had already shown the dangers of bacterial invasion. However, despite antiseptic measures, pyemia, septicemia and erysipelas remained major causes of death in the war wounded (10). Friedrich originated the idea of excising the bacteria-containing area around the contaminated wound. He lamented, in regard to invasive infection, "...dann noch direct treffende Angriffsmittel besitzen wir nicht" (we have no direct means of fighting the problem) (11). His guinea pig experiments had shown that it took clostridia at least six hours to invade past 2 mm in muscle in a wound where he had placed dirt and then closed. He reasoned

that if the wound could be excised in this six-hour period the bacteria would be removed and the wound would heal without infection.

In World War I cultures taken from fresh war wounds grew hemolytic streptococcus in 10 to 15% of cases, but after a week in the hospital over 90% of wounds were infected with this bacteria (12,13), and "...streptococcal bacteremia was by far the most important cause of death in cases of war wound." (14) At that time in history no effective means of combatting invasive streptococcal infection was available. Early wound excision with immediate wound closure was the only way to avoid the common and deadly consequences of secondary streptococcal infection of open wounds (13).

Meticulous excision of the war wound, done under strict aseptic conditions before bacterial invasion had taken place, by able, conscientious, and well trained surgeons working under ideal conditions, can be followed by immediate wound closure by suture and yield superb results. The remarkably low breakdown rate of only 2.36% for 1,760 medium to large uncomplicated soft tissue wounds was reported by LeMaitre (15). DePage (16) also reported impressive results and Gray (17) was a strong proponent of the method. It must be emphasized that the surgery detailed by LeMaitre and DePage was done in specialized treatment units. LeMaitre's group received only patients with soft tissue wounds of no more than moderate severity; DePage worked in an 80-bed experimental clinic. In both cases they were able to keep those operated upon under their care until the wounds were healed. Any possibility that the patient might have to be moved in the first two weeks after surgery was considered a contraindication to wound excision (15,16). The region operated upon was immobilized, and the patient was not moved for 16 to 18 days; LeMaitre stated that if these conditions could not be fulfilled, wound excision and primary suture could not be expected to yield good results (15). Other prerequisites to the use of the technique were: 1. The patient must be in good condition, not in shock, and have a recently inflicted, uncomplicated (no bone or arterial injury) soft tissue wound. 2. There must exist ideal conditions for a long meticulous operation, absolutely sterile conditions in the operating room, and an experienced and skilled

surgeon provided with ample assistance. 3. There must be good general anesthesia (only Gray (17) attempted wound excision under local anesthesia). 4. Surgical resources must be more than adequate to handle the number of wounded. LeMaitre admits that this procedure in wartime is suited only to periods of relative calm.

Encouraged by the reported successes of wound excision with primary closure, others used the technique in cases for which it was never intended. High mortality resulted (18-20). These poor results led the Inter-Allied Conference in 1917 (6) to recommend wound excision without the immediate closure. This unfortunate choice kept the disadvantage of the method (massive use of surgical resources) and lost its main benefit (the closed wound). The conference delegates apparently forgot that the tedious meticulous wound excision was done in the first place only to allow immediate closure. The originator of wound excision, Friedrich (11), advised simple incision as needed to release tension and establish drainage ("offenhaltende Behandlung") for cases which did not meet his prerequisites for use of the technique. LeMaitre (15), the most successful practitioner of wound excision in the war wounded, adopted the same "debridement judicieux" or incision and open treatment for those who did not meet his even more rigorous prerequisites for wound excision and immediate closure. Friedrich and LeMaitre, in giving us the scientific basis for wound excision, also give us the best argument against its use in a wartime scenario. The first author of the present paper cannot remember a time in 1968 in DaNang, RVN, when any patient met the LeMaitre prerequisite for wound excision, i.e. after surgery he must remain in bed with the wounded area immobilized for two weeks without being evacuated to another hospital. Fresh wounded were constantly arriving and those who had been operated upon had to be moved out to make room.

This historical review shows how the method of wound excision, designed to avoid deaths from invasive hemolytic streptococcus bacteremia, has persisted despite the elimination of this threat by the use of penicillin. Also, regarding the threat of gas gangrene, in 1947 Altemeier et al (21) reproduced the guinea pig model (the scientific foundation of wound excision) used in 1898 by Friedrich but added crushed

muscle and injected live clostridial organisms in addition to the dirt. All these control animals died in three days just as in Friedrich's experiment. Altemeier et al (21) however, were able to keep the experimental group animals alive by treating them with parenteral penicillin. British studies using sheep showed comparable convincing results (22), and massive detailed controlled studies (23) on the effectiveness of penicillin treatment of battle casualties in World War II were unanimous in their recognition of the formidable importance of this, then new, treatment modality. Had the Inter-Allied Conference of 1917 adopted the rational method of handling all wounds by release of tension and open drainage, the wound excision method might not have persisted into an era in which its raison d'être no longer exists. On the modern battlefield, it cannot be claimed that the simple open and well drained wound of the extremity poses a threat to life in the presence of an adequate blood level of penicillin or other comparable antibiotic.

The marked skin blanching seen around and to the right of the wound shown in Figure 6 gradually diminishes after wounding and is generally gone by three hours (Fig. 7). Those familiar with the body's reactions to trauma will not be surprised by this transient vasoconstriction in response to the sudden and violent stretch of temporary cavitation (Fig. 1). The subsequent graphic demonstration of increasing blood supply in the area around the projectile wound is inconsistent with the concept that one must "cut till it bleeds" in removing tissue for treatment of gunshot wounds. This observation of gradually increasing blood flow after initial intense vasoconstriction in the skin of the area stretched by temporary cavitation, along with the lack of any significant bleeding from the underlying muscles, fits with what we would expect of the body's defenses in reaction to injury. These observations are consistent with all studies we could find in which animals were kept alive after wounding for objective evaluation; less lasting damage was reported than was estimated from observation of the wound in the first few hours after it was inflicted (24-29). Objective observations from the field of battle in World War II also showed that "It is surprising to see how much apparently nonvital tissue recovered." (30) Review of experience from the Korean

conflict also revealed "...excision of devitalized tissue failed to express the objectives of initial wound management... such experiences led naturally to the principle of incision, applicable to both skin and fascia, as one of the major steps in initial wound management,"(31) as well as "The role of antibiotics in the prevention and treatment of infections cannot be overemphasized."(32) Thus the objective experience gained by treating great numbers of the wounded appears quite consistent with our experimental findings.

What, then, is the origin of the modern military dogma on treatment of gunshot wounds? It appears to have resulted from the wound ballistics misconceptions of the post-Vietnam era.(33,34) Although objective testing shows that a bullet's striking velocity does not correlate with the amount of tissue disruption it causes (35), much fallacious dogma has been generated from the false premise that a projectile's striking velocity does foretell the amount of tissue disruption it causes. An example of the illogical and unsupported modern dogma is the idea that an uncomplicated extremity wound with small, punctate entrance and exit and no evidence of significant muscle damage must be widely excised if it was made by a "high-velocity" projectile.(7-9) It has been pointed out by those throughout history who have treated this type of wound that it heals very well, needing no surgery.(13,30,36-40) Even the practitioners of wound excision in the pre-antibiotic era of World War I (15-17) specifically excluded this type of wound from surgical treatment.

In summary, our study showed excellent healing in uncomplicated extremity rifle wounds that were free from tension and well drained. Wounds in which an attempt was made to identify and excise tissue that was nonviable healed no faster than the control group in which no tissue was excised. We suggest that our findings and the objective historical evidence support adoption of a more rational and conservative approach to the handling of uncomplicated extremity wounds caused by the modern assault rifle.

REFERENCES

1. Paré A. Les oeuvres d'Ambroise Paré. 8th ed. Paris: Nicolas Buon, 1628: 399, 436, 437, 473.
2. LeDran H. Traité ou Réflexions Tirées de la Pratique sur les Playes d'Armes à Feu. Paris: Osmont, 1737: 54.
3. Percy PF. Manuel du Chirurgien d'Armée ou Instruction de Chirurgie Militaire. Paris: Chez Mequignon l'aîné, 1792:180.
4. Larrey DJ. Mémoires de Chirurgie Militaire et Campagnes. vol 2. Paris: J Smith, 1812: 393, 498, 394.
5. Girard D, DuLong G, Van Oss O, Guinness C, eds. Cassells French Dictionary, New York: Macmillan, 1979: 222.
6. Comptes-rendus de la Conférence Chirurgicale Interalliée pour l'étude des Plaies de Guerre. Paris: Fournier, 1917.
7. Whelan TJ Jr. Missile-caused wounds. In: Emergency war surgery-NATO Handbook, 1st US revision. Washington, DC: Government Printing Office, 1975.
8. Gill W, Long WB III. Shock trauma manual. Baltimore: Williams & Wilkins, 1978: 35.
9. Rybeck B. Missile wounding and hemodynamic effects of energy absorption. Acta Chir Scand Suppl 1974;450:5-32.
10. Reyer C. Antiseptische und offene Wundbehandlung. Arch Klin Chir 1876;19:712-27.
11. Friedrich PL. Die aseptische Versorgung frischer Wunden, unter Mittheilung von Thier-Versuchen ueber die Asukeimungszeit von Infectionserregern in frischen Wunden. Arch Klin Chir 1898;57:288-310.
12. Franz C. Lehrbuch der Kriegschirurgie. 3rd ed. Berlin: Springer, 1942: 83.

13. Bailey H. Surgery of modern warfare. 2nd ed., vol I. Baltimore: Williams & Wilkins, 1942: 22, 94, 96.
14. Callender GR, Coupal JF. The medical department of the United States Army in the World War. vol 12. Washington, DC: US Government Printing Office, 1929: 414.
15. LeMaitre R. A propos de 2537 cas de sutures primitives pour plaies de guerre. Lyon Chir 1918;15:65-108.
16. DePage A. General considerations as to the treatment of war wounds. Ann Surg 1919;69:575-88.
17. Gray HMW. The early treatment of war wounds. London: Oxford University Press, 1919.
18. Wangenstein OH, Wangenstein BA. Debridement. In: The rise of surgery from empiric craft to scientific discipline. Minneapolis: University of Minnesota Press, 1978: 61.
19. Trueta J. The principles and practice of war surgery. St. Louis: Mosby, 1943: 36.
20. Hoover HW, Ivins JC. Wound debridement. Arch Surg 1959;70:701-10.
21. Altemeier WA, Furste WL, Culbertson WR. Chemotherapy in gas gangrene. Arch Surg 1947;55:668-80.
22. Owen-Smith MS, Matheson JM. Successful prophylaxis of gas gangrene of the high-velocity missile wound in sheep. Br J Surg 1968;55:36-9.
23. Porritt AE. Penicillin therapy and control in 21 army group. Printed and bound by Printing and Stationery Service of the British Army of the Rhine, May 1945.
24. Harvey EN. Studies on wound ballistics, In: Andrus CE, Bronk DW, Corden GA Jr, et al., eds. Advances in Military Medicine. Boston, Little, Brown, 1948.

25. Dzemian AJ, Mendelson JA, Lindsey D. Comparison of the wounding characteristics of some commonly encountered bullets. J Trauma 1961;1:341-53.
26. Mendelson JA, Glover JL. Sphere and shell fragment wounds of soft tissues: Experimental study. J Trauma 1967;7:889-944.
27. Hopkinson DAW, Watts JC. Studies in experimental missile injuries of skeletal muscle. Proc R Soc Med 1963;56:461-8.
28. Wang ZG, Qian CW, Zhan DC, Shi TZ, Tang CG: Pathological changes of gunshot wounds at various intervals after wounding. Acta Chir Scand Suppl 1982;508:197-210.
29. Ziervogel JF. A study of muscle damage caused by the 7.62 NATO rifle. Acta Chir Scand Suppl 1979;489:131-5.
30. Ferguson LK, Brown RB, Nicholson JT, Stedman HE. Observations on the treatment of battle wounds aboard a hospital ship. US Nav Med Bulletin 1943;41:299-305.
31. Lyons C. Symposium on treatment of trauma in the armed forces. Washington, DC: Army Medical Service Graduate School, 10-12 March 1952: XV-2.
32. Seeley SF. Symposium on treatment of trauma in the armed forces. Washington, DC: Army Medical Service Graduate School, 10-12 March 1952: III-3.
33. Fackler ML. What's wrong with the wound ballistics literature, and why. Institute Report # 239. Presidio of San Francisco: Letterman Army Institute of Research, July 1987.
34. Fackler ML. Wound ballistics: A review of common misconceptions. JAMA (in press)
35. Fackler ML. Ballistic injury. Ann Emerg Med 1986;15:1451-5.
36. Abbott FC. Surgery in the Graeco-Turkish war. Lancet 1899;1:152-6.

37. Borden WC. Military surgery. Proc Mil Surg 1900;9:3-68.
38. LaGarde LA. Characteristic lesions caused by projectiles. In: Gunshot injuries. 2nd ed. New York: William Wood and Co, 1916: 48.
39. Adolph PE. Experiences in war surgery in China. Ann Surg 1944;119:134-43.
40. Jolly DW. Field surgery in total war. New York: Hoeber, 1941: 68.

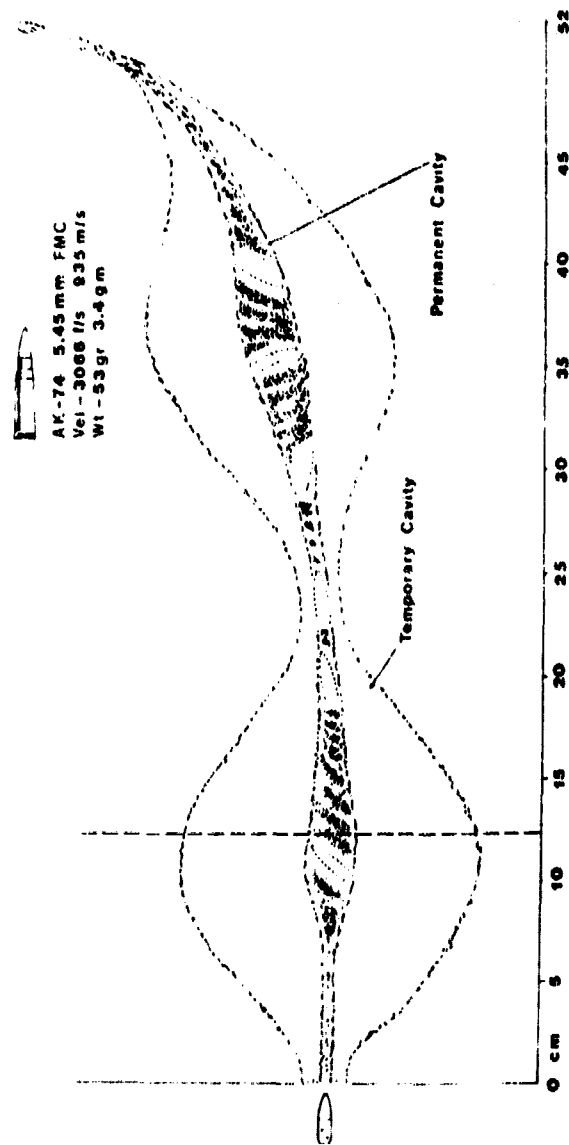

Fig. 1. Wound profile of projectile with line drawn at 12 cm. This was the approximate thickness of the legs at the point they were shot.



Fig. 2. Exit wound, control group, immediately after shot



Fig. 3. Exit wound, experimental group, immediately after shot



Fig. 4. Exit wound, control group, 4 days after shot



Fig. 5. Exit wound, experimental group, 4 days after surgery

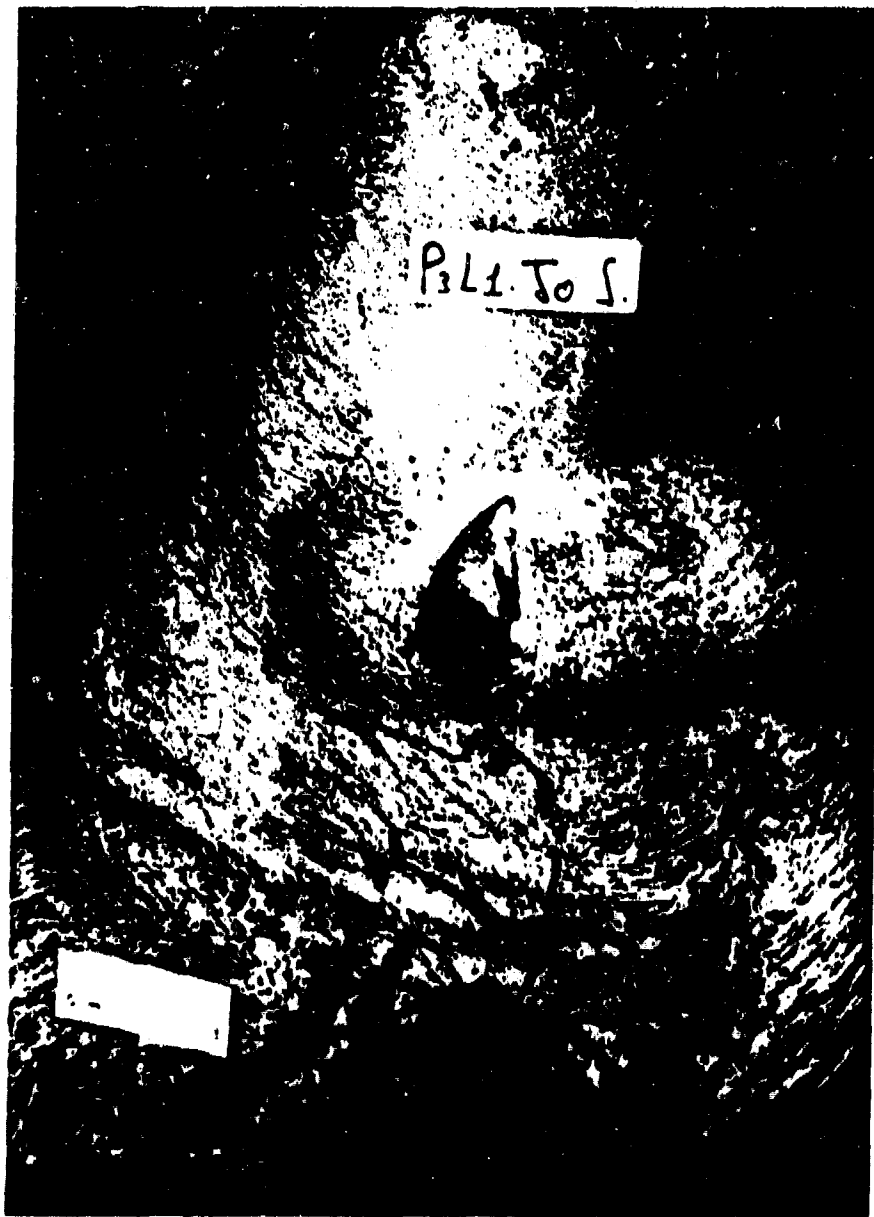

Fig. 6. Exit wound showing localized intense cutaneous vasoconstriction immediately after the shot

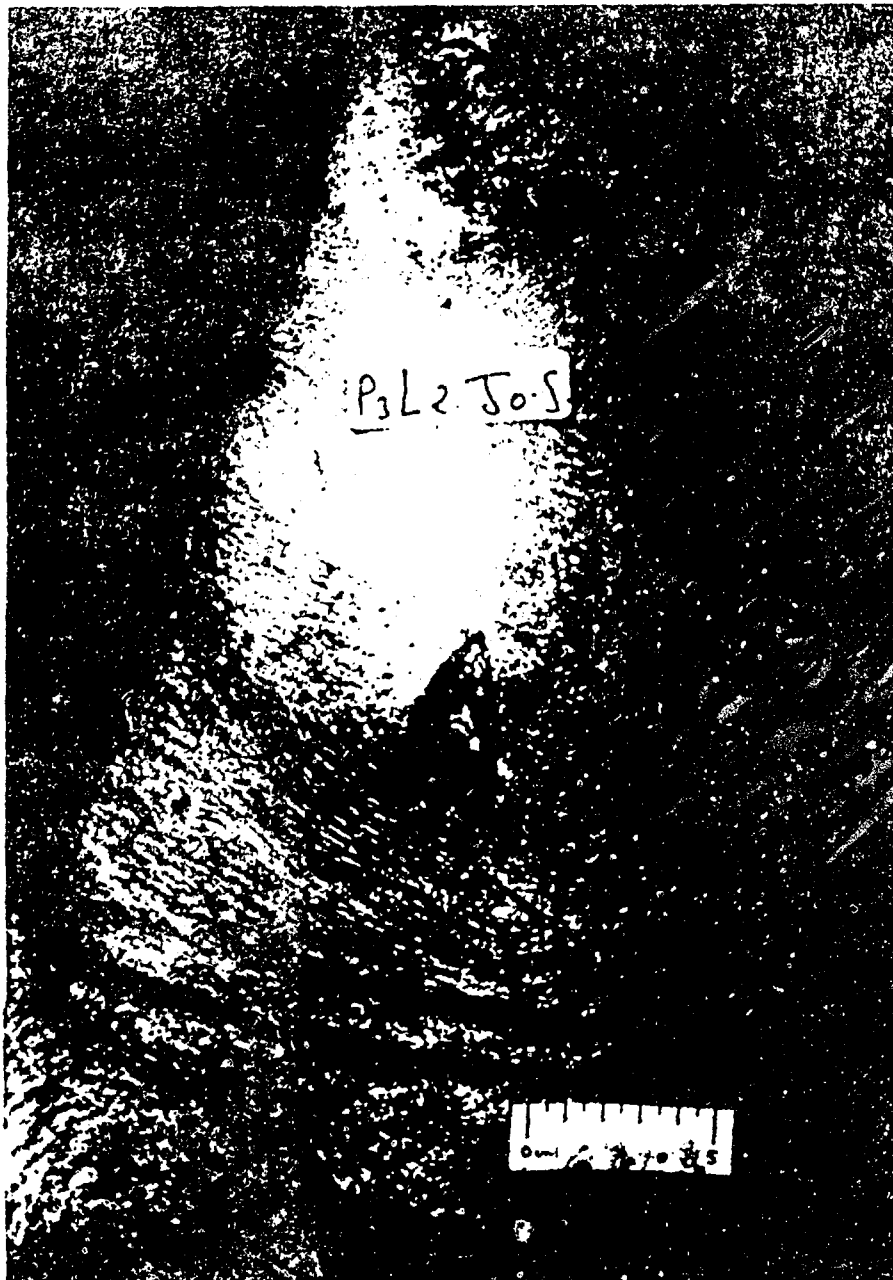

Fig. 7. Exit wound 3 hours after shot showing disappearance of cutaneous vasoconstriction

OFFICIAL DISTRIBUTION LIST

Commander
US Army Medical Research
& Development Command
ATTN: SGRD-RMS/Mrs. Madigan
Fort Detrick, MD 21701-5012

Defense Technical Information Center
ATTN: DTIC/DDAB (2 copies)
Cameron Station
Alexandria, VA 22304-6145

Office of Under Secretary of Defense
Research and Engineering
ATTN: R&AT (E&IS), Room 3D129
The Pentagon
Washington, DC 20301-3080

The Surgeon General
ATTN: DASG-TLO
Washington, DC 20310

HQ DA (DASG-ZXA)
WASH DC 20310-2300

Commandant
Academy of Health Sciences
US Army
ATTN: HSHA-CDM
Fort Sam Houston, TX 78234-6100

Uniformed Services University of
Health Sciences
Office of Grants Management
4301 Jones Bridge Road
Bethesda, MD 20814-4799

US Army Research Office
ATTN: Chemical and Biological
Sciences Division
PO Box 12211
Research Triangle Park, NC 27709-2211

Director
ATTN: SGRD-UWZ-I.
Walter Reed Army Institute of Research
Washington, DC. 20307-5100

Commander
US Army Medical Research Institute
of Infectious Diseases
ATTN: SGRD-ULZ-A
Fort Detrick, MD 21701-5011

Commander
US Army Medical Bioengineering Research
and Development Laboratory
ATTN: SGRD-UBQ-M
Fort Detrick, Bldg 568
Frederick, MD 21701-5010

Commander
US Army Medical Bioengineering
Research & Development Laboratory
ATTN: Library
Fort Detrick, Bldg 568
Frederick, MD 21701-5010

Commander
US Army Research Institute
of Environmental Medicine
ATTN: SGRD-UII-RSA
Kansas Street
Natick, MA 01760-5007

Commander
US Army Research Institute of
Surgical Research
Fort Sam Houston, TX 78234-6200

Commander
US Army Research Institute of
Chemical Defense
ATTN: SGRD-UV-AJ
Aberdeen Proving Ground, MD 21010-5425

Commander
US Army Aeromedical Research
Laboratory
Fort Rucker, AL 36362-5000

AIR FORCE Office of Scientific
Research (NL)
Building 410, Room A217
Bolling Air Force Base, DC 20332-6448

Commander
USAFSAM/TSZ
Brooks Air Force Base, TX 78235-5000

Head, Biological Sciences Division
OFFICE OF NAVAL RESEARCH
800 North Quincy Street
Arlington, VA 22217-5000

Commander
Naval Medical Command-02
Department of the Navy
Washington, DC 20372-5120

Wellspring Communications
Salem House
P.O. Box 733
Marshall, VA 22115