

AD_____

Award Number: W81XWH-06-1-0726

TITLE: Correlative Feature Analysis for Multimodality Breast CAD

PRINCIPAL INVESTIGATOR: Yading Yuan

CONTRACTING ORGANIZATION: University of Chicago
Chicago, Illinois 60637

REPORT DATE: September 2008

TYPE OF REPORT: Annual Summary

PREPARED FOR: U.S. Army Medical Research and Materiel Command
Fort Detrick, Maryland 21702-5012

DISTRIBUTION STATEMENT: Approved for Public Release;
Distribution Unlimited

The views, opinions and/or findings contained in this report are those of the author(s) and should not be construed as an official Department of the Army position, policy or decision unless so designated by other documentation.

REPORT DOCUMENTATION PAGE				<i>Form Approved</i> OMB No. 0704-0188	
Public reporting burden for this collection of information is estimated to average 1 hour per response, including the time for reviewing instructions, searching existing data sources, gathering and maintaining the data needed, and completing and reviewing this collection of information. Send comments regarding this burden estimate or any other aspect of this collection of information, including suggestions for reducing this burden to Department of Defense, Washington Headquarters Services, Directorate for Information Operations and Reports (0704-0188), 1215 Jefferson Davis Highway, Suite 1204, Arlington, VA 22202-4302. Respondents should be aware that notwithstanding any other provision of law, no person shall be subject to any penalty for failing to comply with a collection of information if it does not display a currently valid OMB control number. PLEASE DO NOT RETURN YOUR FORM TO THE ABOVE ADDRESS.					
1. REPORT DATE (DD-MM-YYYY) 01-09-2008		2. REPORT TYPE Annual Summary		3. DATES COVERED (From - To) 1 SEP 2007 - 31 AUG 2008	
4. TITLE AND SUBTITLE Correlative Feature Analysis for Multimodality Breast CAD				5a. CONTRACT NUMBER	
				5b. GRANT NUMBER W81XWH-06-1-0726	
				5c. PROGRAM ELEMENT NUMBER	
6. AUTHOR(S) Yading Yuan E-Mail: yading@uchicago.edu				5d. PROJECT NUMBER	
				5e. TASK NUMBER	
				5f. WORK UNIT NUMBER	
7. PERFORMING ORGANIZATION NAME(S) AND ADDRESS(ES) University of Chicago Chicago, Illinois 60637				8. PERFORMING ORGANIZATION REPORT NUMBER	
9. SPONSORING / MONITORING AGENCY NAME(S) AND ADDRESS(ES) U.S. Army Medical Research and Materiel Command Fort Detrick, Maryland 21702-5012				10. SPONSOR/MONITOR'S ACRONYM(S)	
				11. SPONSOR/MONITOR'S REPORT NUMBER(S)	
12. DISTRIBUTION / AVAILABILITY STATEMENT Approved for Public Release; Distribution Unlimited					
13. SUPPLEMENTARY NOTES					
14. ABSTRACT The purpose of this research is to develop correlative feature analysis methods for integrating image information from multi-modality breast images, taking advantage of the information from different views and/or different modalities, and thus improving the sensitivity and specificity of breast cancer diagnosis. During the second year of the project, we have expanded the multimodality database, which includes full-field digital mammograms, breast ultrasound images and breast MR images. We have further evaluated the performance of the proposed dual-stage segmentation method for the task of assessing the likelihood of malignancy of a mass lesion. We have developed a computerized correlative feature analysis framework to identify the correspondence between lesions imaged in different images, and evaluated its performance on two different mammographic view pairs, i.e. Cranio-Caudal versus Medio-Lateral and Cranio-Caudal versus Medio-Lateral-Oblique. Furthermore, we conducted a pilot study on computerized diagnosis of breast lesions with mammography and DCE-MRI.					
15. SUBJECT TERMS Multi-modality database, lesion segmentation, feature extraction, feature selection					
16. SECURITY CLASSIFICATION OF:			17. LIMITATION OF ABSTRACT UU	18. NUMBER OF PAGES 37	19a. NAME OF RESPONSIBLE PERSON USAMRMC
a. REPORT U	b. ABSTRACT U	c. THIS PAGE U			19b. TELEPHONE NUMBER (include area code)
Standard Form 298 (Rev. 8-98) Prescribed by ANSI Std. Z39.18					

Table of Contents

	<u>Page</u>
Introduction.....	4
Body.....	5
Key Research Accomplishments.....	9
Reportable Outcomes.....	10
Conclusion.....	11
References.....	12
Appendices.....	13

INTRODUCTION

It has been well recognized that merging information from different imaging modalities, such as mammography, sonography and dynamic contrast-enhanced magnetic resonance imaging (DCE-MRI), will greatly benefit the diagnosis of breast cancer [1-3]. To interpret images from different modalities, one essential problem is to address the nontrivial task of identifying corresponding images of lesions as seen with different imaging techniques. The purpose of this research is to develop correlative feature analysis methods for integrating image information from multi-modality breast images, taking advantage of the information from different views and/or different modalities, and thus improving the sensitivity and specificity of breast cancer diagnosis. During the second year of the project, we have further evaluated the performance of the proposed dual-stage segmentation method for the task of assessing the likelihood of malignancy of a mass lesion. We have developed a computerized correlative feature analysis framework to identify the correspondence between lesions imaged in different images, and evaluated its performance on two different mammographic view pairs, i.e. Cranio-Caudal versus Medio-Lateral and Cranio-Caudal versus Medio-Lateral-Oblique. Furthermore, we conducted a pilot study on computerized diagnosis of breast lesions with mammography and DCE-MRI.

BODY

Research Accomplishments

1. Database collection

We continued collecting a multi-modality image database from the University of Chicago Hospital, which includes full-field digital mammographic (FFDM) images, breast ultrasound (US) images and dynamic contrast-enhanced magnetic resonance (DCE-MR) images. The FFDM database consists of 167 malignant and 154 benign lesions. All the images were obtained from GE Senographe 2000D systems with a spatial resolution of $100\mu\text{m}\times 100\mu\text{m}$. The US database consists of 205 malignant solid lesions, 113 simple cysts and 139 benign solid lesions. The US images were obtained with a Philips HDI 5000 US unit and a 12-5MHz linear array probe. The pixel size varied from $51\mu\text{m}$ to $214\mu\text{m}$, with the average value of $109\mu\text{m}$. The MR database consists of 203 malignant and 131 benign lesions. The MR images were obtained from 1.5T GE scanners using T1-weighted 3D spoiled gradient echo sequences. For each case, one pre-contrast and five post-contrast series were taken and each series contained 60 coronal slices with a range of planar spatial resolution from $1.25\times 1.25\text{mm}^2$ to $1.6\times 1.6\text{mm}^2$. Slice thickness ranged from 3 to 4 mm depending on breast size.

All the lesions in the multi-modality database were identified by expert breast radiologists based on visual criterion and either biopsy or aspiration proven reports. An expert radiologist is helping us identify the correspondence of lesions appeared in different modality images.

2. Investigation of lesion segmentation to FFDM computer-aided diagnosis (CAD)

In the first-year report, we have developed a dual-stage method for lesion segmentation on FFDM images [4]. The performance of the proposed algorithm was evaluated by the area overlap ratio between computer segmentation and radiologist's outline.

We continued to evaluate the performance of the proposed segmentation algorithm for the task of assessing the likelihood of malignancy of lesion [5]. As characteristic features are extracted from the segmented lesion itself, or the neighborhood of the segmented lesion, the more accurately segmented lesions, the more meaningful and stable features are expected. In our study, 15 features were automatically extracted to quantify the characteristics of spiculation, margin, contrast, shape and texture. An effective subset of features were automatically selected by a stepwise method and merged with a Bayesian Artificial Neural Network (BANN) [6] to yield a discriminant score, which estimated the probability of malignancy (PM) for a given lesion. The performance of individual features and the selected feature subset was evaluated using receiver operating characteristic (ROC) analysis [7], with the area under the ROC curve (AUC) as a figure of merit.

We compared the classification performance of the proposed method with that of a conventional region-growing method [8], which was used for our previously developed CAD system for mammographic images. The FFDM dataset used in this study included 146 malignant and 134 benign cases [5]. The results showed that the performances of most of the spiculation features were improved with the dual-stage segmentation method. However, we failed to observe improvement for other features. In leave-one-out evaluation by lesion, the effective feature subset by the dual-stage segmentation, including two spiculation features and one gradient texture, yielded an AUC of 0.78, while the prior-selected feature subset from the region growing segmentation, including three spiculation features, one margin sharpness and one average gray level of lesion, yielded an AUC of 0.72. The difference is statistically significant ($p=0.04$). This work has been reported at the AAPM annual meeting, 2008. Please refer to Appendix A for more details.

3. Investigation of correlative feature analysis on FFDM

We developed a computerized correlative feature analysis (CFA) framework to differentiate between corresponding images of the same lesion in different views and non-corresponding images, i.e. images of different lesions [9]. For a pair of images from different mammographic views, mass lesions are firstly segmented from the surrounding tissue by the automatic segmentation method. Then various lesion features are automatically extracted from each of the two views to quantify the characteristics of density, size, texture and the neighborhood of the lesion, as well as its distance to the nipple. A two-step scheme is employed to estimate the probability that the two lesion images from different mammographic views are of the same physical lesion. In the first step, a correspondence score for each pair-wise feature is estimated by a BANN, which estimates the probability that the two images are corresponding, based on the specific feature. Then, a subset of these correspondence scores are selected by stepwise feature selection method and merged with another BANN to yield an overall probability of correspondence. ROC analysis is used to evaluate the performance of the individual features and the selected subset in the task of distinguishing corresponding and non-corresponding pairs.

We firstly applied this CFA to craniocaudal (CC) versus mediolateral (ML) views [9]. Based on the FFDM database, we constructed 123 corresponding image pairs and 82 non-corresponding pairs. It should be noted that before the two-step classification scheme, the correlation coefficients between the individual features from corresponding images were calculated. Only those features with correlation coefficient greater than 0.5 were regarded as useful candidates and thus performed further analysis. With leave-one-out (by physical lesion) evaluation, the distance feature outperformed among the 18 individual features, yielding an AUC of 0.81 ± 0.02 . The feature-correspondence score subset, which included distance, gradient texture and ROI-based correlation, yielded an AUC of 0.87 ± 0.02 . The improvement by using multiple feature scores was statistically significant compared to single feature performance ($p=0.01$).

We also investigated the effect of lesion segmentation by comparing the performance of the dual-stage segmentation algorithm and that of radiologist’s outline for the task of distinguishing corresponding and non-corresponding image pairs [9]. For 5 of the 18 features, manual segmentation yielded statistically significant higher AUC values than computer segmentation (overall significant level $\alpha^T=0.05$). The subset selected from the feature-based correspondence scores based on manually-segmented lesions included distance, equivalent diameter and gradient texture, which yielded an AUC of 0.89 ± 0.02 . We failed to show a statistically significant difference between the overall performance of manual segmentation and that of computer segmentation ($p=0.35$). A full description of the CFA methodology and its application to CC versus ML views are in reference [9], which is attached as Appendix B.

Furthermore, we extended the application of CFA to CC versus MLO views [10]. We constructed 104 corresponding image pairs and 95 non-corresponding pairs. The distance was also the best individual feature with AUC of 0.78 ± 0.03 . The selected feature subset, including distance, ROI-based energy and ROI-based homogeneity, yielded an AUC of 0.88 ± 0.02 . This improvement was statistically significant ($p < 0.001$). Although most of the selected mathematical descriptors were different from those based on CC versus ML views, they did represent the same physical characteristic, i.e. texture. From the entire FFDM database, we constructed a dataset of lesions with CC, MLO and ML views, and obtained 83 corresponding pairs and 66 non-corresponding pairs. The leave-one-out (by physical lesion) was performed on the paired lesions only. The proposed CFA method yielded an AUC of 0.87 ± 0.02 for CC versus ML views, and 0.90 ± 0.02 for CC versus MLO views. The difference was not statistically significant ($p=0.49$). The results showed that CFA was robust across two different view pairs (CC versus ML and CC versus MLO). This work has been reported in the 9th International Workshop on Digital Mammography (IWDM), please refer to Appendix C for more details.

4. Multimodality breast cancer classification with mammography and DCE-MRI

In order to evaluate the roles of corresponding lesions and their features in breast CAD, we investigated the multimodality breast cancer classification with mammography [8] and DCE-MR images [11]. In this pilot study [12], we used a FFDM database including 321 lesions (167 malignant and 154 benign) and a DCE-MRI database including 181 lesions (97 malignant and 84 benign). From these two databases, we constructed a multimodality dataset of 51 lesions (29 malignant and 22 benign). Mammograms and DCE-MR images are available for these lesions.

For each lesion on each modality, computer automatically segmented the mass lesions and extracted a set of features. Linear stepwise feature selection was firstly performed on single modalities, yielding one feature subset for each modality. Then, these selected features served as the input to another feature selection procedure when extracting useful information from both modalities. The selected features were merged by a Linear Discriminant Analysis (LDA) into a discriminant score. ROC analysis was used to evaluate the performance of each selected feature subset in the task of distinguishing between malignant and benign lesions.

With leave-one-out (by physical lesion) evaluation on the multimodality dataset [12], the mammography-only features yielded an AUC of 0.62 and the DCE-MRI-only features yielded an AUC of 0.90. The combination of these two modalities, which included a spiculation feature from mammography and a kinetic feature from DCE-MRI, yielded an AUC of 0.94. The improvement of combining multi-modality information was statistically significant as compared to the use of mammography only ($p=10^{-4}$). However, we failed to show statistically significant improvement with the multi-modality features as compared to DCE-MRI, mostly due to the limited multi-modality dataset ($p=0.22$).

In the previous studies [8][11], spiculation and kinetic features have been justified as the best features when distinguishing malignant and benign lesions for mammography and DCE-MRI, respectively. Our feature selection method correctly captured these two features when combining information from different modalities. The results showed that combining information from multiple modalities performed better than the single modality in the task of distinguishing between malignant and benign lesions. This work has been submitted to SPIE Medical Imaging Conference, 2009. Please refer to Appendix D for more details. .

KEY RESEARCH ACCOMPLISHMENTS

- Expanded the multi-modality database, which includes full-field digital mammograms, breast ultrasound images and breast MR images.
- Evaluated the proposed dual-stage segmentation method for the task of assessing the likelihood of malignancy of a mass lesion on FFDM images, which yielded improved classification performance over that with region-growing method.
- Developed a computerized correlative feature analysis (CFA) framework to identify the correspondence between lesions imaged in different images. The two-step classification scheme not only effectively utilizes the information regarding correlation between feature pairs, but also efficiently combines multiple classifiers into a final decision.
- Evaluated the proposed correlative feature analysis on two sets of pair-wise mammographic views, i.e. CC versus ML and CC versus MLO. The results show that the proposed correlative feature analysis is effective and robust across different view pairs.
- Conducted a pilot study on computerized diagnosis of breast lesions with mammography and DCE-MRI. The results showed that combining information from multiple modalities performed better than the single modality in the task of distinguishing between malignant and benign lesions.

REPORTABLE OUTCOMES

Peer-reviewed Journal Papers

- **Y. Yuan**, M. L. Giger, H. Li, K. Suzuki and C. Sennett, “A dual-stage method for lesion segmentation on digital mammograms”, *Med. Phys.*, vol. 34, pp. 4180-4193, 2007.
- **Y. Yuan**, M. L. Giger, H. Li and C. Sennett, “Correlative feature analysis on FFDM”, *Med. Phys.*, vol. 35, pp. 5490-5500, 2008.
- H. Li, M. L. Giger, **Y. Yuan**, W. Chen, K. Horsch, L. Lan, A. R. Jamieson, C. A. Sennett and S. A. Jansen, “Evaluation of computer-aided diagnosis on a large clinical full-field digital mammographic dataset,” *Acad. Radiol.*, vol. 15, pp. 1437-1445, 2008.

Conference Proceeding Papers

- **Y. Yuan**, M. L. Giger, H. Li, L. Lan and C. Sennett, “Identifying corresponding lesions from CC and MLO views via correlative feature analysis,” IWDM 2008, LNCS 5116, 323-328, 2008.
- H. Li, M. L. Giger, **Y. Yuan**, L. Lan and C. Sennett, “Performance of CADx on a large clinical database of FFDM images,” IWDM 2008, LNCS 5116, 510-514, 2008.
- **Y. Yuan**, M. L. Giger, H. Li and C. Sennett, “Correlative feature analysis of FFDM images,” Proc. SPIE, 6915, 69151L, 2008.

Conference Presentations and Abstracts

- **Y. Yuan**, M. L. Giger, H. Li, L. Lan and C. Sennett, “Comparison of image segmentation methods on classification performance of FFDM CAD,” American Association of Physicists in Medicine, Houston, Texas, 2008.
- **Y. Yuan**, M. L. Giger, H. Li and C. Sennett, “Breast lesion classification using mammography and DCE-MRI”, Proc. SPIE, 7260, 72600O, 2009.

Honors and Awards

- Women’s Board Travel Awards in the Division of the Biological Sciences, The University of Chicago, 2008

CONCLUSIONS

During the period from 1 September 2007 through 31 August 2008, we have expanded our multimodality database including full-field digital mammograms, breast ultrasound images and breast DCE-MRI images. We further evaluated the dual-stage segmentation method for the task of assessing the likelihood of malignancy of a mass lesion on FFDM images, which yielded improved classification performance over that with region-growing method. We have developed a computerized correlative feature analysis framework to identify the correspondence between lesions imaged in different images, and evaluated its performance on two sets of pair-wise mammographic views (CC vs. ML and CC vs. MLO). The results showed that the proposed method is effective and robust across different view pairs. Furthermore, we conducted a pilot investigation on the roles of corresponding lesions and their features in computer-aided diagnosis using mammography and DCE-MRI. The results showed that combining information from multiple modalities performed better than the single modality in the task of distinguishing between malignant and benign lesions.

Overall, we have achieved the goals for the second year and laid down a solid foundation for the research in the next year. For the third year of this grant, our efforts will focus on developing a mutual information based feature selection method and comparing with the stepwise feature selection and genetic algorithm-based methods. Moreover, we will apply the proposed correlative feature analysis to identify the correspondence of lesions from multimodality images, such as mammography and DCE-MRI. At last, we will investigate methods for integrating information from different modalities and evaluate the contribution of correlative feature analysis to computer-aided diagnosis.

REFERENCES

- [1] S. H Heywang-Kobrunner, D. D Dershaw, and I. Schreer, *Diagnostic breast imaging: Mammography, sonography, magnetic resonance imaging, and interventional procedures*, Thieme Medical Publishers, 2nd Edition, 2001.
- [2] K. Drukker, K. Horsch, and M. L. Giger, "Multimodality computerized diagnosis of breast lesions using mammography and sonography", *Acad. Radiol.*, vol.12, 970-979, 2005.
- [3] J. L. Jesneck, J. Y. Lo, and J. A. Baker, "Breast mass lesions: computer-aided diagnosis methods with mammographic and sonographic descriptors," *Radiology*, vol. 244, pp. 390-398, 2007.
- [4] Y. Yuan, M. L. Giger, H. Li, K. Suzuki and C. Sennett, "A dual-stage method for lesion segmentation on digital mammograms", *Med. Phys.*, vol. 34, pp. 4180-4193, 2007.
- [5] Y. Yuan, M. L. Giger, H. Li, L. Lan, and C. Sennett, "Comparison of image segmentation methods on classification performance of FFDM CAD", presented at AAPM annual meeting, 2008
- [6] C. M. Bishop, *Neural networks for pattern recognition*. Oxford, UK: Oxford university, 1995.
- [7] C. E. Metz, "ROC methodology in radiologic imaging," *Invest. Radiol.* Vol. 21, pp. 720-733, 1986.
- [8] Z. Huo, M. L. Giger, C. J. Vyborny, U. Bick and P. Lu, "Analysis of spiculation in the computerized classification of mammographic masses," *Med. Phys.*, vol. 22, pp. 1569-1579, 1995.
- [9] Y. Yuan, M. L. Giger, H. Li and C. Sennett, "Correlative feature analysis on FFDM", *Med. Phys.*, vol. 35, pp. 5490-5500, 2008
- [10] Y. Yuan, M. L. Giger, H. Li, L. Lan and C. Sennett, "Identifying corresponding lesions from CC and MLO views via correlative feature analysis," *IWDM 2008, LNCS 5116*, 323-328, 2008.
- [11] W. Chen, M. L. Giger, U. Bick, and G. M. Newstead, "Automatic identification and classification of characteristic kinetic curves of breast lesions on DCE-MRI," *Med. Phys.*, vol. 33, pp. 2878-2887, 2006.
- [12] Y. Yuan, M. L. Giger, H. Li and C. Sennett, "Breast lesion classification using mammography and DCE-MRI", *Proc. SPIE*, 7260, 72600O, 2009.

APPENDICES

- **Appendix A:** Y. Yuan, M. L. Giger, H. Li, L. Lan and C. Sennett, “Comparison of image segmentation methods on classification performance of FFDM CAD”, presented at AAPM annual meeting, 2008
- **Appendix B:** Y. Yuan, M. L. Giger, H. Li and C. Sennett, “Correlative feature analysis on FFDM”, *Med. Phys.*, vol. 35, pp. 5490-5500, 2008
- **Appendix C:** Y. Yuan, M. L. Giger, H. Li, L. Lan and C. Sennett, “Identifying corresponding lesions from CC and MLO views via correlative feature analysis,” *IWDM 2008, LNCS 5116*, 323-328, 2008.
- **Appendix D:** Y. Yuan, M. L. Giger, H. Li and C. Sennett, “Breast lesion classification using mammography and DCE-MRI”, *Proc. SPIE*, 7260, 72600O, 2009.

Comparison of image segmentation methods on classification performance of FFDM CAD

Section I: Segmentation methods

The classification performance of two segmentation methods were investigated and compared in this study.

1) Region growing method^[1]

In the region growing method, a two-dimensional background correction and histogram equalization are first applied to the original image data. Gray level thresholding is subsequently performed on the processed image to yield contours. By monitoring the size and shape of the evolving contour with each incremental threshold step, the final lesion contour (i.e., lesion margin), corresponding to an abrupt transition from small size to larger size, and from high circularity to low circularity, is automatically selected.

2) Dual-stage segmentation^[2]

In the dual-stage segmentation method, a radial gradient index (RGI) based segmentation is used to yield an initial contour close to the lesion boundary location in a computationally efficient manner. This initial segmentation also provides a base to identify the effective circumstance of the lesion via an automatic background estimation method. Then a region-based active contour model is utilized to evolve the contour to the lesion boundary. This active contour model relies on an intrinsic property of image segmentation that each segmented region should be as homogeneous and possible for an image formed by two regions. Instead of empirically determined criteria such as fixed iteration times, a dynamic stopping criterion is implemented to terminate the contour evolution when it reaches the lesion boundary.

Section II: Segmentation results

The performance of segmentation was initially evaluated by comparing the computer segmentation with manual outlines delineated by an expert breast radiologist. Figure 1 shows a malignant example of lesion segmentation, which indicates that the dual-stage

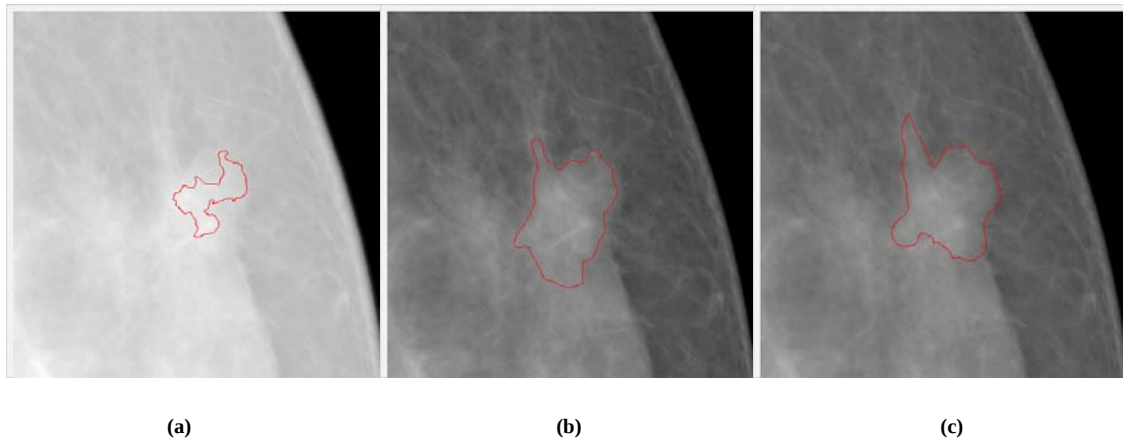

Fig. 1 A malignant example of lesion segmentation via different methods: (a) region growing, (b) dual-stage method, and (c) radiologist's outline

Comparison of image segmentation methods on classification performance of FFDM CAD

method visually demonstrates a much closer agreement with the radiologist's outline of the lesion.

Section III: Classification performance

The database included 146 malignant and 134 benign lesions, and 15 features were automatically extracted to quantify the characteristics of speculation, margin, contrast, shape and texture. By stepwise feature selection with Wilks lambda criterion, three features, including normalized radial gradient (NRG) of ROI, NRG of lesion and gradient texture, were selected from 15 features^[1] being extracted from the lesions segmented by the dual-stage method, which yielded an AUC of 0.78. Margin sharpness, gradient texture, two lesion margin spiculation features and the average gray level were selected for region growing method, yielding an AUC of 0.72. The difference is statistically significant. Figure 2 shows the ROC curves resulting from evaluation of these two groups of features.

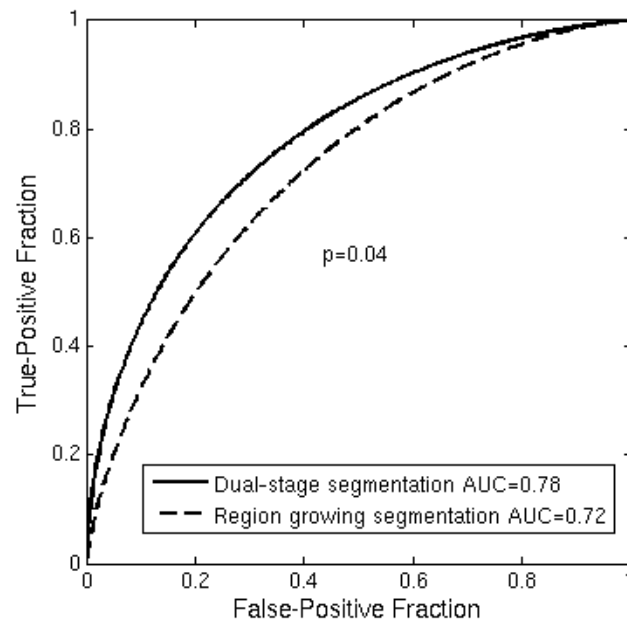

Fig.2 ROC curves of leave-one-out by lesion for the feature subset from the dual-stage segmentation method (solid line) and the feature subset from the region growing method (dash line).

Section IV: References

- [1] Z. Huo, M. L. Giger, C. J. Vyborny, U. Bick and P. Lu, "Analysis of spiculation in the computerized classification of mammographic masses," *Med. Phys.* 22, pp. 1569-1579, 1995.
- [2] Y. Yuan, M. L. Giger, H. Li, K. Suzuki, and C. Sennett, "A dual-stage method for lesion segmentation on digital mammograms," *Med. Phys.* 34, pp. 4180-4193, 2007.
- [3] C. E. Metz, B. A. Herman, and J. Shen, "Maximum likelihood estimation of receiver operating characteristic ROC curves from continuously-distributed data," *Stat. Med.* 17, pp. 1033-1053, 1998.

Correlative feature analysis on FFDM

Yading Yuan,^{a)} Maryellen L. Giger, Hui Li, and Charlene Sennett

Department of Radiology, Committee on Medical Physics, The University of Chicago, 5841 South Maryland Avenue, MC 2026 Chicago, Illinois 60637

(Received 18 April 2008; revised 9 September 2008; accepted for publication 1 October 2008; published 13 November 2008)

Identifying the corresponding images of a lesion in different views is an essential step in improving the diagnostic ability of both radiologists and computer-aided diagnosis (CAD) systems. Because of the nonrigidity of the breasts and the 2D projective property of mammograms, this task is not trivial. In this pilot study, we present a computerized framework that differentiates between corresponding images of the same lesion in different views and noncorresponding images, i.e., images of different lesions. A dual-stage segmentation method, which employs an initial radial gradient index (RGI) based segmentation and an active contour model, is applied to extract mass lesions from the surrounding parenchyma. Then various lesion features are automatically extracted from each of the two views of each lesion to quantify the characteristics of density, size, texture and the neighborhood of the lesion, as well as its distance to the nipple. A two-step scheme is employed to estimate the probability that the two lesion images from different mammographic views are of the same physical lesion. In the first step, a correspondence metric for each pairwise feature is estimated by a Bayesian artificial neural network (BANN). Then, these pairwise correspondence metrics are combined using another BANN to yield an overall probability of correspondence. Receiver operating characteristic (ROC) analysis was used to evaluate the performance of the individual features and the selected feature subset in the task of distinguishing corresponding pairs from noncorresponding pairs. Using a FFDM database with 123 corresponding image pairs and 82 noncorresponding pairs, the *distance* feature yielded an area under the ROC curve (AUC) of 0.81 ± 0.02 with leave-one-out (by physical lesion) evaluation, and the feature metric subset, which included *distance*, *gradient texture*, and ROI-based *correlation*, yielded an AUC of 0.87 ± 0.02 . The improvement by using multiple feature metrics was statistically significant compared to single feature performance. © 2008 American Association of Physicists in Medicine. [DOI: [10.1118/1.3005641](https://doi.org/10.1118/1.3005641)]

Key words: computer-aided diagnosis, full-field digital mammography, correlative feature analysis, lesion segmentation, feature selection

I. INTRODUCTION

Breast cancer is a leading cause of mortality in American women, with an estimated 182 460 new cancer cases and 40 480 deaths in the United States in 2008.¹ Nevertheless, between the years 1990 to 2003, there has been a steady decrease in the annual death rate due to female breast cancer.² This decrease largely reflects improvements in early detection and treatment. Currently, x-ray mammography is the most prevalent imaging procedure for the early detection of breast cancer.³

During mammographic screening, multiple projection views, such as craniocaudal (CC), mediolateral oblique (MLO), and mediolateral (ML) views, are usually obtained. Researchers have analyzed images from these different views to increase the performance of computer-aided detection. Paquerault *et al.*⁴ developed a two-view matching method that computes a correspondence score for each possible region pair in CC and MLO views, and merged it with a single-view detection score to improve lesion detectability. To reduce the number of false positive detections, Zheng *et al.*⁵ identified a matching strip of interest on the ipsilateral view based on the projected distance to the nipple and searched for a region within the strip and paired it with the

original region. Engeland *et al.*⁶ built a cascaded multiple-classifier system, in which the last stage computes suspiciousness of an initially detected region conditional on the existence and similarity of a linked candidate region in the other view.

It has also been well recognized that multiple views can improve the diagnosis of breast cancer in the computerized analysis of mammograms,^{7–10} since different projections provide complementary information about the same physical lesion. To merge information from images of different views, an essential step is to verify that these images actually represent the same physical lesion.

We present a dual-stage correlative feature analysis (CFA) method to address the task of classifying corresponding images of lesions as seen in different views. In this method, mass lesions are initially segmented automatically from the surrounding parenchyma. Then various features, including distance, morphological, and textural features, are extracted from the mass lesion on each of the two views. For a given pair of images, one from each view, each pair of computer-extracted features is merged through a Bayesian artificial neural network (BANN) to obtain correspondence metrics. The correspondence metrics are then merged with a second

BANN to yield an estimate of the probability that the two lesions on different mammographic images are of the same physical lesion. This CFA method is different from conventional image registration methods in the following two aspects: (1) The task of image registration is to align two images known to represent the same object, while CFA is to assess the probability that the given two images represent the same object. (2) The key point of image registration is to determine a geometrical transformation that minimizes some cost functions defined by intensities, contours, and mutual information,^{11–13} in which various geometrical landmarks, such as control points and inherent image landmarks (nipple, curves, regions and breast skin),^{14–16} are identified and matched. The proposed CFA technique is feature based, which is motivated by the studies on fusion of two-view information for computer-aided detection,^{4–6} as well as our prior research on the task of automated classification of breast lesions, i.e., in the determination of benign and malignant breast lesions based on computer-extracted features.^{17,18}

Differing from the studies on computer-aided detection, however, our purpose is to identify the corresponding lesions from different views, and ultimately improve the performance of computer-aided diagnosis. Therefore, the noncorresponding pairs in our study will be lesion-lesion pairs, as compared to the lesion-parenchyma or parenchyma-parenchyma noncorresponding pairs in lesion detection task. In a correspondence study between two mammographic views for the lesion diagnosis task, Gupta *et al.*¹⁹ investigated the correlation between corresponding texture features from two different views, and suggested that one could include features from an additional view only if they were less correlated with features from the existing view, i.e., providing more complementary information. Our study, however, does not discuss methods to merge information from different views, but rather focuses on classifying the correspondence between lesions instead.

II. MATERIALS AND METHODS

The main aspect of the proposed correlative feature analysis includes automatic lesion segmentation, computerized feature extraction, feature selection, and an estimation of the probability that two given images represent the same physical lesion. Figure 1 shows the schematic diagram of the proposed method.

II.A. Database

The full-field digital mammography (FFDM) database in our study consists of 135 biopsyproven mass lesions acquired at the University of Chicago Hospitals, in which lesions were collected under an approved institutional review board (IRB) protocol. Of the 135 lesions, 67 are benign with 123 mammograms and 68 are malignant with 139 mammograms. All the images were obtained from GE Senographe 2000D systems (GE Medical Systems Milwaukee, WI) with a spatial resolution of $100 \times 100 \mu\text{m}^2$ in image plane. The masses were identified and outlined by an expert breast radiologist based on visual criterion and biopsy-proven reports.

Based on the correspondence of lesions identified by the radiologist, we constructed 123 corresponding pairs and 82 noncorresponding pairs. Each pair consists of a CC view and a ML view. Figure 2 shows an example case with multiple lesions seen on mammograms in CC and ML views. Considering the most realistic scenario of lesion mismatch in clinical practice, the noncorresponding pairs were constructed from cases of the same patients but different physical lesions. Since in our database only 28 patients had two or more lesions in the same breast, the noncorresponding dataset, which includes all possible lesion combinations from the different views, is limited. Table I lists the detailed information regarding the corresponding and noncorresponding datasets.

II.B. Lesion segmentation

In our study, a dual-stage method,²⁰ on which we have already reported, was employed to automatically extract lesions from the normal breast tissue. In this method, a radial gradient index (RGI) based segmentation²¹ is used to yield an initial contour in a computationally efficient manner. This initial segmentation also provides a base to identify the effective circumstance of the lesion via an automatic background estimation method. Then a region-based active contour model^{22,23} is utilized to evolve the contour further to the lesion margin. The active contour model relies on an intrinsic property of image segmentation in that each segmented region (i.e., the lesion region and the parenchymal background region) should be as homogeneous as possible. Thus, the contour evolution tries to minimize the following energy function:

$$\begin{aligned}
 E(c_1, c_2, C) = & \mu \cdot \text{Length}(C) + \nu \cdot \frac{1}{2} \int_{\Omega} (1 - \|\nabla \phi_l\|)^2 dx dy \\
 & + \lambda_1 \cdot \int_{\text{inside}(C)} |f_0(x, y) - c_1|^2 dx dy \\
 & + \lambda_2 \cdot \int_{\text{outside}(C)} |f_0(x, y) - c_2|^2 dx dy, \quad (1)
 \end{aligned}$$

where $\mu \geq 0$, $\nu \geq 0$, $\lambda_1, \lambda_2 > 0$ are fixed weight parameters, C is the evolving contour, and $\text{Length}(C)$ is a regularizing term that prevents the final contour from converging to a small area due to noise. Ω represents the entire image space and $\int_{\Omega} (1 - \|\nabla \phi_l\|)^2 dx dy$ is an additional regularizing term that provides a smoother contour and pushes the contour closer to the lesion margin with less iterations. c_1 and c_2 are mean values inside and outside of C , respectively. The minimization of this energy function can be achieved by level set theory²⁴ and Calculus of Variations, in which the two-dimensional evolving contour C is represented implicitly as the zero level set of a three-dimensional function $\phi(x, y)$, i.e., $C = \{(x, y) \in \Omega : \phi(x, y) = 0\}$. Instead of empirically determined criteria such as fixed iteration times, a dynamic stopping criterion is implemented to automatically terminate the contour evolution when it reaches the lesion boundary.

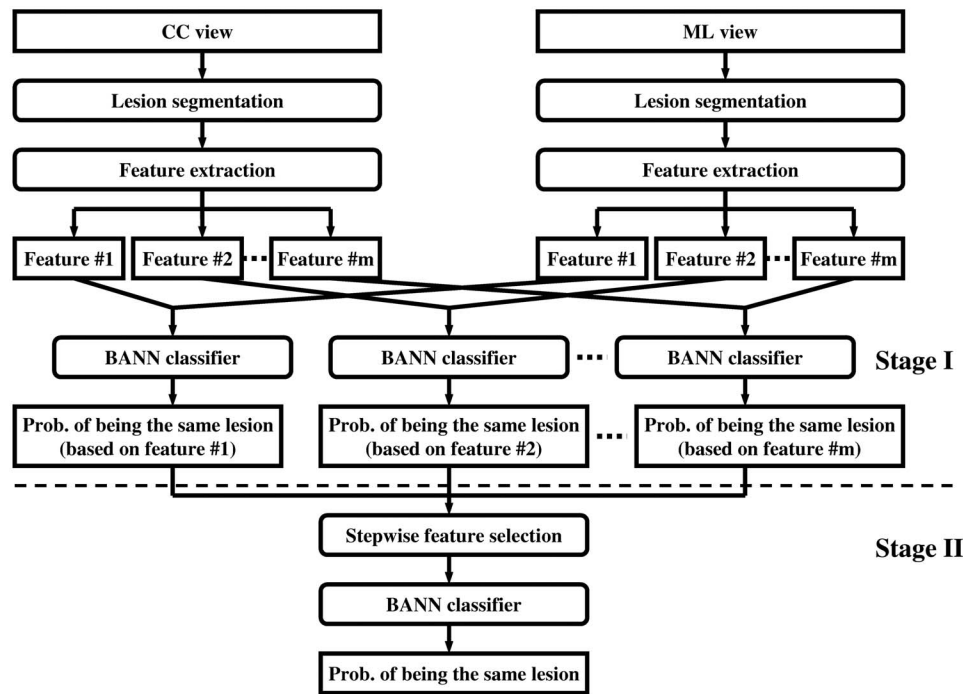

FIG. 1. Schematic diagram of the proposed correlative feature analysis.

II.C. Computerized feature extraction

In this study, our primary interest is to investigate the potential usefulness of various computer-extracted features in the task of differentiating corresponding image pairs from noncorresponding ones. Features in this study are grouped into three categories: (I) margin and density features, (II) texture features based on gray-level co-occurrence matrix (GLCM), and (III) a distance feature. The features in the first two categories have been described in detail elsewhere^{25–27} and are only summarized here.

II.C.1. Margin and density features

Margin and density of a mass are two important properties used by radiologists when assessing the probability of malignancy of mass lesions. The margin of a mass can be characterized by its sharpness and spiculation. The *margin sharpness* is calculated as the average of the gradient magnitude along the margin of the mass.²⁵ The *margin spiculation* is measured by the full width at half maximum (FWHM) of the normalized edge-gradient distribution calculated for a neighborhood of the mass with respect to the radial direction, and by the normalized radial gradient (NRG).²⁵ Three features were extracted to characterize different aspects of the density of a lesion. *Gradient texture* is the standard deviation of the gradient within a mass lesion. *Average gray value* is obtained by averaging the gray level values of each pixel within the segmented region of mass lesion, and *contrast* measures the difference between the average gray level of the segmented region and that of the surrounding parenchyma. Furthermore, an *equivalent diameter* feature was also used in this study, which is defined as the diameter of a circle yielding the same area as the segmented lesion.

II.C.2. Texture features

The calculation of texture features in our study is based on the gray-level co-occurrence matrix (GLCM).^{4,19,26,27} For an image with G gray levels, the corresponding GLCM is of size $G \times G$, where each element of the matrix is the joint probability ($p_{r,\theta}(i,j)$) of the occurrence of gray levels i and j in two paired pixels with an offset of r (pixels) along the direction θ in the image.

Fourteen texture features were extracted from the GLCM matrix, including *contrast*, *correlation*, *difference entropy*, *difference variance*, *energy*, *entropy*, *homogeneity*, *maximum correlation coefficient*, *sum average*, *sum entropy*, *sum variance*, *variance*, and two *information measures of correlation*. These features quantify different characteristics of a lesion, such as homogeneity, gray-level dependence, brightness, variation, and randomness.

In our study, texture features were extracted from the lesion and the associated region of interest (ROI). A ROI includes a lesion and its surrounding neighborhood, which was determined by an automatic estimation method developed in our prior study.²⁰ Here, an effective neighborhood is defined as the set of pixels within a distance d (pixels) from the circumscribed rectangle of the segmented lesion, as shown in Fig. 3. It should be noted that this neighborhood estimation is similar to that used earlier in the lesion segmentation, however, here the ROI is centered to the edge of the segmented lesion. Furthermore, a two-dimensional linear background trend correction was employed after the ROI extraction to eliminate the low-frequency background variations in the mammographic region.²⁰

For each region, four GLCMs were constructed along four different directions of 0° , 45° , 90° , and 135° , and a

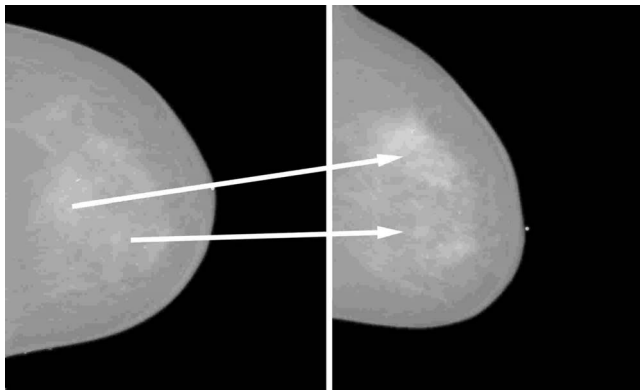

FIG. 2. An example of two lesions in the same breast as seen in CC view (left) and ML view (right). The arrow indicates the correspondence of the same physical lesion in different views.

nondirectional GLCM was obtained by summing all the directional GLCMs. Texture features were computed from each nondirectional GLCM, resulting in a total of 28 texture features. To avoid sparse GLCMs for smaller ROIs, the gray level range of all the image data was scaled down to 6 bits, resulting in GLCMs of size 64×64 . The offset r was empirically determined to be 16 (pixels).

II.C.3. Distance feature

In clinical practice, radiologists commonly use the distance from the nipple to the center of a lesion to correlate the lesion in different views.^{4,5} It is generally believed that this distance remains fairly constant. Thus, a distance feature in our study measures the Euclidean distance between the nipple location and the mass center of the lesion. Figure 4 shows the high correlation between the distance features of the same lesions in CC and ML views, with a correlation coefficient of 0.88. For this figure, the nipple locations were manually identified.

In mammographic images, nipple markers are commonly used. These present as bright markers on the mammograms (as shown in Fig. 5), and, thus, an automatic nipple localization scheme was developed to locate those markers. The scheme includes several processing stages. Initially, gray-level thresholding is employed to the entire mammogram to

TABLE I. The number of lesion/image pairs in corresponding and noncorresponding datasets. The noncorresponding pairs were constructed from cases of the same breasts but different physical lesions.

	Corresponding dataset	Noncorresponding dataset
Benign		
Images	112	72
Lesions	56	39
Malignant		
Images	134	64
Lesions	67	19
Mixed		
Images	—	28
Lesions	—	14

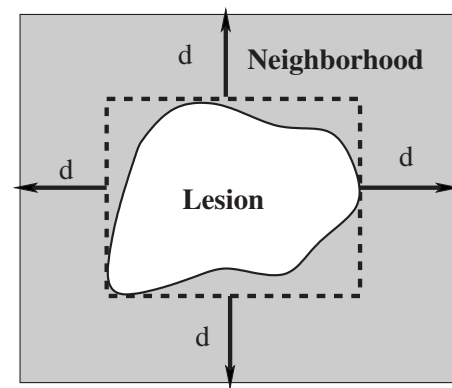

FIG. 3. Lesion neighborhood illustration.

extract the breast region from the air background. Then, another gray-level threshold is applied to the breast region, yielding several nipple marker candidates. The breast skin boundary is obtained by subtracting a morphologically eroded²⁸ breast region from its original region. To reduce the number of falsely identified nipple markers, area and circularity constraints are imposed on each candidate, and those candidates with area within a given range and circularity above a certain threshold are kept for the final step. The area range and circularity threshold were empirically determined with ten randomly selected images in this study. The nipple marker is finally chosen as the one closest to the breast boundary. For those cases in which there is no nipple marker or the marker is neglected erroneously by the above scheme, the nipple location is roughly estimated as the point on the breast skin boundary with the largest distance to the chest wall.

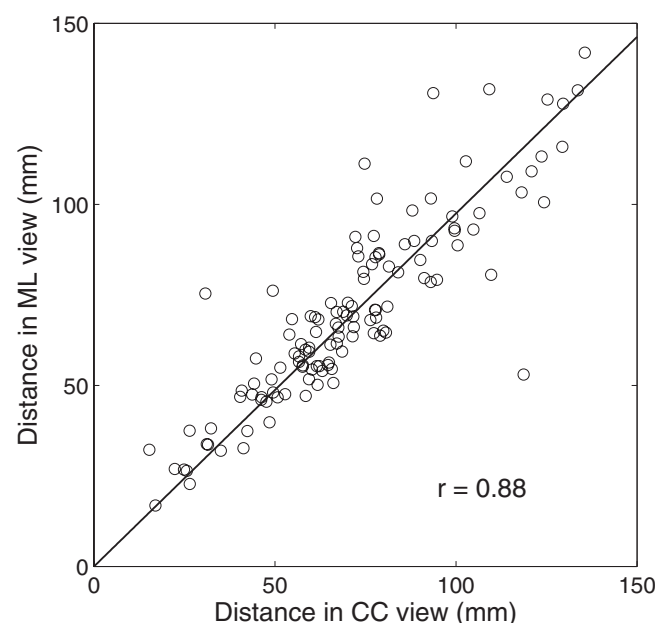

FIG. 4. The correlation between distance features of the same lesions in CC and ML views. The distance feature is defined as the Euclidean distance between the nipple location and the mass center of the lesion. Here, the nipple location is manually identified.

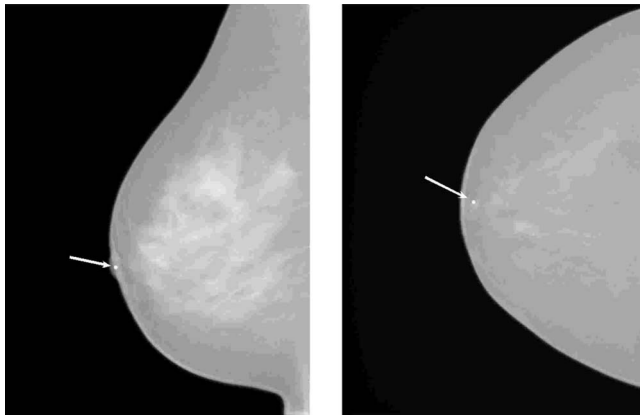

FIG. 5. Two examples of nipple markers. Nipple markers are bright spots close to the breast skin boundary, as indicated by arrows.

II.D. Feature selection and classification

For each pairwise set of features extracted from lesions in different views, a Bayesian Artificial Neural Network (BANN) classifier^{29,30} was employed to merge each feature pair into a correspondence metric, which is an estimate of the probability that the two lesion images are of the same physical lesion, i.e., stage I as shown in Fig. 1. For example, Fig. 6(a) shows the distributions of three features (*distance*, *diameter*, and *texture*) generated from breast lesions taken in different views for corresponding and noncorresponding datasets. The histograms in Fig. 6(b) demonstrate, for the corresponding and noncorresponding datasets, the distribution of these correspondence metrics output from the first BANN.

Linear stepwise feature selection³¹ with Wilks lambda criterion was employed on all feature-based correspondence metrics to select a subset of metrics for the final task of distinguishing corresponding pairs from noncorresponding ones. Note that instead of using lesion features directly, the *correspondence metrics* obtained from the first BANNs are used as inputs in the feature selection. BANNs were then retrained with the selected *correspondence metrics* to yield an overall estimate of probability of correspondence, i.e., the second BANN stage as shown in Fig. 1.

II.E. Evaluation

Receiver operating characteristic (ROC) analysis^{32,33} was used to assess the performance of the individual feature-based correspondence metrics and the overall performance in the task of distinguishing corresponding image pairs from noncorresponding ones. The area under the maximum likelihood-estimated binormal ROC curve (AUC) was used as an index of performance. ROCKIT software (version 1.1 b, available at http://xray.bsd.uchicago.edu/krl/KRL_R0C/software_index6.htm)³⁴ was used to determine the *p* value of the difference between two AUC values, and the Holm *t* test³⁵ for multiple tests of significance was employed to

evaluate the statistical significance. Leave-one-out by lesion analysis was used in all performance evaluations. This method removes all images of a lesion while training with all other images. The trained classifier is then run on the images of the lesion removed. In the case of correspondence analysis, images of all pairs, both corresponding and noncorresponding pairs, are removed in the training to eliminate bias.

III. RESULTS

III.A. Segmentation

Figure 7 shows two examples of lesion segmentation using the dual-stage segmentation method. A measure of area overlap ratio (AOR) was used to quantitatively evaluate the segmentation performance, which is defined as the intersection of human outline and computer segmentation over the union of them. At the overlap threshold of 0.4, 81% of the images are correctly segmented.

III.B. Nipple localization method

Figure 8 shows the correlation between distance features calculated with manually identified nipples and those calculated with computer-identified nipples. These two distance features are highly correlated with correlation coefficient of 0.996 ($p\text{-value} < 10^{-4}$). Both of these two distance features have an AUC value of 0.81 ± 0.02 in the task of distinguishing between corresponding and noncorresponding image pairs.

III.C. Performance of single-feature correspondence metrics

We calculated the correlation coefficient *r* for the corresponding dataset, the *r'* for the noncorresponding datasets, and their associated *p-value* for features extracted from two view images. Table II shows the results for features with $r \geq 0.5$. It also shows the AUC values and the associated standard errors (se) representing the performance of the correspondence metrics of these individual features in the task of differentiating the corresponding lesion pairs from noncorresponding ones, with the lesions automatically delineated by the segmentation algorithm. The results show that all three categories have potential for the classification task. The results also show that the performance of pairwise image classification as learned by a BANN is determined by both the correlation of corresponding pairs and that of noncorresponding pairs.

We also investigated the effect of lesion segmentation on the performance of each individual feature-based correspondence metric. Table III shows the AUC values and the associated standard error (se) of the 18 features extracted from lesions delineated by a radiologist and by the dual-stage segmentation algorithm, respectively. Also shown are the 95% confidence intervals (C. I.) of the difference of AUCs obtained from radiologist-outlined lesions (AUC_R) and the computer-segmented lesions (AUC_C), i.e., $\Delta AUC = AUC_R - AUC_C$. For 5 of the 18 features, manual segmentation yielded statistically significant higher AUC values than com-

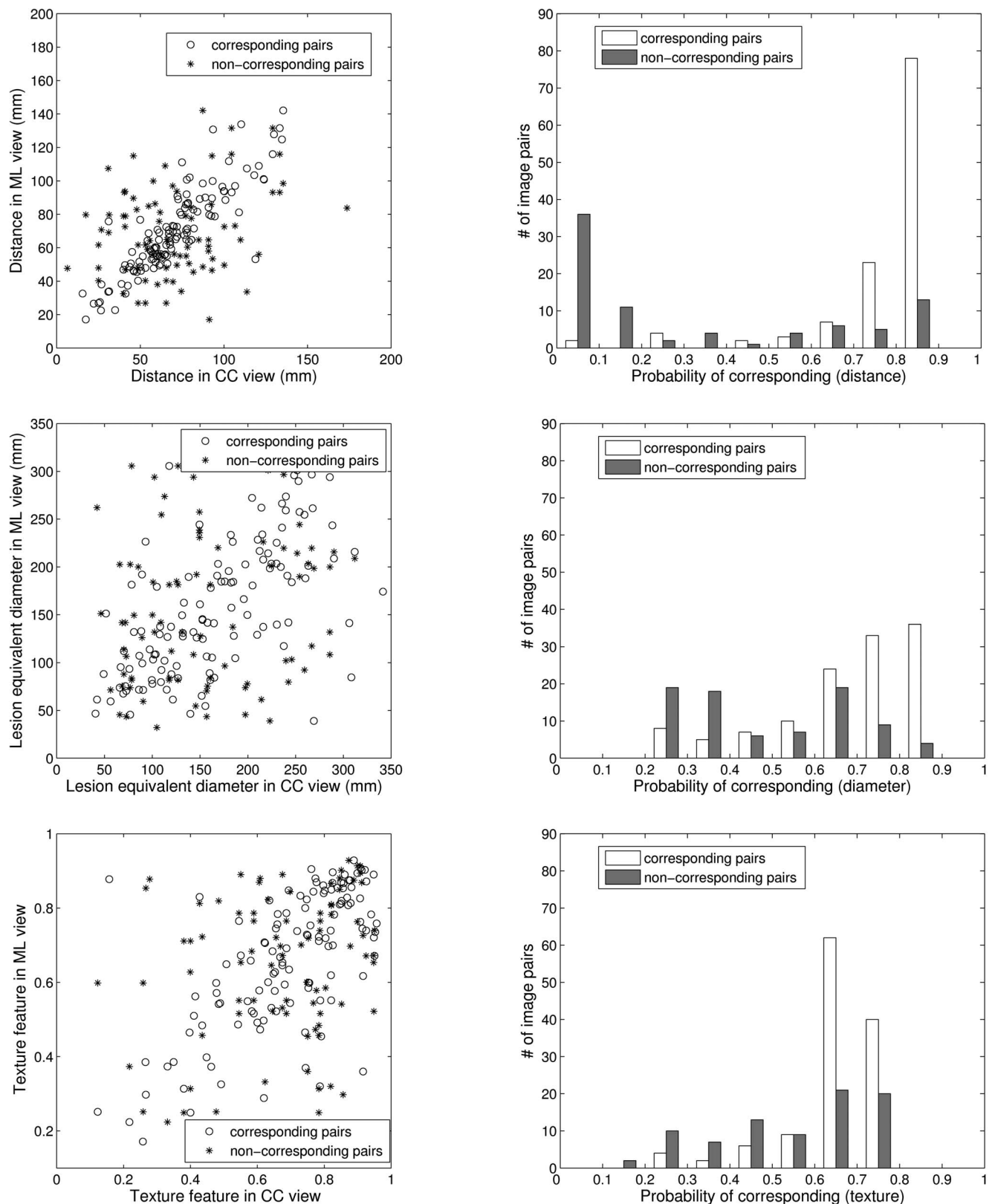

FIG. 6. (a) The scatter plots of three features (distance, diameter, and texture) generated from lesions seen on CC and ML views. (b) The distribution of the output correspondence metrics of these features obtained from the first BANN stage.

puter segmentation (overall significant level $\alpha^T=0.05$),³⁵ and we failed to show significant differences between manual segmentation and computer segmentation for the remaining features.

III.D. Multiple features performance

Two sets of individual feature-based correspondence metrics were selected by stepwise feature selection³¹—one set

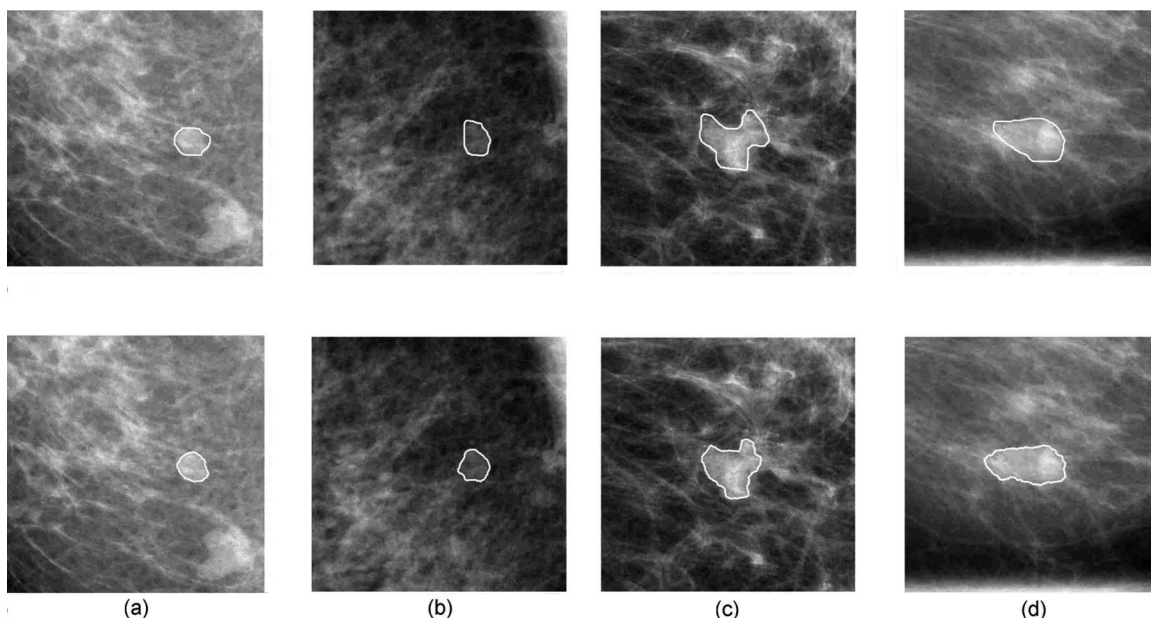

FIG. 7. Segmentation results for a benign lesion and a malignant lesion. The solid lines in the upper four images depict the lesion margin as outlined by a radiologist, and the solid lines in the bottom four images are segmentation results from our previously-reported automatic dual-stage method (Ref. 20). (a) CC view of a benign lesion, (b) the corresponding ML view of the benign lesion, (c) CC view of a malignant lesion, and (d) the corresponding ML view of the malignant lesion.

for each of the two segmentation methods, as shown on Table IV. The subset selected from the feature-based correspondence metrics based on manually segmented lesions included *distance* ($F_{III,1}$), *equivalent diameter* ($F_{I,3}$), and *gradient texture* ($F_{I,1}$). The subset selected from computer-segmented lesions included *distance* ($F_{III,1}$), ROI-based *correlation* ($F_{II,6}$), and *gradient texture* ($F_{I,1}$). The leave-one-out (by lesion) validation using BANN to merge the selected

correspondence metrics yielded an AUC of 0.89 for manual segmentation and 0.87 for computer segmentation, respectively. We failed to show a statistically significant difference between the performances of these two metric subsets ($p=0.35$). The improvement by using multiple-feature-based correspondence metrics was statistically significant compared to that of single feature-based correspondence metric performance, as shown in Table IV.

Since the *distance* feature performed best among the individual features for differentiating corresponding and non-corresponding image pairs, we evaluated the performance of the proposed correlative feature analysis method with the *distance* feature excluded. Using the remaining 17 features extracted from the computer-segmented lesions, a feature-based correspondence metric subset was obtained by step-wise feature selection, which included *equivalent diameter* ($F_{I,3}$), ROI-based *correlation* ($F_{II,6}$), and ROI-based *sum of variance* ($F_{II,14}$). The leave-out-out (by lesion) validation using BANN yielded an AUC of 0.71 ± 0.03 . The difference as compared to the performance of *distance* feature is statistically significant ($p=0.005$). This result indicates that the *distance* feature is dominant but not sufficient for the overall performance of the proposed method.

IV. DISCUSSION

In this study, we presented a correlative feature analysis framework to assess the probability that a given pair of two mammographic images is of the same physical lesion. Our results demonstrate that this framework has potential to distinguish between corresponding and noncorresponding lesion pairs. It is very important to note that our method is feature based, which employs two BANN classifiers to estimate the

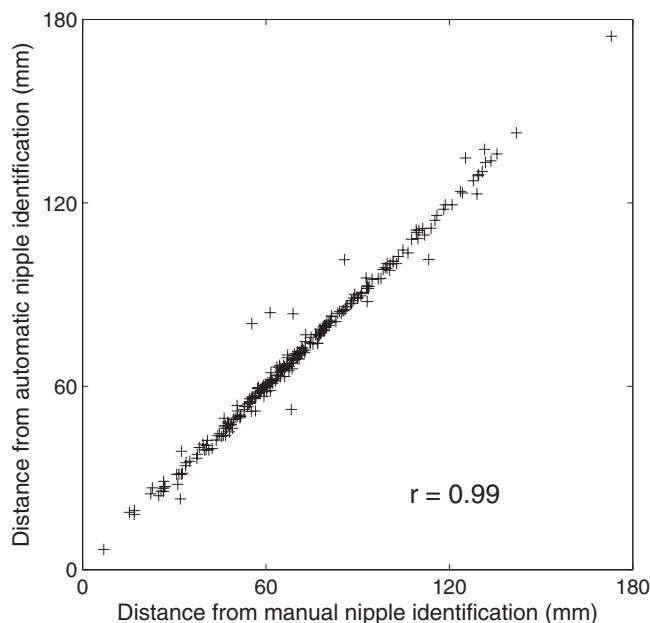

FIG. 8. The correlation between distance features calculated from manually identified nipple locations and those calculated from computer-identified nipple locations.

TABLE II. Performance of the correspondence metrics from computer-extracted lesion features that yielded $r \geq 0.5$ in differentiating corresponding image pairs from noncorresponding ones. r is the correlation coefficient for the corresponding dataset and r' is for the noncorresponding dataset. The value after “ $\pm$ ” is the standard error (se) associated with each AUC.

	Corresponding pairs		Noncorresponding pairs		AUC $\pm$ se
	r	p value	r'	p value	
I. Density and morph. features					
$F_{I,1}$: Gradient texture	0.53	<0.001	0.27	0.01	0.56 ± 0.03
$F_{I,2}$: Average gray level	0.58	<0.001	-0.10	0.39	0.54 ± 0.03
$F_{I,3}$: Equivalent diameter	0.62	<0.001	0.14	0.22	0.66 ± 0.03
II. Texture features					
* Lesion based					
$F_{II,1}$: Correlation	0.56	<0.001	0.13	0.25	0.65 ± 0.03
$F_{II,2}$: Info. corr. 1	0.50	<0.001	0.06	0.61	0.67 ± 0.03
$F_{II,3}$: Info. corr. 2	0.53	<0.001	0.09	0.40	0.67 ± 0.03
$F_{II,4}$: Max. corr.	0.53	<0.001	0.11	0.35	0.66 ± 0.03
** ROI based					
$F_{II,5}$: Contrast	0.58	<0.001	0.16	0.15	0.54 ± 0.03
$F_{II,6}$: Correlation	0.67	<0.001	0.24	0.03	0.56 ± 0.03
$F_{II,7}$: Diff. variance	0.61	<0.001	0.20	0.07	0.53 ± 0.03
$F_{II,8}$: Entropy	0.51	<0.001	0.15	0.17	0.56 ± 0.03
$F_{II,9}$: Info. corr. 1	0.62	<0.001	0.16	0.15	0.61 ± 0.03
$F_{II,10}$: Info. corr. 2	0.62	<0.001	0.14	0.21	0.57 ± 0.03
$F_{II,11}$: Max. corr.	0.61	<0.001	0.11	0.33	0.55 ± 0.03
$F_{II,12}$: Sum. Average	0.63	<0.001	0.27	0.01	0.59 ± 0.03
$F_{II,13}$: Sum. Entropy	0.53	<0.001	0.16	0.15	0.57 ± 0.03
$F_{II,14}$: Sum. Variance	0.61	<0.001	0.41	<0.001	0.50 ± 0.03
III. Distance feature					
$F_{III,1}$: Distance	0.88	<0.001	0.23	0.04	0.81 ± 0.02

TABLE III. Performance of 18 single feature-based correspondence metrics obtained from radiologist-outlined (AUC_R) and computer-segmented (AUC_C) lesions, respectively. The value after “ $\pm$ ” is the standard error (se) associated with each AUC. The two-tailed p -value and 95% C.I. of ΔAUC were calculated by ROCKIT. The “Sig. level” column represents the significance level of individual tests adjusted with Holm t test (overall significant level $\alpha^T=0.05$) and the tests with asterisks (*) indicate significant difference using the adjusted significance level. The features have the same convention as Table II.

Feature	$AUC_R \pm se$	$AUC_C \pm se$	p value	Sig. level	95% C.I. of ΔAUC
$F_{I,1}$	0.65 ± 0.03	0.56 ± 0.03	0.04	0.0045	[0.004, 0.20]
$F_{I,2}$	0.53 ± 0.03	0.54 ± 0.03	0.76	—	[-0.07, 0.05]
$F_{I,3}^*$	0.78 ± 0.03	0.66 ± 0.03	0.001	0.0031	[0.05, 0.19]
$F_{II,1}$	0.71 ± 0.03	0.65 ± 0.03	0.06	—	[-0.01, 0.13]
$F_{II,2}$	0.68 ± 0.03	0.67 ± 0.03	0.66	—	[-0.05, 0.09]
$F_{II,3}$	0.69 ± 0.03	0.67 ± 0.03	0.48	—	[-0.04, 0.09]
$F_{II,4}$	0.70 ± 0.03	0.66 ± 0.03	0.20	—	[-0.02, 0.11]
$F_{II,5}$	0.57 ± 0.03	0.54 ± 0.03	0.30	—	[-0.03, 0.10]
$F_{II,6}$	0.61 ± 0.03	0.56 ± 0.03	0.01	0.0042	[0.01, 0.10]
$F_{II,7}$	0.61 ± 0.03	0.53 ± 0.03	0.009	0.0038	[0.02, 0.15]
$F_{II,8}$	0.58 ± 0.03	0.56 ± 0.03	0.44	—	[-0.03, 0.07]
$F_{II,9}^*$	0.69 ± 0.03	0.61 ± 0.03	0.002	0.0036	[0.03, 0.14]
$F_{II,10}^*$	0.65 ± 0.03	0.57 ± 0.03	4×10^{-4}	0.0029	[0.04, 0.13]
$F_{II,11}^*$	0.66 ± 0.03	0.55 ± 0.03	$<10^{-5}$	0.0028	[0.06, 0.15]
$F_{II,12}$	0.62 ± 0.03	0.59 ± 0.03	0.34	—	[-0.03, 0.09]
$F_{II,13}$	0.58 ± 0.03	0.57 ± 0.03	0.90	—	[-0.05, 0.05]
$F_{II,14}^*$	0.59 ± 0.03	0.50 ± 0.03	0.001	0.0031	[0.05, 0.18]
$F_{III,1}$	0.81 ± 0.02	0.81 ± 0.02	0.73	—	[-0.01, 0.01]

TABLE IV. Performances of the overall correlative feature analysis method using leave-one-out (by lesion) validation, as well as the comparison with the distance feature alone. This table also shows the comparison between the overall performances of merged features obtained from radiologist-outlined and computer-segmented lesions. Same convention as Table III.

Lesion segmentation	Feature set	AUC $\pm$ se		p value	95% C.I. of Δ AUC
Radiologist outlined	$F_{III,1}$	0.81 ± 0.02	}	3×10^{-4}	[0.04, 0.12]
	$F_{III,1}, F_{I,3}, F_{I,1}$	0.89 ± 0.02		0.35	[-0.02, 0.06]
Computer segmented	$F_{III,1}, F_{II,6}, F_{I,1}$	0.87 ± 0.02	}	0.01	[0.01, 0.08]
	$F_{III,1}$	0.81 ± 0.02			

relationships (linear or nonlinear) between computer-extracted features of a lesion in different views. The supervised-learning manner not only makes the relationship flexible to each feature, but also avoids the sophisticated geometrically deformable models and the corresponding computationally demanding optimizations that are used in geometric breast registrations.^{36,37}

In our study, we excluded those features characterizing subtle information of a lesion, such as spiculation, margin sharpness, and normalized radial gradient (NRG). These features have been used in the task of distinguishing between benign and malignant lesions for mammographic images.^{9,25} However, as the lesion details are usually sensitive to positions, it is expected that the associated features are less correlated in different views. Nevertheless, our ultimate aim is to improve the diagnostic performance of CAD systems with multiple images, in which complementary information provided by different images are desired; therefore, those features corresponding to lesion details would be used in the later step of the overall CAD scheme for differentiating between malignant and benign lesions.

In addition, as shown in Table III, improving lesion segmentation can improve the performance of the computer in differentiating corresponding and noncorresponding image pairs. This is expected since more accurate segmentation yields more reliable computer-extracted features with which to characterize the lesion and the two-view correspondence.

A two-stage procedure was employed to address the problem of estimating the probability of correspondence for a pair of lesion images in different views. Stage I deals with the pairwise features and estimates the probability of correspondence based on individual lesion features. Stage II merges the correspondence metrics estimated in stage I from various individual lesion features to yield an overall probability of correspondence. To illustrate the superiority of the proposed two-stage method to a one-stage method that combines the multiple paired features directly, we compared the performances of the two methods with the four features of *distance*, *lesion equivalent diameter*, *lesion-based correlation*, and *lesion-based information correlation*, all of which performed best among the 18 individual features extracted from computer-segmented lesions. The two-stage scheme yielded an AUC of 0.83 while the one-stage scheme yielded an AUC of 0.67, with difference being statistically significant ($p < 10^{-4}$). The inferior performance of the one-stage scheme

can be mainly explained by the fact that a single BANN classifier lacks the ability to deal with features in a pairwise way, thus the information regarding correlation between feature pairs cannot be efficiently utilized.

In order to evaluate how the pathology of lesions affects the performance of the proposed method, the entire dataset was split into benign and malignant subsets, as described in Table I. As noted earlier, the correlation value between pairwise features, and not the feature value itself, plays a crucial role in the task of distinguishing corresponding and noncorresponding image pairs, thus we compared the correlation coefficients between image pairs for benign and malignant lesions, respectively. We failed to observe significant difference for most of features between benign and malignant lesions, as shown in Fig. 9. The results indicate that the pairwise feature analysis may be independent of pathology.

Due to the database size, there are two limitations in this preliminary study. First, the proposed correlative feature analysis was only applied on CC versus ML views, however, pairing other views, such as CC versus MLO and ML versus MLO, is also commonly used in clinical practice. Thus, in further study, we will evaluate the computerized analysis on those view pairs and investigate how the different pairwise views affect the performance of proposed analysis. Second, for noncorresponding pairs, lesions could be with either same pathology (i.e., both malignant or both benign) or different pathology (i.e., one malignant and one benign). Specifically, we are more interested in noncorresponding lesions of different pathology since integrating information from lesions with different pathology would hinder more the performance of CAD systems. However, we regarded the noncorresponding lesion pairs as a whole in this study as there are only 28 image pairs with different pathology. The performance of the proposed analysis on noncorresponding lesion pairs with different pathology, and the mismatching effects on the CAD performance are interesting research questions for our future study.

V. CONCLUSION

In this paper, we have presented a novel two-BANN correlative feature analysis framework to estimate the probability that a given pair of two images is of the same physical lesion. Our investigation indicates that the proposed method is a promising way to distinguish between corresponding and

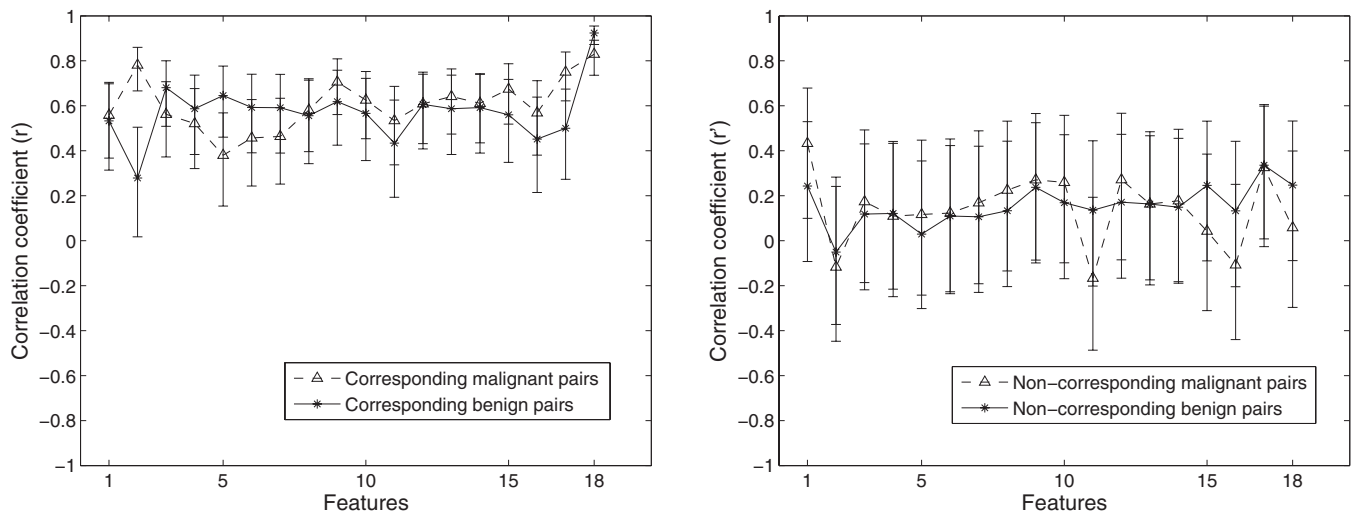

FIG. 9. Correlation coefficients between CC and ML views and associated 95% confidence intervals of the 18 features extracted from benign (solid) and malignant (dash) lesions. All the lesions were segmented via an automatic segmentation algorithm. Left: corresponding image pairs. Right: noncorresponding image pairs.

noncorresponding pairs. With leave-one-out (by lesion) cross validation, the distance-feature-based correspondence metric yielded an AUC of 0.81 and a feature correspondence metric subset, which includes *distance*, *gradient texture*, and ROI-based *correlation*, yielded an AUC of 0.87. The improvement by using multiple feature correspondence metrics was statistically significant compared to single feature metric performance. This method has the potential to be generalized and employed to differentiating corresponding and noncorresponding pairs from multi-modality breast imaging.

ACKNOWLEDGMENTS

This work was supported in part by US Army Breast Cancer Research Program (BCRP) Predoctoral Traineeship Award (W81XWH-06-1-0726), by United States Public Health Service (USPHS) Grant Nos. CA89452 and P50-CA125183, and by Cancer Center Support Grant (5-P30CA14599). MLG is a stockholder in, and receives royalties from, R2 Technology, Inc (Sunnyvale, CA), a Hologic Company. It is the University of Chicago Conflict of Interest Policy that investigators disclose publicly actually or potential significant financial interest which would reasonably appear to be directly and significantly affected by the research activities.

^{a)}Electronic mail: yading@uchicago.edu; Telephone: (773) 834-5101; Fax: (773) 702-0371.

¹A. Jemal, R. Siegel, E. Ward, Y. Hao, J. Xu, T. Murray, and M. J. Thun, "Cancer statistics, 2008," *Ca-Cancer J. Clin.* **58**, 71–96 (2008).

²A. J. Jemal, R. Siegel, E. Ward, T. Murray, J. Xu, and M. J. Thun, "Cancer statistics, 2007," *Ca-Cancer J. Clin.* **57**, 43–66 (2007).

³S. H. Heywang-Kobrunner, D. D. Dershaw, and I. Schreer, *Diagnostic Breast Imaging: Mammography, Sonography, Magnetic Resonance Imaging, and Interventional Procedures*, 2nd ed. (Thieme Medical Publisher, Stuttgart, 2001).

⁴S. Paquerault, N. Petrick, H. P. Chan, B. Sahiner, and M. A. Helvie, "Improvement of computerized mass detection on mammograms: fusion of two-view information," *Med. Phys.* **29**, 238–247 (2002).

⁵B. Zheng, J. K. Leader, G. S. Abrams, A. H. Lu, L. P. Wallace, G. S. Maitz, and D. Gur, "Multiview-based computer-aided detection scheme

for breast masses," *Med. Phys.* **33**, 3135–3143 (2006).

⁶S. van Engeland and N. Karssemeijer, "Combining two mammographic projections in a computer aided mass detection method," *Med. Phys.* **34**, 898–905 (2007).

⁷Y. Jiang, R. M. Nishikawa, D. E. Wolverton, C. E. Metz, M. L. Giger, R. A. Schmidt, C. J. Vyborny, and K. Doi, "Malignant and benign clustered microcalcifications: Automated feature analysis and classification," *Radiology* **198**, 671–678 (1996).

⁸H. P. Chan, B. Sahiner, K. L. Lam, N. Petrick, M. A. Helvie, M. M. Goodsitt, and D. D. Adler, "Computerized analysis of mammographic microcalcifications in morphological and texture feature spaces," *Med. Phys.* **25**, 2007–2019 (1998).

⁹Z. Huo, M. L. Giger, and C. J. Vyborny, "Computerized analysis of multiple-mammographic views: Potential usefulness of special view mammograms in computer-aided diagnosis," *IEEE Trans. Med. Imaging* **20**, 1285–1292 (2001).

¹⁰B. Liu, C. E. Metz, and Y. Jiang, "An ROC comparison of four methods of combining information from multiple images of the same patient," *Med. Phys.* **31**, 2552–2563 (2004).

¹¹D. L. G. Hill, P. G. Batchelor, M. Holden, and D. J. Hawkes, "Medical image registration," *Phys. Med. Biol.* **46**, R1–R45 (2001).

¹²J. P. W. Pluim, J. B. A. Maintz, and M. A. Viergever, "Mutual-information-based registration of medical images: a survey," *IEEE Trans. Med. Imaging* **22**, 986–1004 (2003).

¹³F. Maes, A. Collignon, D. Vandermeulen, G. Marchal, and P. Suetens, "Multimodality image registration by maximization of mutual information," *IEEE Trans. Med. Imaging* **16**, 187–198 (1997).

¹⁴N. Vujovic and D. Brzakovic, "Control points in pairs of mammographic images," *IEEE Trans. Inf. Theory* **6**, 1388–1399 (1997).

¹⁵S. van Engeland, P. Snoeren, J. Hendriks, and N. Karssemeijer, "A comparison of methods for mammogram registration," *IEEE Trans. Med. Imaging* **22**, 1436–1444 (2003).

¹⁶K. Marias, C. Behrenbruch, S. Parbhoo, A. Seifalian, and M. Brady, "A registration framework for the comparison of mammogram sequences," *IEEE Trans. Med. Imaging* **24**, 782–790 (2005).

¹⁷M. L. Giger, Z. Huo, M. A. Kupinski, and C. J. Vyborny, "Computer-aided diagnosis in mammography," *Proc. SPIE* **2**, 915–1004 (2000).

¹⁸Z. Huo, M. L. Giger, C. J. Vyborny, U. Bick, and P. Lu, "Analysis of spiculation in the computerized classification of mammographic masses," *Med. Phys.* **22**, 1569–1579 (1995).

¹⁹S. Gupta and M. K. Markey, "Correspondence in texture features between two mammographic views," *Med. Phys.* **32**, 1598–1606 (2005).

²⁰Y. Yuan, M. L. Giger, H. Li, K. Suzuki, and C. Sennett, "A dual-stage method for lesion segmentation on digital mammograms," *Med. Phys.* **34**, 4180–4193 (2007).

²¹M. A. Kupinski and M. L. Giger, "Automated seeded lesion segmentation

- on digital mammograms," *IEEE Trans. Med. Imaging* **17**, 510–517 (1998).
- ²²T. F. Chan and L. A. Vese, "Active contours without edges," *IEEE Trans. Inf. Theory* **10**, 266–277 (2001).
- ²³C. Li, C. Xu, C. Gui, and M. D. Fox, "Level set evolution without re-initialization: A new variational formulation," in *Proc. 2005 IEEE CVPR*, San Diego, 2005, pp. 1:430–436.
- ²⁴S. Osher and J. A. Sethian, "Fronts propagating with curvature-dependent speed: Algorithms based on Hamilton-Jacobi formulation," *J. Comput. Phys.* **79**, 12–49 (1988).
- ²⁵Z. Huo, M. L. Giger, C. J. Vyborny, D. E. Wolverton, R. A. Schmidt, and K. Doi, "Automated computerized classification of malignant and benign masses on digitized mammograms," *Acad. Radiol.* **5**, 155–168 (1998).
- ²⁶R. M. Haralick, K. Shanmugam, and I. Dinstein, "Textural features for image classification," *IEEE Trans. Syst. Man Cybern.* **3**, 610–621 (1973).
- ²⁷W. Chen, M. L. Giger, H. Li, U. Bick, and G. M. Newstead, "Volumetric texture analysis of breast lesions on contrast-enhanced magnetic resonance images," *Magn. Reson. Med.* **58**, 562–571 (2007).
- ²⁸M. Sonka, V. Hlavac, and R. Boyle, *Image Processing, Analysis, and Machine Vision* (PWS Publishing, Pacific Grove, CA, 1998).
- ²⁹C. M. Bishop, *Neural Networks for Pattern Recognition* (Oxford University Press, Oxford, 1995).
- ³⁰M. A. Kupinski, D. C. Edwards, M. L. Giger, and C. E. Metz, "Ideal observer approximation using Bayesian classification neural networks," *IEEE Trans. Med. Imaging* **20**, 886–899 (2001).
- ³¹P. A. Lachenbruch, *Discriminant Analysis* (Hafner, London, 1975).
- ³²C. E. Metz, "ROC methodology in radiologic imaging," *Invest. Radiol.* **21**, 720–733 (1986).
- ³³C. E. Metz, B. A. Herman, and J. Shen, "Maximum likelihood estimation of receiver operating characteristic ROC curves from continuously-distributed data," *Stat. Med.* **17**, 1033–1053 (1998).
- ³⁴C. E. Metz, B. A. Herman, and C. A. Roe, "Statistical comparison of two ROC-curve estimates obtained from partially-paired datasets," *Med. Decis Making* **18**, 110–121 (1998).
- ³⁵S. A. Glantz, *Primer of Biostatistics* (McGraw-Hill, New York, 2002).
- ³⁶F. Richard and L. Cohen, "A new image registration technique with free boundary constraints: application to mammography," *Comput. Vis. Image Underst.* **89**, 166–196 (2003).
- ³⁷Y. Kita, R. Highnam, and M. Brady, "Correspondence between different view breast X-rays using a simulation of breast deformation," in *Proc. IEEE Computer Society Conf. Computer Vision and Pattern Recognition* (1998), pp. 700–707.

Identifying Corresponding Lesions from CC and MLO Views Via Correlative Feature Analysis

Yading Yuan, Maryellen Giger, Hui Li, Li Lan, and Charlene Sennett

Department of Radiology, The University of Chicago
5841 South Maryland Avenue, MC 2026
Chicago, IL 60637 USA
yading@uchicago.edu

Abstract. In this study, we present a computerized framework to identify the corresponding image pair of a lesion in CC and MLO views, a prerequisite for combining information from these views to improve the diagnostic ability of both radiologists and CAD systems. A database of 126 mass lesions was used, from which a corresponding dataset with 104 pairs and a non-corresponding dataset with 95 pairs were constructed. For each FFDM image, the mass lesions were firstly automatically segmented via a dual-stage algorithm, in which a RGI-based segmentation and an active contour model are employed sequentially. Then, various features were automatically extracted from the lesion to characterize the spiculation, margin, size, texture and context of the lesion, as well as its distance to nipple. We developed a two-step strategy to select an effective subset of features, and combined it with a BANN to estimate the probability that the two images are of the same physical lesion. ROC analysis was used to evaluate the performance of the individual features and the selected feature subset for the task of distinguishing corresponding and non-corresponding pairs. With leave-one-out evaluation by lesion, the distance feature yielded an AUC of 0.78 and the feature subset, which includes distance, ROI-based energy and ROI-based homogeneity, yielded an AUC of 0.88. The improvement by using multiple features was statistically significant compared to single feature performance ($p < 0.001$).

1 Introduction

In mammographic screening, different projections provide complementary information about the same physical lesion, and thus, it has been well recognized that multiple views can improve the diagnosis of breast cancer in the computerized analysis of mammograms [1,2,3]. To merge information from images of different views, an essential step is to clarify if these images actually represent the same physical lesion, as Fig. 1 shows. In this study, we present a correlative feature analysis (CFA) framework to address the task of identifying corresponding images of lesions as seen with craniocaudal (CC) and mediolateral oblique (MLO) views.

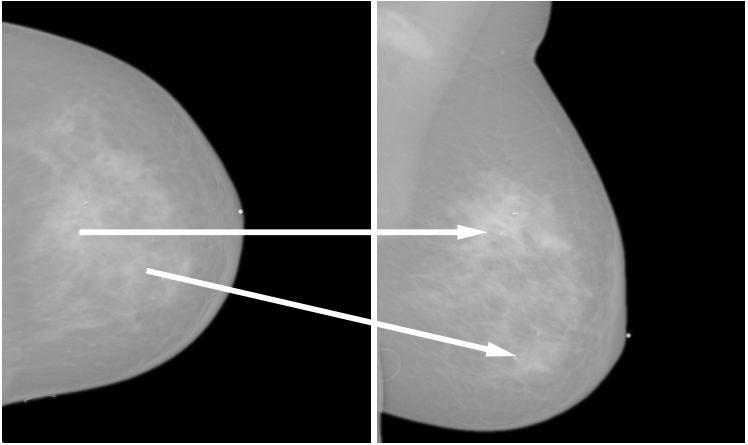

Fig. 1. An example of two lesions in the same breast seen in CC view (left) and MLO view (right). The arrow indicates the correspondence of the same physical lesion in different views.

2 Database

The full-field digital mammography (FFDM) database consists of 126 biopsied lesions obtained from GE Senographe 2000D systems with spatial resolution of $0.1\text{mm} \times 0.1\text{mm}$. The mass lesions were identified and outlined by an expert breast radiologist based on visual criterion and biopsy-proven reports. The

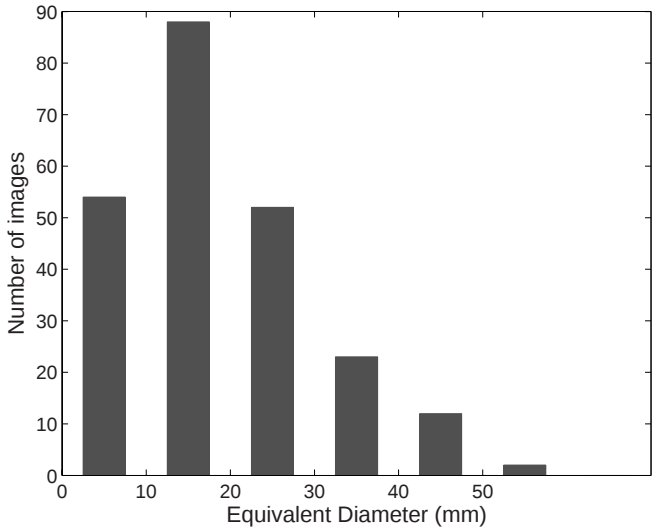

Fig. 2. Distribution of lesions' equivalent diameters obtained from the FFDM database

distribution of lesion size, which is characterized as the equivalent diameter of the area inside the radiologist's manually delineated contour, is shown in Fig. 2. Based on the correspondence of lesions identified by the radiologist, we constructed 104 corresponding and 95 non-corresponding image pairs. Each pair consists of a CC view and a MLO view. Considering the most realistic scenario of lesion mismatch in clinical practice, the non-corresponding pairs were built from cases of the same patients but different physical lesions.

3 Methods

3.1 Lesion Segmentation

A dual-stage segmentation method was initially applied to extract mass lesions from the surrounding tissues [4]. This algorithm utilizes an active contour model that maximizes a cost function based on the homogeneities inside and outside of the evolving contour [5]. Prior to the application of the active contour model, a radial gradient index (RGI) based algorithm [6] is employed to yield an initial contour close to the lesion boundary location in a computationally efficient manner. Based on the initial segmentation, an automatic background estimation method is applied to identify the effective circumstance of the lesion. In addition, instead of empirically-determined criteria such as fixed iteration times, a dynamic stopping criterion is implemented to terminate the contour evolution when it reaches the lesion boundary.

3.2 Feature Extraction

In our study the computer-extracted features were grouped into three categories. The first category includes features quantifying margin sharpness, spiculation, gradient, contrast and shape of a lesion [7]. The second category includes texture features extracted from two regions, i.e. the lesion and the entire encompassing ROI, respectively. For each region, a 2D gray-level co-occurrence matrix (GLCM) was constructed, and texture features were extracted to characterize homogeneity, gray-level dependence, brightness, variation and randomness [8]. We developed an automatic neighborhood estimation method to determine the effective circumstance of the lesion.

The third group includes a distance feature calculated as the Euclidean distance from the nipple location to the center of the lesion. Since nipple markers, which present as bright markers on the mammograms, are commonly used in mamographic images, we developed a nipple identification method by locating those markers automatically. This method includes several processing steps, as illustrated in Fig. 3. Initially, gray-level thresholding is employed on the entire mammogram to extract the breast region from the external-to-breast background. Then, another gray-level threshold is applied to the breast region, yielding several nipple marker candidates. The breast skin boundary is obtained by subtracting a morphologically eroded [9] breast region from its original region.

Fig. 3. Schematic diagram of the proposed automatic nipple identification algorithm

To reduce the number of falsely identified nipple markers, area and circularity constraints are imposed on each candidates, and those candidates with area within a given range and circularity above a certain threshold are kept for the final step. The area range and circularity threshold were empirically determined with 10 randomly selected images in this study. The nipple marker is finally chosen as the one closest to the breast boundary.

3.3 Feature Selection and Classification

For each pair-wise set of features in representing the two different views, a Bayesian artificial neural network (BANN) classifier [10] was employed to merge each feature pair into a correspondence metric, which estimates the probability that the two images are of the same physical lesion, based on that specific feature. Next, an effective subset of correspondence metrics was selected via a linear stepwise feature selection [11] with a Wilks lambda criterion, and merged with another BANN to yield an overall estimateion of the probability of correspondence.

3.4 Evaluation

The area under the receiver operating characteristic (ROC) curve (AUC) [12][13] was used as an index of performance of the individual features and the classifier outputs in the task of distinguishing between corresponding pairs from and non-corresponding ones. The levels of statistical significance among individual features, and single feature versus merged multiple features, were calculated by ROCKIT software (version 1.1b).

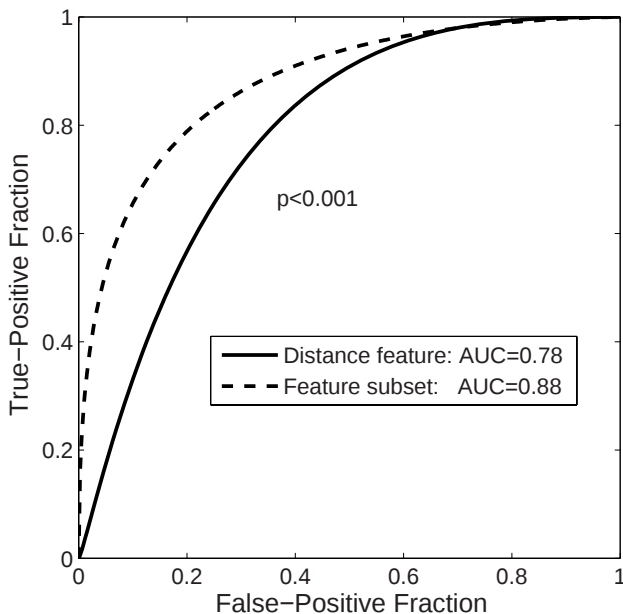

Fig. 4. ROC curves of leave-one-out evaluation by lesion for distance feature and the feature subset (distance feature, ROI-based energy and ROI-based homogeneity)

4 Results

In a leave-one-out evaluation by lesion, the distance feature outperformed among all the other individual features, yielding an AUC of 0.78. The selected feature subset, which includes distance, ROI-based energy and ROI-based homogeneity, yielded an AUC of 0.88. The improvement by using multiple features was statistically significant compared to single feature performance ($p < 0.001$). ROC curves resulting from evaluation of the distance feature and the feature subset are shown in Fig. 4.

5 Discussion

We presented here a correlative feature analysis framework to assess the probability that a given pair of two mammographic images from CC and MLO view is of the same physical lesion. Our results are promising into distinguishing between corresponding and non-corresponding lesion pairs. It is important to note that our method is feature-based, which employs a BANN classifier to estimate the relationship between computer-extracted features of a lesion in CC and MLO views. The supervised-learning manner cannot only make the relationship flexible to each feature, but also avoid the sophisticated geometrically-deformable models that are widely used in geometric breast registrations.

We are generalizing this framework and applying it to differentiate corresponding and non-corresponding pairs from multi-modality breast images, such as FFDM and breast MRI images.

Acknowledgment

This work was supported in part by US Army Breast Cancer Research Program (BCRP) Predoctoral Traineeship Award (W81XWH-06-1-0726), by United States Public Health Service (USPHS) Grant CA89452, and by a grant from the US Army Medical Research and Materiel Command grant (DAMD 98-1209), and by Cancer Center Support Grant (5-P30CA14599). M. L. Giger is a stockholder in R2 Technology, Inc (Sunnyvale, CA), a Hologic Company. It is the University of Chicago Conflict of Interest Policy that investigators disclose publicly actually or potential significant financial interest with would reasonably appear to be directly and significantly affected by the research activities.

References

1. Huo, Z., Giger, M.L., Vyborny, C.J.: Computerized analysis of multiple-mammographic views: Potential usefulness of special view mammograms in computer-aided diagnosis. *IEEE Trans. Med. Imaging* 20, 1285–1292 (2001)
2. Chan, H.P., Sahiner, B., Lam, K.L., Petrick, N., Helvie, M.A., Goodsitt, M.M., Adler, D.D.: Computerized analysis of mammographic microcalcifications in morphological and texture feature spaces. *Med. Phys.* 25, 2007–2019 (1998)
3. Liu, B., Metz, C.E., Jiang, Y.: An ROC comparison of four methods of combining information from multiple images of the same patient. *Med. Phys.* 31, 2552–2563 (2004)
4. Yuan, Y., Giger, M.L., Li, H., Suzuki, K., Sennett, C.: A dual-stage method for lesion segmentation on digital mammograms. *Med. Phys.* 34, 4180–4193 (2007)
5. Chan, T.F., Vese, L.A.: Active contours without edges. *IEEE Trans. Image Processing* 10, 266–277 (2001)
6. Kupinski, M.A., Giger, M.L.: Automated seeded lesion segmentation on digital mammograms. *IEEE Trans. Med. Imaging* 17, 510–517 (1998)
7. Huo, Z., Giger, M.L., Vyborny, C.J., Bick, U., Lu, P.: Analysis of spiculation in the computerized classification of mammographic masses. *Med. Phys.* 22, 1569–1579 (1995)
8. Haralick, R.M., Shanmugam, K., Dinstein, I.: Textural features for image classification. *IEEE Trans. Syst. Man. Cybern.* 3, 610–621 (1973)
9. Sonka, M., Hlavac, V., Boyle, R.: Image processing, analysis, and machine vision. PWS publishing, Pacific Grove (1998)
10. Bishop, C.M.: Neural networks for pattern recognition. Oxford University Press, Oxford (1995)
11. Lachenbruch, P.A.: Discriminant analysis. Hafner, London (1975)
12. Metz, C.E.: ROC methodology in radiologic imaging. *Invest. Radiol.* 21, 720–733 (1986)
13. Metz, C.E., Herman, B.A., Shen, J.: Maximum likelihood estimation of receiver operating characteristic ROC curves from continuously-distributed data. *Stat. Med.* 17, 1033–1053 (1998)

Breast cancer classification with mammography and DCE-MRI

Yading Yuan^a, Maryellen L. Giger, Hui Li and Charlene Sennett

^aDepartment of Radiology, The University of Chicago, Chicago, IL USA 60637

ABSTRACT

Since different imaging modalities provide complementary information regarding the same lesion, combining information from different modalities may increase diagnostic accuracy. In this study, we investigated the use of computerized features of lesions imaged via both full-field digital mammography (FFDM) and dynamic contrast-enhanced magnetic resonance imaging (DCE-MRI) in the classification of breast lesions. Using a manually identified lesion location, i.e. a seed point on FFDM images or a ROI on DCE-MRI images, the computer automatically segmented mass lesions and extracted a set of features for each lesion. Linear stepwise feature selection was firstly performed on single modality, yielding one feature subset for each modality. Then, these selected features served as the input to another feature selection procedure when extracting useful information from both modalities. The selected features were merged by linear discriminant analysis (LDA) into a discriminant score. Receiver operating characteristic (ROC) analysis was used to evaluate the performance of the selected feature subset in the task of distinguishing between malignant and benign lesions. From a FFDM database with 321 lesions (167 malignant and 154 benign), and a DCE-MRI database including 181 lesions (97 malignant and 84 benign), we constructed a multi-modality dataset with 51 lesions (29 malignant and 22 benign). With leave-one-out-by-lesion evaluation on the multi-modality dataset, the mammography-only features yielded an area under the ROC curve (AUC) of 0.62 ± 0.08 and the DCE-MRI-only features yielded an AUC of 0.90 ± 0.05 . The combination of these two modalities, which included a spiculation feature from mammography and a kinetic feature from DCE-MRI, yielded an AUC of 0.94 ± 0.03 . The improvement of combining multi-modality information was statistically significant as compared to the use of mammography only ($p = 0.0001$). However, we failed to show the statistically significant improvement as compared to DCE-MRI, with the limited multi-modality dataset ($p = 0.22$).

Keywords: Breast cancer, mammography, DCE-MRI, computer-aided diagnosis

1. INTRODUCTION

Breast cancer is the most common malignancy in American women and the second most common cause of deaths from malignancy in the population (after lung cancer). According to the American Cancer Society, about 182,460 women in the United States will be found to have invasive breast cancer in 2008, and about 40,480 women will die from the disease this year.¹ Although there are currently limited methods for curing breast cancer, early detection by breast imaging plays an important role in reducing the mortality. Between the years 1991 and 2003, there has been a steady decrease in the annual death rate from female breast cancer, from 32.69 to 25.19 (per 100,000 population). This decrease largely reflects improvements in early detection and treatment.

Although mammography has achieved significant success and reduces the mortality from breast cancer by 15% – 35%,^{2,3} it is far from perfect: about 15% – 20% of cancers are missed, and 75% of lesions detected by mammography are benign, resulting in many unnecessary medical procedures, including biopsies.⁴ Consequently, some complementary imaging modalities, such as breast DCE-MRI and breast sonography, are being investigated to improve the sensitivity and specificity of breast cancer detection and diagnosis.

While the results of computer-aided diagnosis (CAD) systems for single imaging modality are encouraging, merging information across different modalities is recently attracting more attention. Because different imaging modalities provide complementary information regarding lesions, combining information from two or more modalities may increase the diagnostic accuracy. Several investigations have been conducted to combine information from mammography and sonography to improve the diagnosis of breast cancer.^{5–8} Their results showed that the performance of cancer classification was improved as compared to each individual modality. However, to the

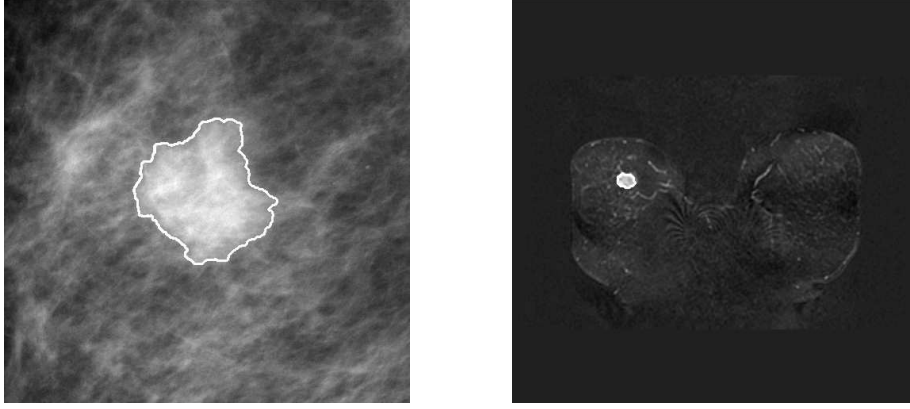

Figure 1. Example: a malignant lesion imaged by both mammography (left) and DCE-MRI (right). The solid lines in both images are the segmentation results from the dual-stage method⁹ and the fuzzy c-means based method,¹⁰ respectively.

best of our knowledge, there is limited research on combining information from mammography and DCE-MRI. Thus, in this study, we investigated the use of computerized features of lesions imaged via both mammography and DCE-MRI (Fig. 1) in the classification of breast lesions.

2. METHODS

Our computerized scheme consists of several steps: 1) automatic extraction of lesions on each modality images via computerized segmentation methods; 2) automatic extraction of various features (mathematical descriptors) from lesions; and 3) merging of information from different modalities and to estimate the probability of malignancy.

2.1. Lesion segmentation

For FFDM images, a dual-stage method was employed to automatically extract lesions from the normal breast tissue.⁹ In this method, a radial gradient index (RGI) based segmentation¹¹ is used to yield an initial contour close to the lesion boundary location in a computationally efficient manner. This initial segmentation also provides a base to identify the effective circumstance of the lesion via an automatic background estimation method. Then a region-based active contour model¹² is utilized to evolve the contour further to the lesion boundary. The active contour model relies on an intrinsic property of image segmentation that each segmented region should be as homogeneous as possible for an image formed by two regions. Instead of empirically determined criteria such as fixed iteration times, a dynamic stopping criterion is implemented to terminate the contour evolution when it reaches the lesion boundary.

For DCE-MRI images, a fuzzy c-means (FCM) clustering-based method was used for the segmentation of lesions in 3D space.¹⁰ This scheme includes six steps. An ROI is first selected by a human operator; then the post-contrast ROI series are enhanced by dividing the pixel value at each voxel by the value at the corresponding pre-contrast voxel. After the FCM clustering method is applied to partition the whole ROI into lesion and non-lesion parts, the lesion membership map is binarized with an empirically determined threshold. Then a 3D connected-component labeling operation is performed to reduce the false-positive voxels. Finally, a hole-filling operation is performed yielding the final segmented lesion.

2.2. Computerized feature extraction

For FFDM images, fifteen features were extracted from the segmented lesions, which characterize spiculation, margin sharpness, shape and density of the lesions.¹³ In our FFDM database, the number of mammograms available for each physical lesion was different, ranging from 1 to 13. Thus, for each feature, we determined a representative value of a lesion as its average value over all the mammograms of that particular lesion.

For DCE-MRI images, another 15 features were extracted from the lesions in 3D space, which included spiculation features, shape features, enhancement-kinetics-based features and enhancement-variance dynamics

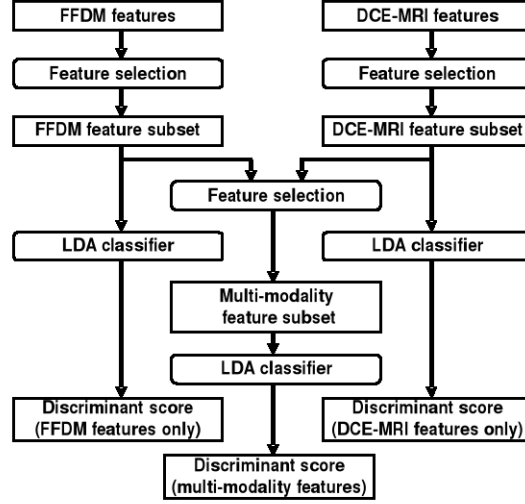

Figure 2. Flow chart of feature selection and classification. .

features.¹⁴ The characteristic kinetic curves were generated from the “most-enhanced” regions, which were automatically identified by a FCM clustering method.¹⁵

2.3. Feature selection and classification

In this study, the feature selection procedure included two steps, as shown in Fig. 2. Linear stepwise feature selection,¹⁶ with Wilke’s lambda criterion, was firstly performed on single modalities, yielding one feature subset for each modality. Then, these selected features served as the input to another feature selection procedure when extracting useful information from both modalities.

Linear discriminant analysis (LDA)¹⁷ was employed to merge the selected features to a single discriminant score that is related to the estimated likelihood of malignancy.

2.4. Performance evaluation and statistical analysis

The performance of discriminant scores from both single modality and multiple modalities, in the task of differentiating malignant lesions from benign ones, was evaluated using receiver operating characteristic (ROC) analysis,^{18,19} with the area under the ROC curve (AUC) as a figure of merit. The level of statistical significance was calculated by ROCKIT software (version 1.1b). A leave-one-out-by-lesion evaluation was used to evaluate the performance of each classifier.

3. RESULTS

In this preliminary study, we used a FFDM database including 321 lesions (167 malignant and 154 benign), and a DCE-MRI database including 181 lesions (97 malignant and 84 benign). All the lesions are biopsy-proven. From these two databases, we constructed a multi-modality dataset of 51 lesions (29 malignant and 22 benign). Mammograms and DCE-MRI images are available for these lesions.

With the entire FFDM database, ROI-based normalized radial gradient (NRG), lesion-based NRG, and gradient texture were selected as an effective feature subset. The leave-one-out-by-lesion evaluation using LDA to merge the selected features yielded an AUC value of 0.62 ± 0.08 on the multi-modality dataset.

REFERENCES

1. A. Jemal, R. Siegel, E. Ward, Y. Hao, J. Xu, T. Murray, and M. J. Thun, "Cancer statistics, 2008," *CA Cancer J. Clin.* **58**, pp. 71–96, 2008.
2. L. L. Humphrey, M. Helfand, B. Chan, and S. H. Woolf, "Breast cancer screening: A summary of the evidence for the U.S. preventive services task force," *Ann Intern Med.* **137**, pp. 347–360, 2002.
3. Institute of Medicine, *Saving women's lives: integration and innovation: a framework for progress in early detection and diagnosis of breast cancer*, National Academic Press, Washington D.C., 2005.
4. S. H. Heywang-Kobrunner, D. D. Dershaw, and I. Schreer, *Diagnostic breast imaging: mammography, sonography, magnetic resonance imaging, and interventional procedures*, Thieme Medical Publisher, New York, New York, 2 ed., 2001.
5. K. Drukker, K. Horsch, and M. L. Giger, "Multimodality computerized diagnosis of breast lesions using mammography and sonography," *Acad. Radiol.* **12**, pp. 970–979, 2005.
6. J. L. Jesneck, J. Y. Lo, and J. A. Baker, "Breast mass lesions: computer-aided diagnosis methods with mammographic and sonographic descriptors," *Radiology* **244**, pp. 390–398, 2007.
7. K. Horsch, M. L. Giger, C. J. Vyborny, L. Lan, E. B. Mendelson, and R. E. Hendrick, "Multi-modality computer-aided diagnosis for the classification of breast lesions: observer study results on an independent clinical dataset," *Radiology* **240**, pp. 357–368, 2006.
8. K. Horsch, M. L. Giger, and C. E. Metz, "Potential effect of different radiologist reporting methods on studies showing benefit of CAD," *Acad Radiol* **15**, pp. 139–152, 2008.
9. Y. Yuan, M. L. Giger, H. Li, K. Suzuki, and C. Sennett, "A dual-stage method for lesion segmentation on digital mammograms," *Med. Phys.* **34**, pp. 4180–4193, 2007.
10. W. Chen, M. L. Giger, and U. Bick, "A fuzzy c-means (FCM)-based approach for computerized segmentation of breast lesions in dynamic contrast-enhanced MR images," *Acad. Radiol.* **13**, pp. 63–72, 2006.
11. M. A. Kupinski and M. L. Giger, "Automated seeded lesion segmentation on digital mammograms," *IEEE Trans. Med. Imaging* **17**, pp. 510–517, 1998.
12. T. F. Chan and L. A. Vese, "Active contours without edges," *IEEE Trans. Image Processing* **10**, pp. 266–277, 2001.
13. Z. Huo, M. L. Giger, C. J. Vyborny, D. E. Wolverton, R. A. Schmidt, and K. Doi, "Automated computerized classification of malignant and benign masses on digitized mammograms," *Acad. Radiol.* **5**, pp. 155–168, 1998.
14. W. Chen, M. L. Giger, L. Lan, and U. Bick, "Computerized interpretation of breast MRI: investigation of enhancement-variance dynamics," *Med. Phys.* **31**, pp. 1076–1082, 2004.
15. W. Chen, M. L. Giger, U. Bick, and G. M. Newstead, "Automatic identification and classification of characteristic kinetic curves of breast lesions on DCE-MRI," *Med. Phys.* **33**, pp. 2878–2887, 2006.
16. P. A. Lachenbruch, *Discriminant analysis*, Hafner, London, U. K, 1975.
17. R. Duda, P. Hart, and D. Stork, *Pattern classification*, Wiley-Interscience, Sons, USA, 2nd ed., 2001.
18. C. E. Metz, "ROC methology in radiologic imaging," *Invest. Radiol.* **21**, pp. 720–733, 1986.
19. C. E. Metz, B. A. Herman, and J. Shen, "Maximum likelihood estimation of receiver operating characteristic ROC curves from continously-distributed data," *Stat. Med.* **17**, pp. 1033–1053, 1998.