



Resolution of low back and radicular pain in a 40-year-old male United States Navy Petty Officer after collaborative medical and chiropractic care[☆]

Gregory R. Lillie DC, MS*

Chiropractic Physician, Naval Branch Health Clinic NATTC, Department of Orthopedics, Naval Hospital, Pensacola, FL 32508

Received 30 August 2009; received in revised form 23 November 2009; accepted 8 December 2009

Key indexing terms:

Manipulation, spinal;
Intervertebral disk
displacement;
Military medicine;
Patient care team;
Military personnel;
Chiropractic

Abstract

Objective: The aim of this study is to describe the interdisciplinary care, including chiropractic services, in a military health care facility of an active duty member of the United States Navy with low back pain, leg pain, and foot numbness.

Clinical Features: A 40-year-old patient developed low back pain, leg pain, and foot numbness after moving furniture. The patient described his symptoms as pain in the right low back, pain shooting into the right lateral thigh and lower leg, and numbness into the right lateral foot. Magnetic resonance imaging confirmed disk extrusion at L4/L5 occupying the lateral recess and abutting the exiting right L5 nerve root.

Intervention and Outcome: Providers, including primary care, chiropractic, and orthopedics, in an established multidisciplinary health care system contributed to the case management. The patient received 11 chiropractic treatments (spinal manipulation, flexion-distraction, abdominal rehab exercises) over 72 days. Subjective complaints resolved, and the patient was released back to full duty.

Conclusion: Integrative care, using medical and chiropractic services, was successful in the conservative management of a patient with low back pain and radicular symptoms secondary to disk extrusion.

© 2010 National University of Health Sciences.

[☆] The views, positions, and/or opinions of this article are those of the author and do not necessarily reflect the policies of the Departments of Defense and Navy.

* Corresponding author. Chiropractic Physician, Naval Branch Health Clinic NATTC, 760 East Ave, Bldg 3911, Pensacola, FL 32508.

E-mail address: gregory.lillie@med.navy.mil.

Introduction

Low back pain (LBP) is a major concern to the military.¹ Active duty service members may be predisposed to both acute and chronic episodes of LBP, related to their high levels of physical activity. Essential to operational readiness, military physical

Report Documentation Page				Form Approved OMB No. 0704-0188	
Public reporting burden for the collection of information is estimated to average 1 hour per response, including the time for reviewing instructions, searching existing data sources, gathering and maintaining the data needed, and completing and reviewing the collection of information. Send comments regarding this burden estimate or any other aspect of this collection of information, including suggestions for reducing this burden, to Washington Headquarters Services, Directorate for Information Operations and Reports, 1215 Jefferson Davis Highway, Suite 1204, Arlington VA 22202-4302. Respondents should be aware that notwithstanding any other provision of law, no person shall be subject to a penalty for failing to comply with a collection of information if it does not display a currently valid OMB control number.					
1. REPORT DATE NOV 2009		2. REPORT TYPE		3. DATES COVERED 00-00-2009 to 00-00-2009	
4. TITLE AND SUBTITLE Resolution of low back and radicular pain in a 40-year-old male United States Navy Petty Officer after collaborative medical and chiropractic care				5a. CONTRACT NUMBER	
				5b. GRANT NUMBER	
				5c. PROGRAM ELEMENT NUMBER	
6. AUTHOR(S)				5d. PROJECT NUMBER	
				5e. TASK NUMBER	
				5f. WORK UNIT NUMBER	
7. PERFORMING ORGANIZATION NAME(S) AND ADDRESS(ES) Naval Branch Health Clinic NATTC, Department of Orthopedics, 760 East Ave, Bldg 3911, Pensacola, FL, 32508				8. PERFORMING ORGANIZATION REPORT NUMBER	
9. SPONSORING/MONITORING AGENCY NAME(S) AND ADDRESS(ES)				10. SPONSOR/MONITOR'S ACRONYM(S)	
				11. SPONSOR/MONITOR'S REPORT NUMBER(S)	
12. DISTRIBUTION/AVAILABILITY STATEMENT Approved for public release; distribution unlimited					
13. SUPPLEMENTARY NOTES					
14. ABSTRACT see report					
15. SUBJECT TERMS					
16. SECURITY CLASSIFICATION OF:			17. LIMITATION OF ABSTRACT Same as Report (SAR)	18. NUMBER OF PAGES 5	19a. NAME OF RESPONSIBLE PERSON
a. REPORT unclassified	b. ABSTRACT unclassified	c. THIS PAGE unclassified			

training programs are used to maintain physical fitness.² Active duty service members are required to complete a physical readiness test every 6 months. Performance is graded,³ with a less than satisfactory performance leading to a probationary status. Disability discharges related to back conditions are issued when a service member cannot perform his or her job and/or complete the required physical readiness test satisfactorily. A study of 15 268 active duty military personnel hospitalized for musculoskeletal conditions concluded that back conditions had the greatest 5-year cumulative risk of disability, with 40% being related to intervertebral disk displacement and degeneration.⁴

The clinical management of service members with disk degeneration or injury may be a challenge in the military setting. Each member has a primary care manager (PCM), who manages and coordinates the care of each patient. Deployments, temporary duty assignments, and patient compliance all affect the smooth transition of care between specialists and, ultimately, the outcome of each case. Considering the direct and indirect costs of back surgery⁵ and the impact surgery may have on a service member's career, it becomes imperative that, when appropriate, nonoperative therapy is included in the management of these cases. Since the addition of their services to the military health care system in 1995, chiropractic physicians have become part of the health care delivery team at 49 military treatment facilities in the United States. An additional 11 sites are scheduled to be opened, including 3 overseas, by the end of 2009.⁶

This case review demonstrates how one patient, with a confirmed disk extrusion at L4/L5, achieved a successful outcome after interdisciplinary management in a military treatment facility that included chiropractic services.

Case report

A 40-year-old male active duty United States Naval Petty Officer first class presented to his PCM with complaints of LBP, pain shooting into the right lateral

thigh and lower leg, and numbness into the right lateral foot. The patient's job consisted of a variety of responsibilities, including desk work, heavy lifting, and a considerable amount of travel, which involved sitting several hours in the back of a C-130 transport plane traveling to and from work sites.

Having experienced mild, intermittent bouts of LBP since driving a truck long distance 4 years prior, this was his first ordeal with pain or numbness into either lower extremity. This episode began after lifting furniture while moving to a new house. The PCM's working diagnosis was LBP with radiculopathy into the right lower extremity to the foot. This patient was part of an elite Navy squadron, with which he was required to travel a considerable amount of the time, both stateside and overseas.

The first clinical contact the patient had for this condition was with his PCM, a naval flight surgeon. It took place 4 days after the onset of pain. Besides the right leg pain, he had experienced transient right testicular pain that lasted for 2 days. No bowel or bladder changes, or lower extremity weaknesses were noted. The PCM prescribed 800 mg ibuprofen and 975 mg acetaminophen twice daily. Lumbar radiographs and a magnetic resonance imaging (MRI) were ordered, and consults were placed to both chiropractic and orthopedic services. The patient was instructed to schedule a follow-up appointment with the PCM after seeing the orthopedic specialist or if symptoms worsened. Over the course of the next 2 weeks, he continued to work with limitations on lifting and exercise, and took his medications as prescribed.

Initial presentation to the chiropractic clinic was 14 days after the appointment with his PCM. The patient indicated that his chief complaint was constant dull aching pain in the low back, radiating into the right "hip" (sacroiliac joint), buttock, and leg and numbness in the lateral right foot. An examination was performed (Fig 1), and copies of a noncontrast MRI were reviewed. This revealed a prominent disk extrusion at L4/L5, occupying the lateral recess and abutting the

Initial Examination	Exit Examination
Moderate to severely limited lumbar active range of motion in extension, left rotation, right rotation, right lateral flexion	Mildly limited lumbar active range of motion in right rotation; all other planes of motion were normal
Pain in the right low back, buttock, leg, and foot increased in all planes of movement	Pain-free in all planes of motion
- Straight leg raise test radiating pain on right at <35° - Sicard's test radiating pain on right - Crossed straight leg raise test radiating pain on left	Straight leg raise, Sicard's and Crossed straight leg raise tests negative
- Low back and right leg pain 3/10 - Taking medications as prescribed by PCM	- Patient reported being pain-free (0/10) for 3 weeks - Not taking any pain medications

Fig 1. Examination findings.



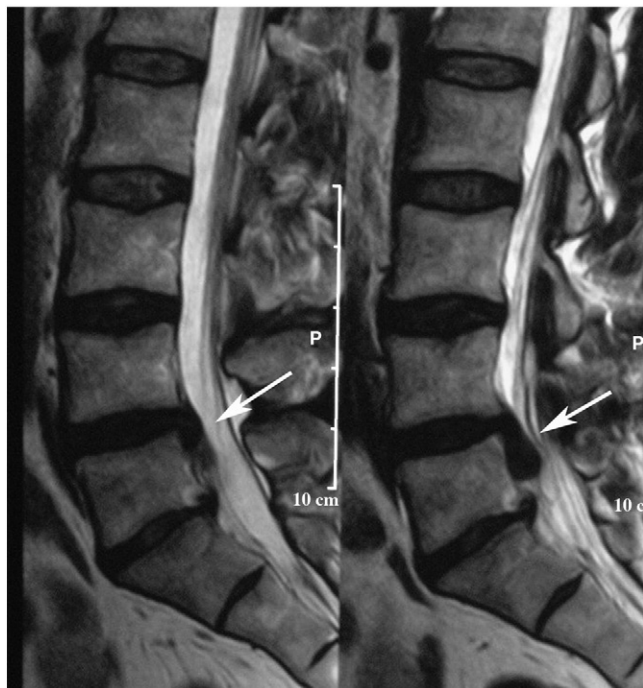

Fig 2. Sagittal T2-weighted MRI without contrast showed posterior disk extrusion at the L4/L5 level and diminished disk height with posterior bulging at L5/S1.

right L5 nerve root. There was also prominent posterior bulging at L5/S1 (Fig 2).

The initial chiropractic treatment plan was for appointments 3 times per week for 2 weeks. Treatments consisted of interferential therapy,⁷ cryotherapy,^{8,9} moist heat, flexion/distraction,^{10,11} prone spinal manipulative therapy^{12,13} with drop pieces, side posture spinal manipulative therapy, and core conditioning exercises^{14,15} with postural modifications. In addition to these physical techniques and modalities, nutritional¹⁶⁻¹⁸ and psychosocial factors^{19,20} were included in the treatment plan.

The patient's first orthopedic consultation was 33 days after his symptoms began. The orthopedic surgeon recommended surgery; however, spine surgery was not available at this naval hospital. Therefore, a consult was placed with a spine surgeon in the civilian community. By this time, the patient had completed 7 chiropractic appointments.

Another 22 days passed before the patient was seen by the spine surgeon. This was 51 days after originally presenting to his PCM. While waiting to be seen by the spine surgeon, the patient stated that he was compliant with his prescribed home exercise program and he continued with chiropractic management. At the time he presented to the spine surgeon, the patient had kept 9 appointments with the chiropractic physician. The

spine surgeon advised against surgical intervention and scheduled one follow-up appointment. The patient continued with chiropractic care.

Seventy-two days after initially seeking care, the patient presented to the chiropractic clinic for his last appointment. The patient had resumed his normal work activities. Indicating that he had been keeping up with the core exercises as prescribed, he reported being pain-free for 3 weeks, had regained the feeling in his toes, and was no longer taking pain medications. After an exit examination (Fig 1), he was released from active care, with instructions to call for an appointment if there were any exacerbations. Later the same day, he kept his second appointment with the civilian spine surgeon, who released him from care.

Throughout the course of care, the patient was on light duty, limiting his exercise to specific activities prescribed by the chiropractic physician. Once released, he returned to his regular exercise routine and was able to perform all required Navy Physical Readiness Tests. Required every 6 months, a passing score for his age group would require him to do 39 crunches and 32 push-ups (having 2 minutes to do each). Also required is to run 1.5 miles in at least 14:45, or swim 500 yards in 12:30.³

In summary, the patient was initially seen by his PCM, who prescribed medications, ordered imaging studies, and placed referrals to chiropractic and orthopedics. Working in the same area as the patient, the PCM was able to monitor progress and coordinate changes to medical follow-up if necessary. The patient was seen 11 times by the chiropractic physician and 3 times by orthopedic surgeons. Before submission for publication, the patient provided consent to have elements of case management published without personal identifiers.

Discussion

This article has described the case management of an active duty United States Navy Petty Officer who presented to his PCM with LBP and right leg pain. Radiologic studies confirmed posterior disk extrusion at L4/L5, abutting the right L5 nerve root, and posterior bulging of the L5/S1 disk.

The primary purpose of this case report was to describe the interdisciplinary collaboration of chiropractic and medical services in a military setting. This article does not go into detail of the chiropractic treatments rendered, as several studies and trials on the use of manipulation and other forms of conservative

care to treat patients with acute lumbar radiculopathy may be found in a systematic review by Lawrence et al.²¹ Rather, it hoped to depict the unique inclusion of chiropractic management as part of available treatments within a military treatment facility.

Integration of chiropractic services into multidisciplinary and military health care facilities is relatively new. This naval hospital added chiropractic services in 2003. Chiropractic in the military is considered a specialty service; therefore, patients are directed to the chiropractic clinic by referral from their PCM. Military health care uses electronic medical records. The referral process is built into the electronic medical record program, making it a simple undertaking. When the PCM decides which specialist(s) a patient should see, a brief history and the diagnosis are entered and sent electronically directly to the specialty clinic as a referral. Each incoming referral to this particular chiropractic clinic is screened by a chiropractic assistant, who will then approve access for an appointment. In this clinic, the patient may contact the chiropractic clinic directly or call a central appointment number to schedule the initial appointment. The chiropractic physician reviews all referrals before the appointment and, if there are any questions, will contact the referring provider.

Health care notes are entered into the electronic medical record with each visit. Available for all military providers to view, this allows various providers the ability to review respective cases, keeping abreast of all treatments and patient progress. The PCM may survey each case by opening the relevant electronic case file. In the chiropractic clinic, periodic examinations are performed to monitor progress. Once a patient has met established goals or it is deemed maximum improvement has been attained, it is noted in the record; and the patient is released with verbal instructions to follow up with the PCM or as needed in the chiropractic clinic. If there is lack of sufficient progress other follow-up may occur, which includes the patient being released back to the PCM.

Military electronic medical records are maintained in a secure network. If a patient is sent off base for care, that provider does not have direct access to the electronic notes; and arrangements must be made for applicable notes to be delivered. After appointments off base, the daily notes will be sent to the naval hospital, which will then be scanned into the record.

Many military providers may not be familiar with chiropractic. Each facility may vary as to what services are offered. As an example, this chiropractic physician is contracted to provide services to active duty beneficiaries.

Attending a weekly meeting with specialty providers is encouraged, at which time specific cases are discussed. Specialists at the weekly meeting often have exchanges on evidence-based approaches to care; this includes evidence supporting chiropractic care. The PCM responsible for overall management of the patient described in this article had visited the chiropractic clinic and was familiar with the approach to care. Other examples of chiropractic integration in this facility include family medicine residents observing in the chiropractic clinic, the chiropractic physician doing in-service presentations, and chiropractic representation on sports medicine and research teams. These open lines of communication between providers have helped chiropractic become better integrated in this particular facility.

Limitations

In this case, the relative contribution of any specific treatment or modality in the interdisciplinary approach to care is unclear. The possibility of natural course of the disorder or spontaneous remission must also be considered. The patient response in this case may not necessarily be the same as others.

Conclusion

The results show integrative and interdisciplinary health care, which includes the integration of chiropractic services in a military treatment facility, may provide a beneficial treatment option for active duty service members. More research is needed to help providers differentiate which patients will respond best from a combined treatment approach including chiropractic care.

Acknowledgment

The author thanks Mark Goto, MD, and Jerrilyn Cambron, DC, PhD, for assistance in organizing and editing of this paper and Ms Connie C Walker for assistance with literature searches.

Funding sources and potential conflicts of interest

There were no funding source or conflicts of interest identified. The author is a contract provider with the

Department of Navy, providing chiropractic services for Naval Hospital Pensacola, FL.

References

1. Woodruff S, Conway T, Bradway L. The U.S. Navy healthy back program: effect on back knowledge among recruits. *Mil Med* 1994;159(7):475-84.
2. Kaufman K, Brodine S, Shaffer R. Military training-related injuries: surveillance, research, and prevention. *Am J Prev Med* 2000;18(3S):54-63.
3. Physical readiness test standards, appendix A. OPNAVINST 6110.1H; 15AUG05. Available at <http://www.jag.navy.mil/careers/careers/docs/PRT.pdf>.
4. Lincoln A, Smith G, Amoroso P, Bell N. The natural history and risk factors of musculoskeletal conditions resulting in disability among US Army personnel. *Work* 2002;18(2):99-113.
5. Tosteson A, Lurie J, Tosteson T, Skinner J, Herkowitz H, Albert T, et al. Surgical treatment of spinal stenosis with and without degenerative spondylolisthesis: cost-effectiveness after 2 years. *Ann Intern Med* 2008;149(12):845-53.
6. TRICARE Management Activity [homepage on the internet]. Falls Church (VA). Designated locations. [updated 2007 Apr 10; cited 2009 Aug 03]. <http://www.tricare.mil/mybenefit/home/overview/SpecialPrograms/ChiropracticCare/DesignatedLocations>.
7. Jorge S, Parada CA, Ferreira SH, Tambeli CH. Interferential therapy produces antinociception during application in various models of inflammatory pain. *Phys Ther* 2006;86:800-8.
8. French SD, Cameron M, Walker BF, Reggars JW, Esterman AJ. A Cochrane review of superficial heat or cold for low back pain. *Spine* 2006;31:998-1006.
9. Hubbard TJ, Denegar CR. Does cryotherapy improve outcomes with soft tissue injury? *J Athl Train* 2004;39(3):278-9.
10. Gudavalli MR, Cambron JA, McGregor M, Jedlicka J, Keenum M, Ghanayem AF, et al. A randomized clinical trial and subgroup analysis to compare flexion-distraction with active exercise for chronic low back pain. *Eur Spine J* 2006;15(7):1070-82.
11. Cambron JA, Gudavalli MR, Hedeker D, McGregor M, Jedlicka J, Keenum M, et al. One-year follow-up of a randomized clinical trial comparing flexion distraction with an exercise program for chronic low back pain. *J Altern Complement Med* 2006;12(7):659-68.
12. Chou R, Qaseem A, Snow V, Casey D, Cross JH, Shekelle P, et al. Diagnosis and treatment of low back pain: a joint clinical practice guideline from the American College of Physicians and the American Pain Society. *Ann Intern Med* 2007;147:478-91.
13. Chou R, Hoyt Huffman L. Nonpharmacologic therapies for acute and chronic low back pain: a review of the evidence for an American pain society/American college of physicians clinical practice guideline. *Ann Intern Med* 2007;147:492-504.
14. Stanton T, Kawchuk G. The effect of abdominal stabilization contractions on posteroanterior spinal stiffness. *Spine* 2008;33:694-701.
15. McGill SM. Stability: from biomechanical concept to chiropractic practice. *J Can Chiropr Assoc* 1999;43(2):75-88.
16. James MH, Gibson RA, Cleland LG. Dietary polyunsaturated fatty acids and inflammatory mediator production. *Am J Clin Nutr* 2000;71(1 Suppl):3435-85.
17. Simopoulos AP. Essential fatty acids in health and chronic disease. *Am J Clin Nutr* 1999;70(3 Suppl):560S-95S.
18. Simopoulos AP. Omega-3 fatty acids in inflammation and autoimmune diseases. *J Am Coll Nutr* 2002;21:495-505.
19. Thomas E, Silman AJ, Croft PR, Papageorgiou AC, Jayson MI, Macfarlane GJ. Predicting who develops chronic low back pain in primary care: a prospective study. *BMJ* 1999;318(7199):1662-7.
20. Macfarlane G, Jones GT, Hannaford PC. Managing low back pain presenting to primary care: where do we go from here? *Pain* 2006;122(3):219-22.
21. Lawrence D, Meeker W, Branson R, et al. Chiropractic management of low back pain and low back-related leg complaints: a literature synthesis. *J Manipulative Physiol Ther* 2008;31(9):659-74.