

CASE REPORT

OPEN ACCESS

Massive spontaneous retroperitoneal hemorrhage induced by enoxaparin and subsequent abdominal compartment syndrome requiring surgical decompression: A case report and literature review

Benjamin Quartey, Jeffrey Nelson

ABSTRACT

Introduction: Spontaneous retroperitoneal hemorrhage from the use of enoxaparin is very rare but can be fatal. Although most cases are treated by conservative means, there may be a role for surgical intervention. **Case report:** We present the case of a 77-year-old man who developed a large retroperitoneal hemorrhage during treatment for pulmonary embolism and atrial flutter with enoxaparin in which supportive measures failed and necessitated surgical correction. **Conclusion:** This case adds to the growing number of cases of enoxaparin induced spontaneous retroperitoneal hemorrhage and the importance of surgical intervention when conservative management fails.

Keywords: Retroperitoneal hemorrhage, Enoxaparin treatment, Compartment syndrome, Surgical evacuation

Quartey B, Nelson J. Massive spontaneous retroperitoneal hemorrhage induced by enoxaparin and subsequent abdominal compartment syndrome requiring surgical decompression: A case report and literature review. International Journal of Case Reports and Images 2011;2(10):14-18.

doi:10.5348/ijcri-2011-10-60-CR-4

INTRODUCTION

Retroperitoneal hemorrhage is one of the severe complications of enoxaparin, a low-molecular-weight heparin (LMWH) approved by the United States Food and Drug Administration (FDA) in 1993 for the treatment of deep venous thrombosis (DVT), and pulmonary embolism (PE). Since 1993, less than twenty cases of enoxaparin induced retroperitoneal hemorrhage have been reported in the English literature. The complication profile of enoxaparin comes from these few case reports. Therefore, we add to this limited database another case of enoxaparin induced retroperitoneal hemorrhage, which led to abdominal compartment syndrome with subsequent decompressive laparotomy and evacuation of the hematoma.

CASE REPORT

A 77-year-old white male with a past medical history significant for hypertension, coronary artery disease, and hyperlipidemia was transferred from an outside hospital to our Emergency Department due to recurrent atrial flutter. The patient presented to the

Benjamin Quartey¹, Jeffrey Nelson²
Affiliations: ¹General Surgery, Department of Surgery, National Capital Consortium, National Naval Medical Center, Bethesda, Maryland, USA; ²General/Colorectal Surgery, Department of Surgery/Colorectal Surgery, National Capital Consortium, Walter Reed Army Medical Center, Washington, DC, USA.
Corresponding Author: Benjamin Quartey, 8901 Wisconsin Ave, Bethesda, MD 20889; USA; Ph: 301-295-4442; Fax: 301-295-0959 Email: Benjamin.Quartey@med.navy.mil

Received: 05 May 2011
Accepted: 20 August 2011
Published: 01 October 2011

Report Documentation Page				Form Approved OMB No. 0704-0188	
Public reporting burden for the collection of information is estimated to average 1 hour per response, including the time for reviewing instructions, searching existing data sources, gathering and maintaining the data needed, and completing and reviewing the collection of information. Send comments regarding this burden estimate or any other aspect of this collection of information, including suggestions for reducing this burden, to Washington Headquarters Services, Directorate for Information Operations and Reports, 1215 Jefferson Davis Highway, Suite 1204, Arlington VA 22202-4302. Respondents should be aware that notwithstanding any other provision of law, no person shall be subject to a penalty for failing to comply with a collection of information if it does not display a currently valid OMB control number.					
1. REPORT DATE AUG 2011		2. REPORT TYPE		3. DATES COVERED 00-00-2011 to 00-00-2011	
4. TITLE AND SUBTITLE Massive spontaneous retroperitoneal hemorrhage induced by enoxaparin and subsequent abdominal compartment syndrome requiring surgical decompression: A case report and literature review				5a. CONTRACT NUMBER	
				5b. GRANT NUMBER	
				5c. PROGRAM ELEMENT NUMBER	
6. AUTHOR(S)				5d. PROJECT NUMBER	
				5e. TASK NUMBER	
				5f. WORK UNIT NUMBER	
7. PERFORMING ORGANIZATION NAME(S) AND ADDRESS(ES) National Naval Medical Center, Department of Surgery, 8901 Wisconsin Ave, Bethesda, MD, 20889				8. PERFORMING ORGANIZATION REPORT NUMBER	
9. SPONSORING/MONITORING AGENCY NAME(S) AND ADDRESS(ES)				10. SPONSOR/MONITOR'S ACRONYM(S)	
				11. SPONSOR/MONITOR'S REPORT NUMBER(S)	
12. DISTRIBUTION/AVAILABILITY STATEMENT Approved for public release; distribution unlimited					
13. SUPPLEMENTARY NOTES					
14. ABSTRACT Spontaneous retroperitoneal hemorrhage from the use of enoxaparin is very rare but can be fatal. Although most cases are treated by conservative means, there may be a role for surgical intervention. Case report: We present the case of a 77-year-old man who developed a large retroperitoneal hemorrhage during treatment for pulmonary embolism and atrial flutter with enoxaparin in which supportive measures failed and necessitated surgical correction. Conclusion: This case adds to the growing number of cases of enoxaparin induced spontaneous retroperitoneal hemorrhage and the importance of surgical intervention when conservative management fails.					
15. SUBJECT TERMS					
16. SECURITY CLASSIFICATION OF:			17. LIMITATION OF ABSTRACT Same as Report (SAR)	18. NUMBER OF PAGES 5	19a. NAME OF RESPONSIBLE PERSON
a. REPORT unclassified	b. ABSTRACT unclassified	c. THIS PAGE unclassified			

outside facility complaining of cough, pleuritic chest pain and shortness of breath for three weeks. His vital signs were normal except for a heart rate of 150 beats per minute. Pertinent work up included an electrocardiogram which showed atrial flutter waves, normal cardiac enzymes, a chest X-ray which showed a retrocardiac opacity, a normal complete blood count, a fibrin D-Dimer of 1.25 mcg/mL FEU (normal 0.22-0.39), an intermediate probability ventilation-perfusion lung scan, and a negative bilateral lower extremity duplex ultrasound for deep vein thrombosis (DVT).

On presentation to our facility, he had a heart rate of 130 beats/min, blood pressure of 130/70 mmHg and an oxygen saturation of 99% on three liters of oxygen by nasal cannula. Focused physical examination revealed a well hydrated man, in no acute distress, with inspiratory wheezing and irregular heart rhythm. His white blood cell count was 10,000/mm³ (normal 3.6-10.6/mm³), blood urine nitrogen of 23 mg/dL (normal 9-20 mg/dL), creatinine 1.14 mg/dL (normal 0.7-1.2 mg/dL), thyrotropin of 1.07 mIU/mL (normal 0.34-4.82 mIU/mL), international normalized value (INR) of 1.0 (range - 2.0-4.5) and fibrin D-Dimers of 1.25 mcg/mL FEU (normal 0.22-0.39).

The patient was admitted to the cardiac care unit (CCU) for hemodynamic monitoring and was placed on diltiazem drip at 10 mg/hour. A computed tomography (CT) PE/DVT scan was obtained due to sudden increasing oxygen requirement, and low grade fever which showed sub-segmental pulmonary emboli. Enoxaparin (weight based) 80 mg, subcutaneous every 12-hours was initiated. Patient subsequently underwent uncomplicated direct current (DC) cardioversion with complete resolution of his atria-tachyarrhythmia after failed therapy with several anti-arrhythmia medications including metoprolol, digoxin and esmolol drip.

Ninety-six hours after the initial enoxaparin treatment, the patient became hypotensive with a blood pressure of 80/40 mmHg, a heart rate of 90 beats/min, a new severe left lower quadrant tenderness and significant ecchymosis at the enoxaparin injection site (left side of the abdomen). His hemoglobin (Hgb) dropped from 14 to 11.4 mg/dL (normal 12.8-17.7 mg/dL) within six hours. Enoxaparin was discontinued and he was transfused with six units of packed red blood cells (PRBC), two units of fresh frozen plasma (FFP), followed by 2.5 liters of crystalloid, one liter of colloid, and 10 mg of vitamin K. An emergent contrast enhanced CT scan demonstrated a large left retroperitoneal hemorrhage (13 x 8 cm) and bilateral intramuscular iliopsoas-hematoma (1.7 x 1.7 and 2.2 x 2.2 cm) (Figure 1). A decision was made to continue the supportive measures after the diagnosis of retroperitoneal hematoma was made. However, the patient oxygen requirement increased, urine output remained marginal, hemoglobin continued to drop (9.3 mg/dL), bladder pressure increased from 5 to 14 mmHg, and creatinine was 1.8 mg/dL. A repeat non-contrast CT

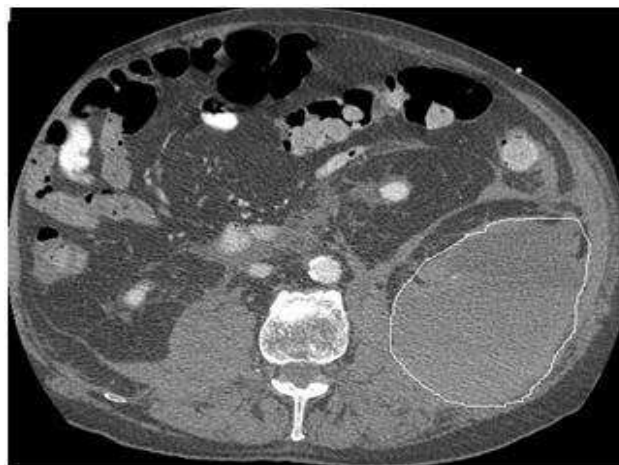

Figure 1: Initial contrast enhanced CT scan of the abdomen and pelvic showing large retroperitoneal hemorrhage.



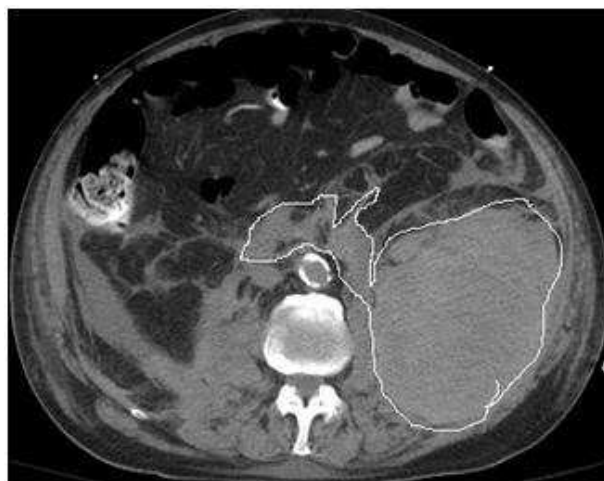

Figure 2: Repeat non-contrast CT scan of the abdomen and pelvic after 48 hours showed expansion of the retroperitoneal hematoma.

scan of the abdomen and pelvic showed expansion of the retroperitoneal hematoma (Figure 2). Patient became hemodynamically unstable and attempt were made to localize any bleeding vessels angiographically, but was unsuccessful (Figure 3 A, B).

The patient was taken to the operation theater due to unstable hemodynamics, respiratory insufficiency, renal failure, suspected abdominal compartment syndrome and the possibility of ongoing bleeding. During exploration via a midline incision, a large retroperitoneal hematoma was found displacing the left colon medially. The left colon was mobilized in the usual fashion; the retroperitoneum was opened followed by packing with moist sponges, then gentle evacuation of the hematoma was done. No active bleeding was noted. The patient's pulmonary status, hemodynamic parameters and urine output improved

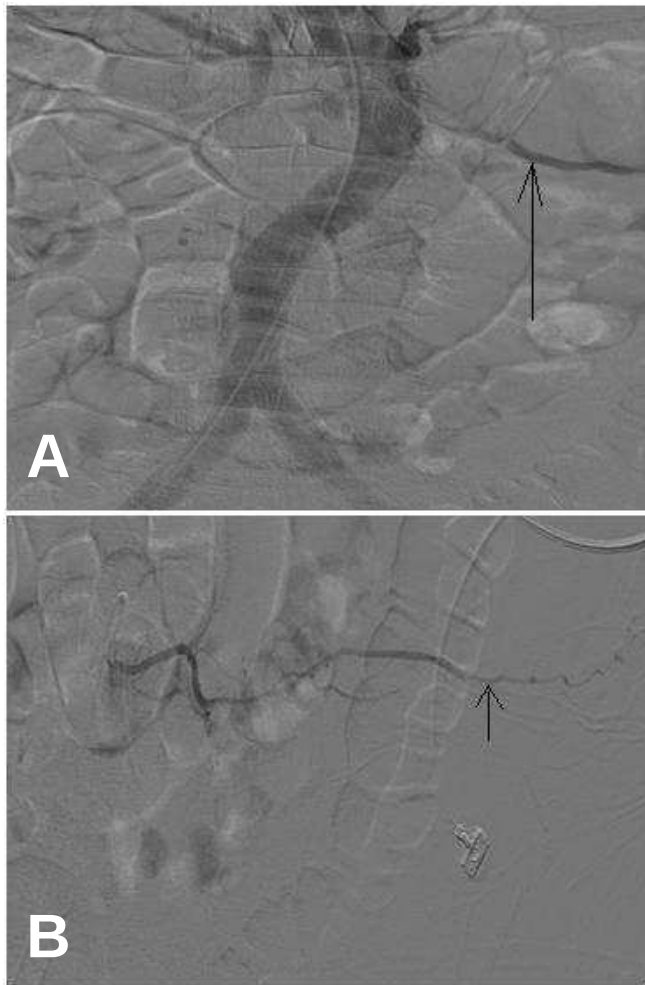

Figure 3: A) Normal Aortogram showing lumbar artery, B) Normal lumbar artery.

immediately. Due to the severe bowel edema from the resuscitation efforts, as well as the packing, abdomen was left open and closed over a negative pressure wound therapy. Intraoperatively the patient received six units of PRBC's, two units of FFP, one unit of cryoprecipitate, one unit of platelets and 4.5 liters of crystalloid. Patient required serial re-exploration, irrigation, and finally fascia closure 96-hours after the first exploration. Post-operative course was uncomplicated and patient was discharged home eighteen days after initial surgery.

DISCUSSION

Enoxaparin, a low-molecular-weight heparin (LMWH), is FDA approved for treatment of acute deep vein thrombosis (DVT) and pulmonary embolism (PE). It remains the most prescribed anticoagulant due to its safety, effectiveness, easy outpatient use and less hematologic monitoring [1, 2]. Based on these unique profiles, The Seventh American College of Chest

Physician's Conference on Antithrombotic Therapy preferred LMWH's, such as enoxaparin, as compared with unfractionated heparin (UFH) for treatment and prophylaxis of thromboembolic disease [3]. Despite the above advantages over other anticoagulation agents, enoxaparin is not without complications. One of the most feared and serious of these is retroperitoneal hemorrhage which accounts for about 5% of enoxaparin induced complications [4]. Age over 65 years, renal insufficiency, and concomitant use of aspirin are some known risk factors for retroperitoneal hemorrhage with enoxaparin [5, 6]. With all of these risk factors, the common denominator is a decrease in renal clearance of enoxaparin. As shown in table 1, approximately 50% of patients had renal insufficiency as one of the risk factors, and our patient was no exception with a baseline creatinine of 1.14 mg/dL.

Due to paucity of cases, there is no classic clinical presentation for enoxaparin induced retroperitoneal hematoma. The common presenting symptoms reported in literature are sudden onset of lower abdominal or flank pain, severe flank bruising, and shock [7]. Initial supportive care is the cornerstone of management and this includes crystalloid resuscitation, transfusion with packed red blood cells, correction of coagulopathy with fresh frozen plasma and cessation of all anticoagulation as well as monitoring in an intensive care unit setting [5]. If conservative management fails, open or percutaneous surgical evacuation is the next step. Only four open surgical evacuation cases has been reported in the literature and most of these cases involved hemodynamically unstable patients with suspected ongoing bleeding and impending compartment syndrome [5, 7, 8]. The major complication from retroperitoneal hematoma is further organ damage due to abdominal compartment syndrome caused by the expansion of the hematoma in the limited retroperitoneal space. This is the main indication for surgical evacuation and manifests as impaired cardiac output, respiratory insufficiency, obstructive nephropathy leading to oliguria, hypotension and intestinal ischemia [7].

Abdominal compartment syndrome (ACS) is defined as sustained intra-abdominal pressure (IAP) >20 mmHg associated with new organ dysfunction or failure [9]. If IAP > 12 mm Hg, this is refer to as intra-abdominal hypertension (IAH). Normal IAP is 5-7 mmHg in critical ill patient [9]. IAH is graded as follows: grade I: IAP 12-15mmHg, grade II: IAP 16-20mmHg, grade III: IAP 21-25 mmHg, and grade IV: IAP >25 mmHg. Our patient had grade 1 IAH with more than two end organ dysfunction even though his IAP <20 mmHg. Since ACS is a clinical diagnosis supported by objective values, surgical intervention in this patient was warranted. In fact, waiting to achieve IAP >20 mmHg in this particular patient would have been very detrimental considering the high morbidity and mortality associated with ACS.

Surgical decompression is 93% effective in reversing the organ dysfunction associated with

Table 1: Enoxaparin induced retroperitoneal hematoma cases requiring decompression.

Author and year	Age(yr)	Indication	Enoxaparin twice a day	Risk factors	Therapy	Mortality
Topgual, 2005 [5]	70	PE	N/A	W	Surgery	No
Ernists, 2005 [7]	71	ACS	1 mg/kg	ASA, P	Surgery	No
Dabney, 2001 [8]	68	DVT	1 mg/kg	RF	Surgery	No
	46	DVT	1 mg/kg	RF	Surgery	No
<i>Present case</i>	77	PE, Atrial flutter	1 mg/kg	RF	Surgery	No

Abbreviations: DVT ppx - Deep Vein thrombosis prophylaxis; ASA - Aspirin; RF - renal failure; W - warfarin; ACS - Acute Coronary syndrome; P - Plavix; PE - pulmonary embolism.

abdominal compartment syndrome and is associated with an overall survival of 59% [10]. The four patients shown in table 1 survived this potentially fatal enoxaparin induced complication due to timely and appropriate surgical intervention after failed supportive measures. Surgical intervention should, therefore, not be delayed in unstable patients when conservative measures fail.

Moreover, from medication safety standpoint clinicians should exercise extreme caution when prescribing enoxaparin in patients with renal insufficiency and those over 60 years. More guidelines are needed since the current literature lack clear and specific information to identify which patient at risk for enoxaparin-induced hemorrhage.

CONCLUSION

Our patient was a 77-year-old man with difficult-to-control atrial flutter and pulmonary embolism who was treated with weight based enoxaparin and developed massive spontaneous retroperitoneal and bilateral intramuscular iliopsoas hematomas. Patient risk factors include age and mild renal insufficiency. The patient received massive resuscitation, but became hemodynamically unstable and finally developed abdominal compartment syndrome. Exploration showed evidence of early bowel ischemia. The acute clinical improvement after decompressive laparotomy and hematoma evacuation made surgery a life saving procedure in the management this patient. The fact that no patient who received surgery as part of their therapy for retroperitoneal hematoma died, as shown in table 1, raises questions about whether surgery

should be used more often in these cases and what indications should be applied. More cases are needed to make this assessment, and this case adds to the series.

Author Contributions

Benjamin Quartey – Substantial contributions to conception and design, Acquisition of data, Analysis and interpretation of data, Drafting the article and revising it critically for important intellectual content, Final approval of the version to be published

Jeffrey Nelson – Substantial contributions to conception and design and analysis of data, Drafting the article and revising it critically for important intellectual content, Final approval of the version to be published

Guarantor

The corresponding author is the guarantor of submission.

Conflict of Interest

Authors declare no conflict of interest.

Copyright

© Benjamin Quartey et al. 2011; This article is distributed under the terms of Creative Commons attribution 3.0 License which permits unrestricted use, distribution and reproduction in any means provided the original authors and original publisher are properly credited. (Please see www.ijcasereportsandimages.com/copyright-policy.php for more information.)

REFERENCES

1. Simmonneau G, Sors H, Charbonnier B, Page Y, Laaban JP, Azarian R, et al. A comparison of low-molecular-weight heparin with unfractionated heparin for acute pulmonary embolism. *N Engl J Med*. 1997; 337(10):663-9.
2. Leizorovicz A, Simmonneau G, Decousus H, Boissel JP. Comparison of efficacy and safety of low molecular weight heparins and unfractionated heparin in initial treatment of deep venous thrombosis: a meta-analysis. *BMJ*. 1994;309(7):299-304.
3. Geerts WH, Pineo GF, Heit JA, Bergqvist D, Lassen MR, Colwell CW, et al. Prevention of venous thromboembolism: the Seventh ACCP Conference of Antithrombotic and Thrombolytic Therapy. *Chest*. 2004;126(3):338S-400S.
4. Buller HR, Agnelli G, Hull RD, Hyers TM, Prins MH, Raskob GE. Antithrombotic therapy for venous thromboembolic disease: the Seventh ACCP Conference on Antithrombotic and Thrombolytic Therapy. *Chest* 2004;126(3):401S-28S.
5. Topgul K, Uzun O, Anadol AZ, Gok A. Surgical management of enoxaparin-and /or warfarin-induced massive retroperitoneal bleeding: report of a case and review of the literature. *South Med J*. 2005; 98(1):104-6.
6. Mrug M, Mishra PV, Lusane HC, Cunningham JM, Alpert MA. Hemothorax and retroperitoneal hematoma after anticoagulation with enoxaparin. *South Med J*. 2002;95(8):936-8.
7. Ernits M, Mohan PS, Fares LG 2nd, Hardy H 3rd. A retroperitoneal bleed induced by enoxaparin therapy. *Am Surg*. 2005;71(5):430-3.
8. Dabney A, Bastani B. Enoxaparin-associated severe retroperitoneal bleeding and abdominal compartment syndrome: a report of two cases. *Intensive Care Med*. 2001;27(12):1954-1957.
9. Cheatham ML, Malbrain ML, Kirkpatrick A, Sugrue M, Parr M, De Waele, et al. Results from the International Conference of Experts on Intra-abdominal Hypertension and Abdominal Compartment Syndrome. II. Recommendation. *Intensive Care Med*. 2007;33(6):951-62.
10. Saggi BH, Sugerman HJ, Ivatury RR, Bloomfield GL. Abdominal Compartment Syndrome. *J Trauma*. 1998; 45:597-609.