

Report Documentation Page				Form Approved OMB No. 0704-0188	
Public reporting burden for the collection of information is estimated to average 1 hour per response, including the time for reviewing instructions, searching existing data sources, gathering and maintaining the data needed, and completing and reviewing the collection of information. Send comments regarding this burden estimate or any other aspect of this collection of information, including suggestions for reducing this burden, to Washington Headquarters Services, Directorate for Information Operations and Reports, 1215 Jefferson Davis Highway, Suite 1204, Arlington VA 22202-4302. Respondents should be aware that notwithstanding any other provision of law, no person shall be subject to a penalty for failing to comply with a collection of information if it does not display a currently valid OMB control number.					
1. REPORT DATE 01 MAR 2013		2. REPORT TYPE N/A		3. DATES COVERED -	
4. TITLE AND SUBTITLE Superior mesenteric artery syndrome in a young military basic trainee.				5a. CONTRACT NUMBER	
				5b. GRANT NUMBER	
				5c. PROGRAM ELEMENT NUMBER	
6. AUTHOR(S) Schauer S. G., Thompson A. J., Bebarta V. S.,				5d. PROJECT NUMBER	
				5e. TASK NUMBER	
				5f. WORK UNIT NUMBER	
7. PERFORMING ORGANIZATION NAME(S) AND ADDRESS(ES) United States Army Institute of Surgical Research, JBSA Fort Sam Houston, TX				8. PERFORMING ORGANIZATION REPORT NUMBER	
9. SPONSORING/MONITORING AGENCY NAME(S) AND ADDRESS(ES)				10. SPONSOR/MONITOR'S ACRONYM(S)	
				11. SPONSOR/MONITOR'S REPORT NUMBER(S)	
12. DISTRIBUTION/AVAILABILITY STATEMENT Approved for public release, distribution unlimited					
13. SUPPLEMENTARY NOTES					
14. ABSTRACT					
15. SUBJECT TERMS					
16. SECURITY CLASSIFICATION OF:			17. LIMITATION OF ABSTRACT UU	18. NUMBER OF PAGES 2	19a. NAME OF RESPONSIBLE PERSON
a. REPORT unclassified	b. ABSTRACT unclassified	c. THIS PAGE unclassified			

Superior Mesenteric Artery Syndrome in a Young Military Basic Trainee

*CPT Steven G. Schauer, MC USA; Capt Andrew J. Thompson, USAF MC;
Lt Col Vikhyat S. Bebarta, USAF MC*

ABSTRACT We report the case of a 19-year-old military trainee that presented to the emergency department with a 3-week history of diffuse abdominal pain, 1 to 2 hours postprandially. The timing, onset, quality, and location of her pain was concerning for intestinal angina. Her serum chemistry, hematology, and liver function tests were normal. The radiologist's interpretation of the computed tomography angiogram of the abdomen was an abnormally narrow takeoff angle of the superior mesenteric artery (SMA) from the aorta near the third portion of the duodenum. She was diagnosed with SMA syndrome and received additional evaluation and treatment by her gastroenterologist and surgeon. SMA syndrome is rare and can cause bowel obstruction, perforation, gastric wall pneumatosis, and portal venous gas formation. Computed tomography angiography can be used to promptly diagnose this syndrome in the emergency department.

INTRODUCTION

Superior mesenteric artery (SMA) syndrome is a rare disease with only 400 documented cases in the English literature since 1980.¹ In most individuals, the SMA branches from the abdominal aorta at an angle of 38° to 56°. The third portion of the duodenum passes between the SMA and the abdominal aorta.² The angle of SMA takeoff can be decreased by loss of retroperitoneal fat, resulting in obstruction at the level of the third portion of duodenum as it is distended by food.³ It most commonly occurs in young, thin individuals.⁴ There have been few reports of this syndrome in the emergency department (ED), and if undiagnosed, weight loss, loss of appetite, vomiting, abdominal pain, loss of activity, bowel obstruction, and possible perforation can happen.⁵ There appears to be very few reports of SMA syndrome diagnosed in the ED, and only 3 cases were reported in military trainees.^{6,7} We report the case of a young military trainee with SMA syndrome diagnosed in the ED.

CASE REPORT

A 19-year-old female military trainee was presented to the ED with intermittent dull, diffuse (although lower quadrants greater than upper), postprandial abdominal pain onset 1 hour after meals and lasting approximately 30 to 60 minutes per episode for the preceding 2 to 3 weeks that had acutely worsened and become associated with nausea and vomiting during physical training. She lived a sedentary lifestyle before entering basic training. During the initial 2 weeks of training, she had a 20-lb weight loss. She then developed postprandial pain, which progressively led to an additional 15-lb weight loss. She had previously attempted several over-the-counter antacid therapies. A recent gall bladder ultrasound was normal. On arrival to the ED, her vital signs were normal and she was

not having acute distress. On physical examination, she had tenderness to palpation of the epigastric and periumbilical regions. The rest of her physical examination was normal. She was administered oral liquid aluminum hydroxide/magnesium hydroxide/simethicone mixed with viscous lidocaine and oral ranitidine, which did not relieve her nausea or pain.

Her serum renal function panel, complete blood count, and liver enzymes were normal. Her chest radiograph was interpreted as normal. Her clinical history of discomfort out of proportion to exam was concerning for intestinal angina. We obtained a computed tomography (CT) angiogram of the abdomen and surgical consultation. The CT demonstrated a narrow aortomesenteric angle (Fig. 1) and occlusion of the third portion of the duodenum, with proximal gastric and duodenal dilatation consistent with SMA syndrome.

On re-examination, she was improved and in consultation with the surgeon, she was discharged from the ED with nutritional supplementation. She was instructed to consume meals in the prone position to offload pressure from the SMA. Gastroenterology performed an esophagogastroduodenoscopy with no notable findings. However, she continued to experience pain, food avoidance, and weight loss and was referred to both bariatric and vascular surgery specialists for consideration of operative repair. She declined operative intervention and was discharged from the military after 6 months.

DISCUSSION

SMA syndrome is often misdiagnosed, and delays in diagnosis can lead to significant morbidity. One case report noted severe bowel obstruction, bezoar formation, gastric wall pneumatosis, and portal venous gas formation because of delay in diagnosis.⁵ Our patient demonstrated morbidity associated with delays in diagnosis including continued weight loss, loss of appetite, vomiting, abdominal pain, loss of activity tolerance, and removal from training. Multiple evaluations by primary care providers with continued worsening of symptoms coupled with improper therapy led to

Department of Emergency Medicine, San Antonio Military Medical Center, 3851 Roger Brooke Drive, Fort Sam Houston, TX 78234.
doi: 10.7205/MILMED-D-12-00415



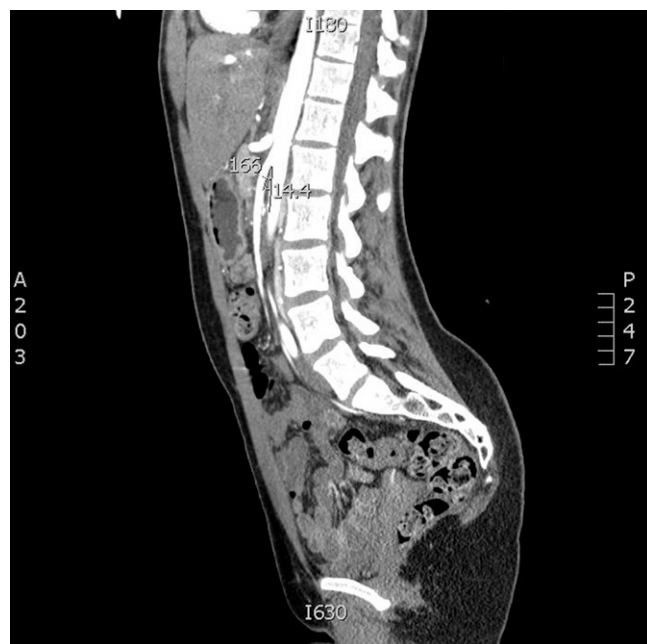

FIGURE 1. CT abdomen/pelvis angiogram demonstrating narrow aorto-mesenteric angle of 14.4° (normal = $38\text{--}56^\circ$) and compression of the third portion of the duodenum.

further cycles of food avoidance, weight loss, and increased discomfort. SMA syndrome has an unknown incidence. It most commonly appears in young, thin individuals.^{1,2,8} The lack of retroperitoneal fat leads to an abnormally acute angle of takeoff of the SMA from the aorta, resulting in compression and obstruction of the duodenum between the SMA and the abdominal aorta because of distention by food after eating.⁹ The normal aortomesenteric angle is 38° to 56° ; our patient was noted to have a takeoff of $<15^\circ$, likely caused by her recent, sudden weight loss. Transient cases of SMA syndrome occur in patients with severe anorexia nervosa.¹⁰ Severe cases may require surgery or parenteral feeding because of food avoidance leading to further loss of retroperitoneal fat. Treatment is usually conservative, via nutritional supplementation.¹¹ Positional eating techniques may be effective and include eating food in the prone, knee-chest, or lateral

decubitus position to offload pressure of the SMA from the duodenum. Some case studies describe improvement of symptoms with promotility agents, such as metoclopramide.³

Limitations are that of a typical case report. Our patient's pain may have been because of another, undiagnosed disease. However, we obtained the diagnosis by CT scan, her symptoms were consistent with SMA syndrome, and after several months no other disorder was diagnosed.

In conclusion, SMA syndrome is rare and should be considered in the ED patients with recent rapid weight loss (including basic military trainees), who present with post-prandial abdominal pain. Abdominal CT angiography is useful to diagnose this disorder.

REFERENCES

1. Welsch T, Büchler MW, Kienle P: Recalling superior mesenteric artery syndrome. *Dig Surg* 2007; 24(3): 149–56.
2. Tseng CK, Su WB, Lai HC, et al: Superior mesenteric artery syndrome caused by celiac axis compression syndrome: a case report and review of the literature. *Eur J Gastroenterol Hepatol* 2008; 20: 578–82.
3. Baltazar U, Dunn J, Floresguerra C, Schmidt L, Browder W: Superior mesenteric artery syndrome: an uncommon cause of intestinal obstruction. *South Med J* 2000; 93(6): 606–8.
4. Medscape.com—Superior Mesenteric Artery Syndrome. Web MD, LLC, 2011. Available at <http://emedicine.medscape.com/article/932220-overview>, January 27, 2011; accessed March 30, 2012.
5. Lim JE, Duke GL, Eachempati SR: Superior mesenteric artery syndrome presenting with acute massive gastric dilatation, gastric wall pneumatosis and portal venous gas. *Surgery* 2003; 134: 840–3.
6. Rudinsky SL, Matteucci MJ: Emergency department presentation of superior mesenteric artery syndrome: two cases in Marine Corps recruits. *J Emerg Med* 2012; 42(2): 155–8.
7. Anderson CM, Dalrymple MA, Podberesky DJ, Coppola CP: Superior mesenteric artery syndrome in a basic military trainee. *Mil Med* 2007; 172(1): 24–6.
8. Ylinen P, Kinnunen J, Hockerstedt K: Superior mesenteric artery syndrome. A follow-up study of 16 operated patients. *J Clin Gastroenterol* 1989; 11(4): 386–91.
9. Manu N, Martin L: Weight loss induced small bowel obstruction. *Internet J Gastroenterol* 2006; 4(2). Available at <http://www.ispub.com/journal/the-internet-journal-of-gastroenterology/volume-4-number-2/weight-loss-induced-small-bowel-obstruction.html>; accessed March 30, 2012.
10. Gwee K, Teh A, Huang C: Acute superior mesenteric artery syndrome and pancreatitis in anorexia nervosa. *Australas Psychiatry* 2010; 18(6): 523–6.
11. Brunicaudi C, Andersen D, Billiar T, et al: *Schwartz's Principles of Surgery*, E d 9. New York, The McGraw-Hill Companies Inc., 2010.