

Report Documentation Page

Form Approved
OMB No. 0704-0188

Public reporting burden for the collection of information is estimated to average 1 hour per response, including the time for reviewing instructions, searching existing data sources, gathering and maintaining the data needed, and completing and reviewing the collection of information. Send comments regarding this burden estimate or any other aspect of this collection of information, including suggestions for reducing this burden, to Washington Headquarters Services, Directorate for Information Operations and Reports, 1215 Jefferson Davis Highway, Suite 1204, Arlington VA 22202-4302. Respondents should be aware that notwithstanding any other provision of law, no person shall be subject to a penalty for failing to comply with a collection of information if it does not display a currently valid OMB control number.

1. REPORT DATE 01 APR 2015	2. REPORT TYPE N/A	3. DATES COVERED -		
4. TITLE AND SUBTITLE Image of the month. Send serum for coagulation studies and obtain computed tomographic imaging of the brain		5a. CONTRACT NUMBER		
		5b. GRANT NUMBER		
		5c. PROGRAM ELEMENT NUMBER		
6. AUTHOR(S) Renz E. M., Ling G., Mork K. J., Ecklund J. M.,		5d. PROJECT NUMBER		
		5e. TASK NUMBER		
		5f. WORK UNIT NUMBER		
7. PERFORMING ORGANIZATION NAME(S) AND ADDRESS(ES) United States Army Institute of Surgical Research, JBSA Fort Sam Houston, TX		8. PERFORMING ORGANIZATION REPORT NUMBER		
		10. SPONSOR/MONITOR'S ACRONYM(S)		
9. SPONSORING/MONITORING AGENCY NAME(S) AND ADDRESS(ES)		11. SPONSOR/MONITOR'S REPORT NUMBER(S)		
		12. DISTRIBUTION/AVAILABILITY STATEMENT Approved for public release, distribution unlimited		
13. SUPPLEMENTARY NOTES				
14. ABSTRACT				
15. SUBJECT TERMS				
16. SECURITY CLASSIFICATION OF:			17. LIMITATION OF ABSTRACT	
a REPORT unclassified	b ABSTRACT unclassified	c THIS PAGE unclassified	UU	18. NUMBER OF PAGES 1
				19a. NAME OF RESPONSIBLE PERSON

Image of the Month

Evan M. Renz, MD; Geoffrey Ling, MD, PhD; Kevin J. Mork, MD; James M. Ecklund, MD

A 41-YEAR-OLD MAN VISITED THE EMERGENCY department because of acute onset of a headache as he was walking home after a local soccer match. The patient reported hearing what sounded like gunfire in the distance, but nothing to suggest danger to him or anyone else in the vicinity. While walking, he felt something hit the top of his head. Reaching up, he felt a small solid object barely protruding from his scalp for which he now sought medical care. He denied any change in consciousness, change in vision, nausea, weakness, or any other symptoms; he denied the use of

any medications or alcohol. Physical examination revealed a healthy-appearing man in no acute distress with normal vital signs and no neurological deficit. Examination of his scalp near the area of reported pain revealed a small, circular, metallic object beneath his hair, flush with his scalp and surrounded by traces of dried blood (**Figure 1**).

What Is the Most Appropriate Initial Management?

- A. Clean the wound with chlorhexidine gluconate and remove the foreign body under local anesthetic in the emergency department
- B. Administer hypertonic saline to minimize the possible effects of intracerebral edema
- C. Send serum for coagulation studies and obtain computed tomographic imaging of the brain
- D. Without delaying for computed tomography, move the patient to the operating room for emergent removal of the foreign body

Author Affiliations: US Army Institute of Surgical Research, Fort Sam Houston, Texas (Dr Renz); Departments of Surgery (Drs Renz and Ecklund) and Neurology (Dr Ling), Uniformed Services University of the Health Sciences, Bethesda, Maryland; Altru Health System, Fargo, North Dakota (Dr Mork); and Inova Fairfax Hospital, Falls Church, and Department of Neurosurgery, Virginia Commonwealth University, Richmond (Dr Ecklund).



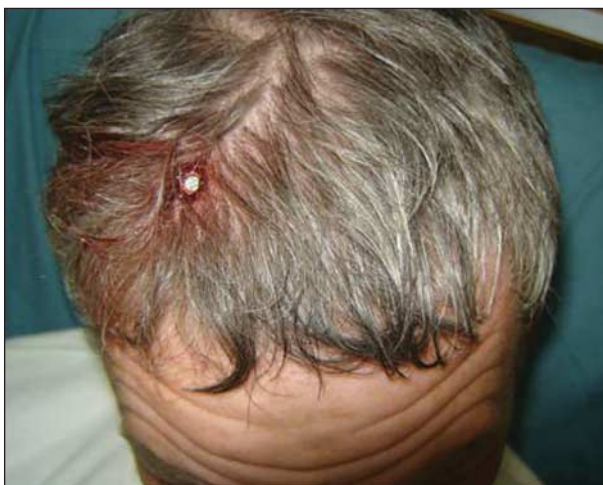

Figure 1. Foreign body imbedded in the scalp.